

AUSCULTATION
OF THE
HEART

AUSCULTATION OF THE HEART

ABE RAVIN, MD

*Associate Clinical Professor of Medicine
University of Colorado School of Medicine*

THE YEAR BOOK PUBLISHERS, INC.
200 EAST ILLINOIS STREET CHICAGO

COPYRIGHT 1958 BY THE YEAR BOOK PUBLISHERS INC

PRINTED IN U S A

To the Reader

You *must* be synesthetic
And really quite poetic
In reading *Auscultation of the Heart*

You must picture every murmur
Very weak or slightly firmer
And listen to the beauties of a chart

You must learn to be symbolic
Positively diabolic,
Hearing murmurs diastolic
Pre and mid and post systolic
Sometimes very melancholic
Sometimes full of fun and frolic

Screeching like a sea gull
Falling soft as snow
Regular arrhythmic
High in pitch or low

You need musical notation
Marking all the syncopation
Each and every palpitation
Listening with concentration
And with ocular observation
In this book called *Auscultation of the Heart*

MARJORIE KIMMERLE

Preface

FEW PHASES OF physical examination as important and as universally used as cardiac auscultation are done with so little confidence. All doctors except for a small number of specialists have occasion to listen to the heart and yet few have learned to perform a skillful auscultation and to interpret properly the results. To be sure some persons cannot adequately hear sounds and distinguish rhythms and consequently cannot listen satisfactorily to a heart. But I believe that with an understanding of the basic principles of auscultation and with moderate experience most doctors can get the information made available by this procedure—and with the simplest of instruments.

Auscultation often yields the first and only evidence of heart disease. It is the most valuable means of recognizing valvular damage and enables the doctor to anticipate future changes in the heart and to treat the patient accordingly. Most of the common arrhythmias can be recognized by auscultation alone although the electrocardiogram often must give the final answer. Congenital heart deformities, a failing myocardium, pericarditis, abnormal vascular pressures, all give important auscultatory signs that supplement data obtained by other methods of examination. Very little happens to a heart that does not give some auscultatory clue to the trained observer.

A more recent upsurge in interest in cardiac auscultation has resulted from phonocardiography and cardiac surgery. Marked improvement in instruments for recording heart sounds and murmurs together with improved methods for correlating these with other cardiac phenomena has advanced our knowledge of auscultation. The advent of surgery of congenital and acquired heart disease has led to

important advances in our knowledge of auscultation. The ability to correlate what is heard with the pathologic findings at an operation instead of at autopsy has been of inestimable value. The knowledge thus obtained has made cardiac auscultation the single most important guide to surgery of acquired valvular disease.

The purpose of this book is to indicate what constitutes skillful auscultation and to describe the normal and abnormal auscultatory findings insofar as the trained ear can recognize them. Fortunately the trained ear is probably still the best instrument for recognition of most murmurs. In the field of the heart sounds extra sounds and gallop rhythms phonocardiography often gives information not available to the ear; however, an attempt will be made to describe only what the ear can recognize. Theory will be given only insofar as it makes more understandable the auscultatory findings. The information contained in this book represents the work of numerous people absorbed and digested by the author over many years, with few exceptions, however, I have made no attempt to give the credit that is due. I fully realize my debt to these individuals and gratefully acknowledge their help.

For help in the preparation of this book I wish to thank the following: Drs. A. A. Luisada, A. Lanari, S. G. Blount, M. Wasserman, C. R. Hawes, and A. J. Stone, for reading the manuscript and offering many valuable suggestions; Marjorie Kimmerle, for checking the grammar; Glenn Mills and William Wheeler, for the photography; Ruth Kantor, for many of the illustrations; Jan Ellzey, for typing the manuscript; and Dr. Rose Ravin, my wife, for every thing.

A. R.

Table of Contents

1	SOUND	11
	Some Properties of Sound	11
	Transmission of Sound	13
2	THE STETHOSCOPE	14
	Description	14
	Use of the Stethoscope	17
3	GRAPHIC RECORDING OF AUSCULTATION	22
4	HEART SOUNDS	28
	Timing of Heart Sounds	28
	First Heart Sound	29
	Second Heart Sound	40
	Third Heart Sound	48
5	ABNORMAL AND EXTRA HEART SOUNDS	49
	Opening Snap of the Mitral Valve	49
	Systolic Clicks	53
	Auscultatory Evidences of Auricular Contraction	55
	Triple Rhythms (Gallop Rhythms)	57
6	MURMURS GENERAL CONSIDERATIONS	61
	Production	61
	Insufficiency and Stenosis	63
	Description of Murmurs	63
	Transmission of Murmurs	65
	Relation of Murmurs and Thrills	67
7	SYSTOLIC MURMURS	68
	The Systolic Murmur of Mitral Insufficiency	68
	The Systolic Murmur of Tricuspid Insufficiency	74
	The Systolic Murmur of Aortic Stenosis and Aortic Valvular Deformity	75

10	AUSCULTATION OF THE HEART	
	The Basal Systolic Murmur Associated with Arterio sclerosis and/or Hypertension	80
	Innocent Systolic Murmurs	82
	Cardiopulmonary Murmur	86
8	DIASTOLIC MURMURS	87
	The Diastolic Murmur of Mitral Stenosis	87
	The Diastolic Murmur of Tricuspid Stenosis	92
	The Diastolic Murmur of Aortic Insufficiency	93
	Apical Diastolic Murmurs Not Associated with Organic Mitral Stenosis	97
	The Diastolic Murmur of Pulmonary Insufficiency	102
9	PERICARDIAL FRICTION RUB VENOUS HUM EXTRACARDIAC AUSCULTATION	104
	Pericardial Friction Rub	104
	Venous Hum	105
	Extracardiac Auscultation	106
10	ARRHYTHMIAS	108
11	CONGENITAL HEART DISEASE	109
	Patent Ductus Arteriosus	109
	Ventricular Septal Defects	116
	Atrial Septal Defect	118
	Coarctation of the Aorta	120
	Aortic and Subaortic Stenosis	121
	Pulmonary Stenosis with an Intact Ventricular Septum	121
	Tetralogy of Fallot	123
	Other Congenital Heart Lesions	125
12	AUSCULTATORY PHENOMENA IN RHEUMATIC HEART DISEASE	126
	Acute Rheumatic Carditis	126
	Mitral Valve Involvement	127
	Aortic Valve Involvement	142
	Selection of Patients with Valvular Involvement for Cardiac Surgery	145
13	AUSCULTATORY PHENOMENA IN ARTERIOSCLEROSIS HYPERTENSION AND SYPHILIS	148
	Arteriosclerosis and Coronary Heart Disease	148
	Acute Myocardial Infarction	149
	Cardiac Decompensation	150
	Hypertension and Hypertensive Heart Disease	150
	Cardiovascular Syphilis	150
	INDEX	159

CHAPTER 1

Sound

SOME PROPERTIES OF SOUND

SOME CONCEPTION OF the production characteristics and transmission of sound is essential for the intelligent discussion of heart sounds and murmurs. Only features pertinent to the present discussion will be covered.

Vibrations of a certain frequency range and intensity when they reach the ear give the impression of sound. Sounds differ from one another in three respects: *pitch, quality, and loudness*.

PITCH—The frequency of the vibration determines the pitch of the sound, and the lower the frequency the lower the pitch. If the vibrations are less frequent than 20 per second or more than 20,000 per second, they cannot be heard by the human ear. The pitch of many of the sounds emitted by the heart is in the lower range of human audibility; thus, 80% of the energy of the first and second heart sounds is in frequencies below 70 vibrations per second, and most sounds and murmurs are composed of frequencies below 500 per second. Frequency components over 650 are of little importance in auscultation. People differ in their capacity to hear sounds at the upper and lower limits of audibility, and the ability to hear low frequency vibrations is a great advantage. This may possibly be improved by training.

QUALITY—In addition to a fundamental vibration which determines the pitch, most sounds have higher frequency vibrations called overtones, which determine the quality of the sound. Thus the same note has different overtones when produced by a piano, violin, or trumpet; the resulting difference in quality permits one

to recognize the note as coming from the respective instrument

LOUDNESS AND INTENSITY—Intensity in a strict sense refers to the physical aspect of the sound whereas loudness refers to the subjective aspect. The intensity of a sound is proportional to the amplitude of the vibration and is independent of the ear. Loudness corresponds to the degree of sensation produced and is dependent both on the intensity of the sound and on the sensitiveness of the ear to that particular sound. The ear is most sensitive to sounds in the frequency range between 500 and 5 000. Below a frequency of 500 the sensitivity of the ear decreases rapidly. A sound with a frequency of 500 vibrations per second will be louder to the ear than a sound of 100 vibrations per second even if the two sounds have the same intensity. Since many of the sounds encountered in auscultation have frequencies below 100 vibrations per second and most sounds are below 500 the ear is unfortunately at its poorest in the range where the main portion of the heart sounds and murmurs occur.

Although loudness and intensity are thus in a strict sense not the same in general and throughout this book the term intensity is used in the same sense as loudness.

Associated with intensity is the phenomenon of masking—a reduction in the ability of the ear to hear certain sounds in the presence of other sounds. The ear adjusts itself to the intensity of the sound that it is receiving. A loud sound causes the ear to protect itself by cutting down on its ability to receive sound. If a faint sound follows immediately on a loud sound the ear is not adjusted to hear it. Because of this phenomenon faint murmurs that follow loud sounds are heard with difficulty or not at all. The same is true of faint sounds that follow loud murmurs.

Masking of a different type occurs when a complex sound—one consisting of several tones of different frequencies—undergoes an increase or decrease of intensity. At any given level of intensity masking of some of the tones by others is likely to occur. The masking effects will however vary with intensity. With changes in intensity some tones may become masked or unmasked and thus change the quality of the sound. When a murmur is transmitted to a different area of the chest and the intensity diminishes the quality of the sound may change sufficiently to raise some doubt as to whether the murmur is actually a transmitted murmur.

In addition to pitch, quality and loudness sounds have *duration* in that they may be short or long. The spacing of sounds in relation to other sounds gives rise to *timing*.

TRANSMISSION OF SOUND

Sounds produced in and about the heart are heard only after transmission to the chest wall and then to the ear. Some of the factors involved in the transmission of sound are as follows:

1. As sound leaves the source, the intensity diminishes with the square of the distance from the source. Sounds are loudest usually in the part of the chest that is closest to the point at which the sound is produced.

2. As sound is transmitted to the chest wall, it is influenced by reflections that take place at changes in media, i.e., from heart to surrounding muscles, to chest wall or lung, etc. When sound passes from one medium to another, part of the sound is reflected and part passes through. Various factors influence the amount of reflection, but difference in density of the tissues at the interphase is most important. If the media are of approximately the same density, most of the sound passes on and only a small part is reflected; if the media are markedly different in density, a large portion of the sound is reflected. Tissues such as blood and muscle are of about the same density and the sound passes through without much reflection. On the other hand, the lungs, with their air spaces, have a lower density and sound in going from muscle to lung and from lung to the chest wall suffers a good deal of reflection and is not well transmitted. Because there is such a difference in the density of the chest wall and of air, only the very loudest of sounds can be heard unaided outside the chest.

3. When sound passes through a medium, there is a loss of intensity due to friction within the medium. This may not affect all frequencies equally; therefore, the sound, in addition to losing intensity, may undergo a change in quality, since quality depends on the relative frequency make-up of that sound. Thus, as one follows the same murmur over the chest, the quality may change. This change and the change in quality due to masking must be remembered in deciding whether there are one or two murmurs on the basis of the quality of the murmur heard in different areas.

CHAPTER 2

The Stethoscope

DESCRIPTION

FOR TRANSMISSION OF the sounds from the chest wall to the ear the binaural stethoscope is the most commonly used and the observations described in this book have been made with this stethoscope. Various types of stethoscopes are used and a basic knowledge of the properties of each is essential. Since stethoscopes have a certain individuality it is wise to become familiar with one type and use it most of the time.

EAR PIECES —For the transmission of sound through a stethoscope the system should be airtight; any leak markedly attenuates the sounds. It is therefore important that the ear pieces be of the right size and shape and that they fit the ear well; the axis of the ear piece should be parallel to the long axis of the external auditory canal. Enough tension must be present in the spring to hold the ear pieces tightly in place.

RUBBER TUBING —The shorter the rubber tubing the more efficient the stethoscope. Increasing the length of the tubing decreases the efficiency of the stethoscope in transmitting higher frequencies (over 100 cycles per second). The tube length should therefore be a compromise between efficiency and convenience in use. A tube length of 10 to 12 inches is usually a good compromise. A fairly thick walled rubber tubing is more efficient than a thinner, more flexible tubing. An internal diameter of $\frac{1}{8}$ inch has been shown to be more efficient than the usually used $\frac{1}{16}$ inch tubing.

CHEST PIECES —There are two basic types of chest pieces: the bell type and the diaphragm type. Bell chest pieces (Fig. 1 A) are

of different sizes and shapes. The larger the diameter of the bell the more efficiently it transmits low pitched sounds. However there is difficulty in placing the larger bells on the chests of thin patients and children. The 1 inch diameter has been most commonly accepted.

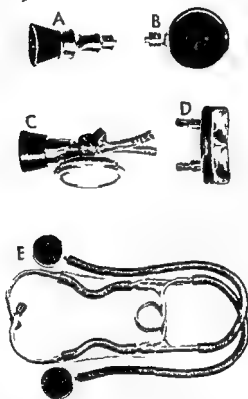

FIG. 1—Stethoscope chest pieces (See text) A bell chest piece B diaphragm chest piece (Bowles type) C Sprague Bowles chest piece D Hartert stereostethophone E sphygmograph (Kerr)

as of sufficient size and still small enough for good placement. The internal configuration of the bell should be one which keeps the volume as low as possible but does not easily fill with skin and thus decrease the effective diameter. The bell chest piece if used correctly (p. 19) is best for low pitched sounds.

The diaphragm chest piece (Bowles type) (Fig. 1 B) has a rigid bakelite diaphragm. The size varies but a diameter of $1\frac{3}{8}$ inches

most commonly used. The diaphragm has a relatively high natural frequency and improves the response to higher frequencies but it does this at an overall loss of sensitivity which is especially noticeable in the lower frequencies. The diaphragm chest piece is valuable for high pitched murmurs and sounds and helps to overcome the masking effect of loud heart sounds on faint high pitched murmurs that follow the sounds. A loss in intensity due to the rigidity of the diaphragm is partially compensated by the increased opening of the diaphragm as compared with the bell. Both types of chest pieces should be used in listening to most hearts: the open bells for general listening and for the lower frequencies; the diaphragm for higher frequencies. Because the diaphragm and the bell are always available in the Sprague Bowles type of chest piece (Fig. 1 C) many have preferred this instrument.

DIFFERENTIAL OR STEREOSTETHOSCOPES—These are of value for localizing and comparing sounds. The symballophone (Kerr) (Fig. 1 E) has two chest pieces each connected to both ears but with a longer tubing to the ear opposite the respective chest piece. This stethoscope is of value in the following circumstances: (1) comparing the intensity of a murmur or sound in different areas. This use is of special value in determining the location of the point of maximum intensity of a murmur. (2) timing of murmurs or sounds. This is done by placing one chest piece in an area where the first or second sound is clearly heard and recognized and the other chest piece in an area where an unusual sound or murmur is heard that cannot be timed. (3) distinguishing small differences in pitch and intensity of heart sounds and murmurs.

The Hartert stereostethophone (Fig. 1 D) has two cups close together with the sounds from one cup going to one ear and the sounds from the other cup going to the other ear. This very simple chest piece is of special value in determining the location of maximum intensity of a murmur.

AMPLIFYING STETHOSCOPES—These are of definite value to some doctors and for some patients. They are of value to persons whose hearing is deficient but they should not be used as a substitute for a quiet room. Most murmurs of significance can be heard without any amplification. Amplifying stethoscopes with filters are of value for training oneself and for teaching. In any system with amplification the sound may be different from that ordinarily heard with the binaural stethoscope. The examiner must understand his

instrument and be able to recognize the artifacts that are inherent in the instrument and those that result from technical and mechanical difficulties

PHONOCARDIOGRAPHS—The production of more adequate instruments for the recording of heart sounds and murmurs and a better understanding of the physical principles involved have opened up a new field of investigative work. With these instruments several advantages are evident: (1) the full spectrum of frequencies can be recorded and a permanent record can be obtained; (2) amplification permits a better study of faint sounds; (3) recording other cardiac events at the same time permits the timing of sounds and murmurs with accuracy; (4) by the use of filters vibrations of selected frequency ranges can be recorded. Such recording permits a study of the frequency make up of murmurs. By the amplifying of selected bands of frequencies (selective phonocardiography) certain murmurs can be made more evident.

Although phonocardiography is an excellent means for increasing one's personal knowledge and for doing investigative work, it is really not part of everyday auscultation. Its greatest clinical value may be in congenital heart disease.

A record of heart sounds is only as good as the person who takes it. To have the technician put a microphone in a stated heart area and take a record is essentially worthless. The recordings vary with: (1) small changes in location; (2) amplification; (3) background noise in the machine room and patient; (4) vagaries of the recording instrument and the skill with which the instrument is used; (5) the type of chest piece; (6) structural factors in the patient.

Spectral phonocardiography, a new technique, differs from conventional phonocardiography principally in that the frequency spectrum of the sounds and murmurs is more evident. This permits a better definition of quality.

USE OF THE STETHOSCOPE

QUIET BACKGROUND—Much of what is wrong with everyday auscultation results from its being hurriedly done in a noisy room. For satisfactory auscultation the room *must* be quiet. One often has the experience of hearing a faint murmur one day and not the next. A common cause is the variation of level of background noise. When one person is listening, other members of a group must be quiet. The patient should be comfortable and warm to avoid muscu-

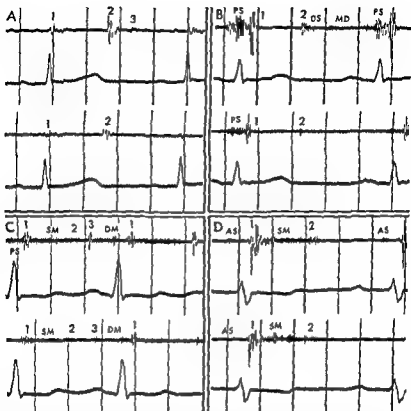

FIG 2—Effect on heart sounds and murmurs of pressure on bell chest piece. In each case the upper tracing was taken with the bell chest piece held lightly and the lower tracing with the bell chest piece applied with pressure.

A normal child. With light pressure all three heart sounds are clearly heard. With pressure the first sound becomes very faint, the second sound is less intense but well heard, and the third sound is not heard.

B patient with mitral stenosis. The upper tracing shows a loud presystolic murmur (PS) and loud first heart sound. The second sound is followed by a faint opening snap (OS) and a middiastolic murmur (MD). The rate is slow and the middiastolic murmur begins to fade before auricular contraction produces a loud presystolic murmur. With pressure on the bell chest piece (lower tracing) the presystolic murmur, which in this case is a rather harsh murmur, continues to be well heard, although it is less intense. The first and second heart sounds are diminished in intensity. No middiastolic murmur is heard. In nearly all patients with mitral stenosis a middiastolic murmur is present but because of its low pitch it may not be heard if the stethoscope is applied with too much pressure. The presystolic murmur, which is more harsh, continues to be heard.

C patient with a marked mitral insufficiency. Upper tracing shows a systolic murmur (SM) persisting throughout systole, a rather faint second sound, and a well-heard third heart sound. Because of the rapid rate the rumbling diastolic murmur (DM) is essentially presystolic. Lower tracing

lar noises Frequently respiration of the patient must be suspended while one is listening

POSITION OF THE PATIENT—For a thorough examination auscultation must be done with the patient in a sitting lying and left lateral recumbent position An adequate examination can possibly be done in the recumbent position alone but listening to the heart with the patient only in a sitting position is absolutely inadequate Typical diastolic murmurs of good intensity when the patient is lying down may not be heard at all when the patient is sitting In the recumbent position the patient's arms must not be held over the head since this will elevate the rib cage and decrease the intensity of the heart sound Positions most commonly of value for different murmurs will be indicated later

APPLICATION OF THE CHEST PIECE TO THE CHEST WALL—Although every doctor uses a stethoscope very few have been taught or have learned by themselves that in use of the bell chest piece there is a marked variation in what is heard depending upon whether the bell is applied very lightly or heavily to the chest wall When the bell is applied very lightly low pitched sounds are well heard Such sounds are the heart sounds especially the first and third many gallop sounds and the middiastolic murmur of mitral stenosis With heavy application of the bell the loudness of these sounds is markedly diminished in most individuals (Fig 2) especially if the amount of subcutaneous tissue is abundant The difference in loudness of middiastolic murmurs and third heart sounds (Fig 2 *A* and *B*) is of a degree that involves the ability to hear or not to hear these sounds Third heart sounds are infrequently heard in part because the pressure of the bell on the skin is too great

This phenomenon has been explained (Rappaport and Sprague*) as follows When the bell is applied to the skin the en

*Rappaport M B and Sprague H B Physiologic and physical laws that govern auscultation and their clinical application *Am Heart J* 21 257 318 1941

The systolic murmur as recorded seems somewhat less intense but this is merely because of a decrease in a few of the lower pitched vibrations and actually the systolic murmur to the ear is very little changed The third heart sound and diastolic murmur are markedly diminished

D patient with an atrial septal defect Upper tracing A clear auricular sound (*AS*) is present The first sound is followed by a holosystolic murmur (*S1/*) and a split second sound Lower tracing With pressure the auricular sound can no longer be heard although the phonocardiogram shows a few small vibrations The systolic murmur is essentially unaffected

closed skin forms a diaphragm. With increased pressure the skin diaphragm is made more taut and its natural period of oscillation increases. This improves the response to higher pitches but at the same time there is a general lowering of the sensitivity of the skin diaphragm. As a result the lower frequency components of the heart sounds are attenuated whereas the higher frequencies are still well heard.

This important maneuver of being able to diminish the intensity of low pitched sounds by pressure on the bell has several implications and applications.

1 To hear faint low pitched sounds the examiner *must* hold the bell lightly on the chest wall.

2 By noting what happens to a sound or murmur when the bell is first held lightly and then with pressure the examiner can judge to a certain degree the pitch of a sound or murmur.

3 The high pitched systolic murmur of mitral insufficiency is less likely to be affected by pressure than medium pitched innocent systolic murmurs.

4 With pressure the faint high pitched systolic murmur of mitral insufficiency is less affected than the first heart sound and the masking effect of the first heart sound is thus diminished. The same is true of the high pitched early diastolic murmur of aortic insufficiency and an accentuated second heart sound.

5 In some very noisy hearts with both systolic and diastolic murmurs it is difficult because of the amount of sound in systole to be sure if there is a low pitched diastolic murmur with pressure the total sound is diminished and the low pitched murmur in diastole may disappear. By holding the bell alternately lightly and heavily and by concentrating on diastole the examiner can detect the diastolic rumble.

LOCATIONS ON THE CHEST WALL — Too often auscultation consists of applying the stethoscope merely to the apex. Most murmurs are called apical because the apex is the only area where the stethoscope was placed. Whereas auscultation at the apex, the fourth left intercostal space and the second right and left intercostal spaces may be sufficient when nothing unusual is heard, tracing the point of maximum intensity and transmission of a murmur may require listening in numerous areas over the chest and into the neck, back, lung bases and even elbows.

The auscultatory areas associated with the different valves (Fig

19) are fortunately more widely separated than the projection of the valve areas on the frontal plane. This circumstance results from factors occurring on transmission of the sound from the valves to the chest wall. Sounds produced at the mitral valve are usually best heard at the apex; those at the tricuspid valve just to the left of the lower end of the sternum; those at the aortic valve in the second intercostal space just to the right of the sternum; and those at the pulmonary valve in the second intercostal space just to the left of the sternum (Fig. 19).

LISTENING TO THE HEART —It is true that the person proficient in auscultation may often quickly recognize a lesion just as one recognizes a dog by its bark. Most doctors are not trained to the point where they can do this and in many hearts because of multiple modifying factors the bark may be well disguised. It may be necessary to listen long and repeatedly to understand completely and analyze what is heard.

The untrained person must learn to analyze separately the various sounds and phases of the heart cycle. Man has the capacity to direct his attention to the sound he wants to hear. He can listen to the person talking in front of him or ignore what is being said and listen to distant sounds. This ability to direct attention is the keynote to successful auscultation. One listens to the first heart sound and then to the second heart sound and then specifically to systole and then to diastole. Sounds other than those being listened to are ignored. This method permits the ear to hear all that should be heard and partially to overcome masking. I have often had the experience after listening intently for a middiastolic murmur for several minutes in various positions of being asked whether there was a systolic murmur and of being unable to answer because I had not been listening to systole. One of the greatest aids in learning to direct attention is the graphic method of recording described below.

A sense of rhythm helps in auscultation and the examiner often subconsciously beats out a rhythm while listening. If a third heart sound is being listened for and the examiner beats out lub dub puh in his mind while listening to the heart he more easily directs his attention to the point of the cycle where the puh should be heard.

CHAPTER 3

Graphic Recording of Auscultation

H N SEGALL* in 1933 described a graphic method for recording auscultatory findings which has many advantages over written descriptions (1) the examiner is forced to listen carefully and separate what is heard into its components—a procedure that as has been previously emphasized is the foundation of good auscultation (2) what is heard can be graphically shown in a fraction of the time taken for writing the same data (3) the graphic description is usually much more complete than a written description because one cannot ignore or forget to describe some of the findings A systolic murmur was heard at the apex may suffice for a written description but graphically the intensity and pitch of the murmur must be shown and its relation to the first and second sound indicated (4) a glance serves to show what has been heard and a comparison with previous auscultations can easily be made This graphic method with minor modifications from Segall's original description has been used throughout this book

The heart sounds are represented by rectangular blocks with the height of the block indicating loudness and the width indicating duration of the sound By diagraming the first and second sound in one cycle and the first sound of the next cycle the length of systole and diastole may be shown Thus the sounds at the apex might be indicated as in Figure 3 A A third heart sound is shown in Figure 3, B The pitch of a sound is not shown but if unusual it may be indicated by a word or phrase A slightly split first heart sound is shown by notching the rectangle (Fig 3 B) A more widely split or redupli-

*Segall H N A simple method for graphic description of cardiac auscultatory signs 1m *Heart J* 8 5333 1933

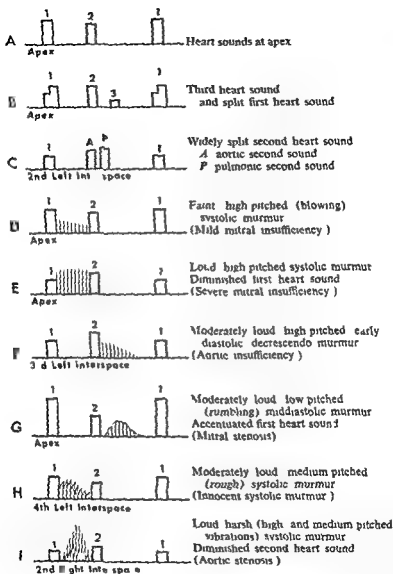

FIG. 3—Symbols used in graphic recording of auscultation

Standard for Sounds at Apex

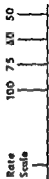

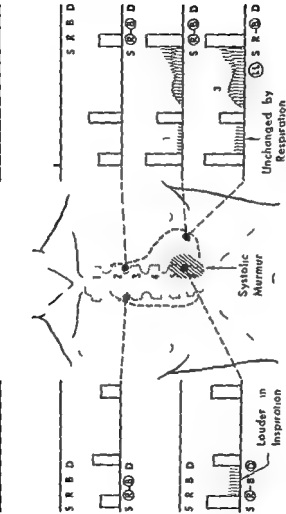

FIG 4.—Graphic representation of auscultatory findings. The symbols used are described in the text and in Figure 3. The dots indicate the location on the chest wall where the stethoscope is placed. The heart rate is approximately 70 per minute; this is shown by the distance between

the first heart sounds as compared with the Rate Scale (upper right corner)

The findings at the apex are illustrated for two positions recumbent (circled *R*) and left lateral (circled *LL*). The bell (circled *B*) was used for listening in both positions. The first sound is accentuated as indicated by the fact that it is taller than the first sound in Standard for Sounds at Apex (upper left). A faint highpitched systolic murmur is present. The number 1 indicates the intensity grade of the murmur (p. 64); the intensity grade is not essential but is occasionally helpful. Since this murmur was not changed by inspiration (in contrast to an other systolic murmur) the phrase unchanged by respiration is added on the chart. A moderately loud low pitched rumbling middiastolic murmur with a presystolic accentuation is present. The number 3 above the murmur is the intensity grade. The presystolic portion of the murmur is of higher pitch than the middiastolic murmur (peaked tops instead of rounded tops). The murmur is louder in the left lateral position than in the recumbent position. The illustrated auscultatory findings are those of a tight mitral stenosis with a slight mitral insufficiency.

Also shown in the diagram is the presence of a faint high pitched systolic murmur localized to a small area at the lower end of the sternum (shaded area) and showing an increased loudness on inspiration. This is the murmur of tricuspid insufficiency.

The heart sounds in the second right and second left intercostal spaces are shown

cated second heart sound is shown by making two blocks next to each other (Fig 3 C)

A high pitched murmur is represented by closely placed vertical lines. Timing and duration are shown in relation to the heart sounds. The height of the lines indicates the loudness. A faint high pitched systolic murmur and a loud high pitched systolic murmur are indicated in Figure 3 D and E respectively. A high pitched early diastolic murmur is shown in Figure 3 F. A low pitched murmur is indicated by vertical lines with their tops connected by curved lines. A low pitched middiastolic murmur is shown in Figure 3 G. Medium pitched murmurs are indicated by connecting the tops of the vertical lines with peaks; thus a moderately loud medium pitched systolic murmur is indicated as in Figure 3 H. Harsh murmurs are usually loud and contain medium and high pitched vibrations (Fig 3 I).

The location on the chest at which the observations are made is recorded on a diagram of the chest with the heart outline and the thoracic cage shown (Fig 4). The horizontal lines on the right and left are connected by lines to the area on the chest where the stethoscope is placed. For a guide in determining the size of the blocks used to indicate sounds, a standard for sounds at the apex is shown on the diagram (upper left). To facilitate determination of the length of the cardiac cycle, a rate scale is shown (upper right). The first sound of the cycle to be described is placed at the marker on the line that corresponds to the beginning of the rate scale, and the first sound of the next cycle is placed under the number corresponding to the heart rate. Careful attention to this phase of the description is not usually necessary but is helpful when one is first learning to use this method. The chest piece used in auscultation is indicated by circling the *B* (bell) or *D* (diaphragm) and the position of the patient by circling the *S* (sitting), *R* (recumbent) or *LL* (left lateral recumbent).

To make comparisons more exact, one may at times place along with the murmurs the loudness number (p 64). Thus in Figure 4 are represented at the apex an accentuated first sound, a very faint (grade 1) high pitched systolic murmur, and a moderately loud (grade 3) low pitched diastolic murmur (middiastolic and presystolic). The bell chest piece was used and the findings are shown with the patient in both the recumbent and left lateral positions.

The point of maximum intensity of a murmur may be indicated by

an X on the diagram and the area in which a murmur is heard may be shaded

If the examiner knows for example that the first sound must be shown he listens to see if it is normal accentuated or diminished or split. The same is true for other sounds. If a murmur is present and shown in correct relation to the sounds there can be no question as to whether it is systolic or diastolic. Time and again a student will listen to a systolic murmur and say it is diastolic or vice versa. If he is asked to listen to the first sound and represent it and then to the second sound and represent it the murmur is almost always correctly placed.

The tendency to careless listening and even more careless recording is avoided by this method. The method need not be used by all doctors on all patients but it would be well for cardiologists to use it most of the time and most doctors to use it some of the time.

CHAPTER 4

Heart Sounds

TIMING OF HEART SOUNDS

1 If the time relationship pitch and intensity are characteristic the first and second heart sounds are usually recognized with no difficulty however at rapid rates systole and diastole become almost equal in length (systole equals diastole at a rate of about 120), and the pitch and intensity of heart sounds may be widely altered. Some times when a tachycardia is the cause of the confusion the heart may be temporarily slowed by having the patient hold a deep breath or by pressure on the carotid sinus.

2 The first sound occurs at the onset of the apical impulse and the carotid pulsation. The sounds should *not* be timed by the radial pulse which is just late enough to be confusing. The apical impulse is probably better than the carotid pulsation in most people. If the stethoscope or hand is put at the apex the first heart sound will be synchronous with the outward thrust.

3 Gradually moving the stethoscope from an area where the sounds are clear and timing definite to areas where timing is not clear will sometimes be of value.

4 The use of the symbolophone is often helpful if one chest piece is kept on the area where the sounds are clearly recognized and the other chest piece on the area where they cannot be recognized.

5 The graphic recording of the heart sounds along with an electrocardiogram or jugular pulse tracings is sometimes necessary for timing.

FIRST HEART SOUND

DESCRIPTION

Although several cardiac events play a part in the production of the first heart sound the closure of the atrioventricular valves is the most important and accounts for most of the sound that is heard. Phonocardiographic analysis (Fig. 5) shows four components in the first sound which have been related to the various events occurring at the onset of systole: (1) development of tension in the ventricular musculature; (2) closure of the atrioventricular valves; (3) opening of the semilunar valves and the onset of ventricular ejection; and (4) acceleration of the blood in the arteries during maximum ejection. Often some residual vibrations of auricular origin occur at the very beginning of the first sound. Normally only the components due to the closure of the AV valves and the opening of the semilunar valves are heard, but the other components may be heard under abnormal circumstances.

Since the different components of the first sound have varied frequencies the first sound cannot be accurately classified as having a definite fundamental vibration; there is rather a group of vibrations most of which belong in the 40 to 60 per second range. As a group these vibrations are only slightly lower in pitch than those of the second sound, but the second sound has more high pitched overtones. If therefore the bell chest piece is pressed firmly to cut down on low pitched vibrations the intensity of the first sound is decreased more than that of the second sound.

The first heart sound is normally loudest at the apex. In this region it is usually louder than the second heart sound, but the two sounds may be of about equal loudness, and the second sound may at times be louder than the first—especially if the bell chest piece is applied too firmly. At the base of the heart the first heart sound is usually louder in the second left interspace than in the second right interspace, and in both areas the second heart sound is louder than the first.

Changes in loudness of the first sound and the presence and degree of splitting are noted on auscultation. Variations in pitch are often associated with changes in loudness. When the pitch is higher than usual the sound is usually loud and sharp; low pitched sounds are dull or muffled. When the sounds are short, sharp and rapid they leave an impression that has been described as "tick."

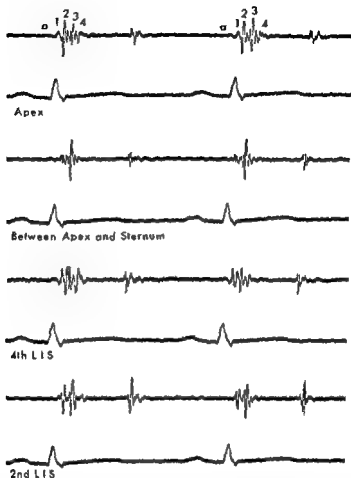

FIG. 5.—Variation in first heart sound in different locations. In the tracing at the apex the four components of a first heart sound that can be recognized on a phonocardiogram are indicated. The first and fourth components are not usually heard. An auricular sound (α) is often evident on the phonocardiogram but not usually heard in normal persons. The variation in the components in different beats is produced by respiration.

The second and third components can often be distinguished on auscultation especially when as clearly separated as in this patient. The first sound then consists of two components usually the first component (actually the second component as noted above) is loudest at the apex and the second component is loudest along the left border of the sternum (see text). Even when the two components are as clearly separated in most areas as they are in this patient a blending occurs in some areas (4th L I S) that suggests that the first heart sound consists of more than a combination of two clear cut components such as is seen in the case of the second heart sound.

tock The quality of the first sound is less significant than the loudness or pitch although occasionally the sound may have an unusual quality—for example the resonating and tonelike first sound sometimes heard in mitral stenosis

CHANGES IN LOUDNESS

The factors that influence the loudness of the first sound may be *extracardiac* or *cardiac*. The extracardiac factors usually affect both the first and the second heart sounds. Cardiac factors involve primarily the first sound

Extracardiac Factors Influencing the Intensity of the First Heart Sound

1 **THICKNESS OF THE CHEST WALL**—The farther the sound has to travel through the chest wall the fainter the sound will be because of distance dampening and reflection. In a heavy chested person the sounds will be less intense than in a thin-chested person or in children. Fatty tissue is inelastic and a poor transmitter of sound and therefore the sound will be faint in obese persons and women with large breasts. Sounds will be less evident in a patient with a deep chest that is a person with a large anterior-posterior chest diameter. In these patients the sounds are better heard in the sitting than in the recumbent position.

2 **EMPHYSEMA**—Emphysematous lungs can effectively insulate the heart so that the heart sounds will be faint or inaudible.

3 **PERICARDIAL FLUID**—This may diminish heart sounds both by increasing the distance from the heart to the chest wall and by introducing new reflections. Many patients with myxedema have pericardial fluid that may account in part for a decreased intensity of the heart sounds.

Cardiac Factors Influencing the Intensity of the First Heart Sound

The cardiac factors consist of (1) position of the atrioventricular valves at the time of ventricular contraction (2) valve structure (3) force and abruptness of ventricular contraction (4) masking.

1 **POSITION OF THE ATRIOVENTRICULAR VALVES AT THE TIME OF VENTRICULAR CONTRACTION**—Variations in intensity of the first sound have been closely correlated with the position of the atrio

VALVES WIDE OPEN

During rapid ventricular filling

During atrial contraction

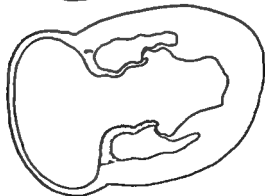

LOUD FIRST HEART SOUND

VALVES ALMOST CLOSED

Immediately at end of rapid ventricular filling

At end of atrial contraction

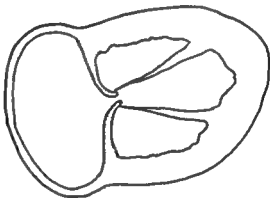

FAINT FIRST HEART SOUND

VALVES IN INTERMEDIATE POSITION

From end of rapid ventricular filling to onset of auricular contraction

After atrial contraction



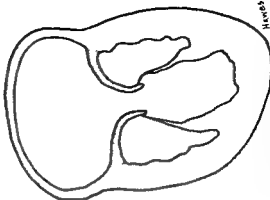

FAINT OR MODERATELY LOUD FIRST HEART SOUND

FIG 6—Relation of position of atrioventricular valves at time of ventricular contraction to intensity of first heart sound

ventricular valves at the moment of ventricular contraction. If the valves are widely open when the tension in the ventricle is increased they snap shut with production of a loud sound. If valves have fallen back to the position of closure and are thus partially taut the amount of sound produced at the time of ventricular contraction is greatly diminished. The amount of sound produced by closure of the valves from intermediate positions will vary accordingly (Fig 6).

The position of the valves during diastole is influenced by the flow of the blood from the auricles to the ventricles and by auricular contraction. Immediately after the opening of the valves there is a period of rapid blood flow during which the valves are wide open. As the flow slows after this sudden filling the valves are partially taut. The valves then open again but not as widely since the flow is slower. With auricular contraction the valves are again wide open after which they fall toward each other again. Since the intensity of the first heart sound varies with the position of the atrioventricular valves at the time of ventricular contraction the intensity depends on the time in diastole at which ventricular contraction occurs (Fig 6).

Variations in loudness of the first sound in a number of clinical conditions have been closely correlated with the expected position of the atrioventricular valves at the time of ventricular contraction.

a) Complete heart block—The pathognomonic variation in the intensity of the first heart sound in complete heart block has been shown to depend upon the varying relationship of auricular systole to ventricular systole (Fig 7). In patients with this condition the first heart sound is most accentuated when the P wave precedes the QRS wave by 0.08 second to 0.12 second and the valves are wide open. The loudness of the first sound decreases as the P-R interval lengthens and with P-R intervals of over 0.20 second the sound may be markedly diminished. By this time the valves are partially closed. In some patients there may be a secondary zone of accentuation of the first sound when the P-R interval increases over 0.25 second. Since a bradycardia with a constant P-R interval (sinus bradycardia or 2 to 1 block) will not show this variation in the first sound this sign is a valuable diagnostic aid.

b) Acute rheumatic fever—In acute rheumatic fever there is often a prolongation of atrioventricular conduction. Accompanying this change in the P-R interval is a change in the loudness of the

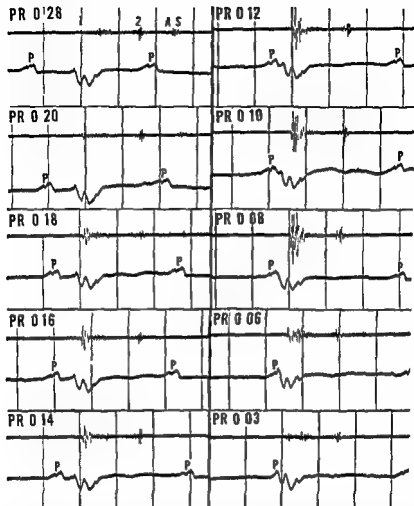

FIG. 7—Variation in intensity of first heart sound in complete heart block. When the P wave precedes the QRS complex (W shaped in this patient) by 0.20 second or over (upper left) the first sound is very faint. The first sound is somewhat louder when the P-R interval is 0.18 second. When the P-R interval is 0.16 and 0.14 second the first sound is moderately loud. At 0.12 second and 0.10 second the first heart sound is loud and at 0.08 second it is very loud. It drops off sharply at 0.06 second and becomes very faint at 0.03 second.

In the upper left strip (PR 0.28) note that the auricular contraction (AS) produces a very audible sound when it occurs in early diastole and is superimposed upon the phase of rapid ventricular filling. At other times the auricular sound was sometimes evident but faint.

The time interval between the vertical lines in all the phonocardiograms shown in the text is 0.2 second.

first heart sound When the P R interval is 0.12 second the first sound is sharp and louder than the second sound At 0.14 second the first sound is moderately sharp and louder than the second sound at 0.16 second the first and second sounds are of about equal intensity at 0.18 second the second sound is louder than the first sound and the first sound is definitely diminished in intensity at 0.20 second the first sound is faint Since this correlation between P R interval and intensity of the first sound is good one has a simple clue to the presence of prolongation of atrioventricular conduction in rheumatic myocarditis It is to be noted that the decreased loudness of the first heart sound is a function of the P R interval and is not produced, as has often been considered in the past, by myocardial weakness Even in the absence of rheumatic fever a definitely diminished first heart sound as compared with the second heart sound at the apex should make one suspect the presence of a P R interval at the upper limit of normal or prolonged

c) *Ventricular tachycardia*—In some instances of ventricular tachycardia in which the auricles are beating at an independent and slower rate than the ventricles the ventricular beats that follow very shortly after auricular beats have an accentuated first sound An accentuated first sound thus occurs at fairly regular intervals The explanation is similar to what has been previously noted The variation in first sound does not occur in the presence of auricular fibrillation or if there is retrograde conduction to the auricles This sign may be of value in distinguishing ventricular tachycardia from other types of tachycardia

d) *Auricular fibrillation*—In auricular fibrillation the first sound varies in loudness with the length of the preceding diastole in a manner that would be expected from the description given Phonocardiographic studies show that the first sound is loudest when it occurs up to about 0.21 second after the preceding second sound when the valves are wide open during rapid ventricular filling The sound is markedly diminished during the next tenth of a second as the valves fall toward each other at the end of the rapid filling A secondary zone of moderate accentuation usually follows The variation in loudness may be evident to the listener and is of some diagnostic value

e) *Mitral stenosis and auricular fibrillation*—An interesting relationship between intensity of the first heart sound and the length of the preceding diastole is found in some patients with mitral steno-

sis and auricular fibrillation. The first heart sound is loudest when it occurs shortly after the second sound and then gradually diminishes in intensity as the interval after the second sound increases. This has been explained as follows. Because of the stenosis the ventricle fills slowly. Early in diastole therefore the ventricles do not have much blood and since the pressure in the auricles is high the valve is pushed toward the ventricle. As the ventricles gradually fill the pressure on the two sides equalizes and the valve gradually rises toward the auricle. This would account for a loud sound early in diastole that gradually decreases as diastole lengthens. Patients who show this variation in the first sound usually have moderately tight rather than very tight mitral stenosis often with some insufficiency.

2 PATHOLOGIC CHANGES IN THE VALVES AS A CAUSE OF CHANGES IN LOUDNESS OF THE FIRST SOUND—When as a result of rheumatic fever the mitral valve is markedly fibrosed, calcified and bound down so that there can be little motion the intensity of the first sound is usually diminished.

In the presence of mitral stenosis the first sound is loud and high pitched if the valve cusps retain their mobility. Several factors may play a part in producing this accentuated sound: (1) because of the stenosis pressure in the left auricle is increased, filling of the ventricle is slow and the valve remains deep in the ventricle until ventricular systole occurs; (2) the anterior cusp of the valve may be thickened and shortened and this tends to produce a higher pitched sound; (3) the valve ring may be thickened and thus give more support to the valves and the thickened chordae tendineae may stop the motion of the valve more abruptly than the normal chordae tendineae; (4) since the pressure in the left auricle is elevated ventricular pressure must rise to a higher level before the valves close. The closing pressure is increased and the valve is closed more abruptly.

3 EFFECT OF ABRUPTNESS OF VENTRICULAR CONTRACTIONS ON THE LOUDNESS OF THE FIRST SOUND—The abruptness with which ventricular systole occurs—that is the speed with which the ventricles contract—would seem to be a factor which might affect the first sound since a more abrupt closure of the valves causes the production of higher pitched frequencies that would make the sound seem louder to the human ear. An abrupt ventricular systole would not necessarily be related to the height of the systolic pressure attained or to the amount of blood ejected. A more abrupt

closure of the valves might be a factor in the increase of the first sound heard in exercise thyrotoxicosis fever and mitral stenosis and after certain drugs such as epinephrine. A slower and less abrupt closure of the AV valves may be a factor in the diminished first heart sounds heard in terminal states myocardial infarction myxedema and some cases of shock. In all of these instances other factors may play a part.

4 MASKING OF THE FIRST HEART SOUND—Loud systolic murmurs may mask a first heart sound. With training one may learn to separate the sound from the murmur even though the first impression is that the murmur has replaced the sound. Often a phonocardiogram will show a first sound when none can be definitely heard with the stethoscope.

SPLITTING OF THE FIRST HEART SOUND

Heart sounds are produced by similar events occurring synchronously or almost synchronously in both sides of the heart e.g. closure of the atrioventricular valves closure of the semilunar valves distention of the aorta and pulmonary artery. Splitting of a sound usually carries with it the implication of asynchronism of an event in the two sides of the heart. This is essentially true in the case of the second heart sound in which all the sound heard is produced by the closing of the semilunar valves. The first heart sound however is a more prolonged sound and the audible portion consists of two components (components 2 and 3 p. 29) which can usually be differentiated in the phonocardiogram (Fig. 5). As already noted the first component is usually considered as produced by the closing of the atrioventricular valves and the second component by the opening of the semilunar valves and the onset of ventricular ejection. These two components commonly blend into a single sound often however the two components can be recognized. Since such recognition may be a normal finding and occurs with no prolongation of the first sound the term splitting does not seem especially appropriate but can be accepted on the basis of common usage.

Splitting when present often shows a characteristic pattern which can be recognized by listening first at the apex and gradually moving toward the sternum (Fig. 5). At the apex or somewhat lateral to the apex the sound is usually single. Somewhere between the apex and the sternum two components of about equal inten-

sity may be recognized. Near the sternum the split consists of a less intense first component followed by a louder somewhat sharper second component. Near the sternum the first component often has a crescendo character and occasionally the impression of a presystolic murmur is erroneously obtained especially if there is some tachycardia. Splitting is more evident in expiration. Although this splitting of the first heart sound is often seen in normal persons I believe it is more evident and more common in older persons in patients with hypertension and in patients with cardiac pathology even in the absence of conduction defects.

Because of splitting the first sound in the sternal region may have a scraping quality which is much more evident in the sitting position and on expiration. A sound called the xiphosternal crunch has been described and although this term seems to have been used for almost any sound occurring in the region of the xiphoid it is true that when the patient is in the sitting position the quality of a split first heart sound in the xiphoid region may be described as crunching.

Since the first component is loudest over the apex and the second component along the left border of the sternum it has been suggested that both components are produced by the atrioventricular valves the first component by the mitral valve and the second component by the tricuspid valve. This suggestion implies a commonly occurring asynchronism in the closing of the atrioventricular valves in persons with normal ventricular excitation. If both components were produced by the atrioventricular valves *bundle branch block* especially right bundle branch block would be expected to increase the asynchronism in the contraction of the ventricles and produce a widely split first sound. From an auscultatory standpoint however the changes in the *first sound* in bundle branch block are disappointing only an occasional patient with bundle branch block shows an unusual degree of splitting. The usual absence of clear splitting is also noted on phonocardiograms and favors the concept that the two audible components of the first sound are produced by different types of events.

If a semilunar and vascular component forms a normal part of the audible portion of the first heart sound then accentuation of the vascular component in certain pathologic conditions seems likely and some of the so-called *systolic ejection sounds* occasionally heard are the result of an abnormally loud vascular component. Delay of

HEART SOUNDS

this vascular component would occur when the isometric contraction period was prolonged as in pulmonary or systemic hypertension and might result in a clear separation of this component from the valvular component. *Pulmonary early systolic sounds* (Fig 8) are occasionally heard in patients with dilated pulmonary arteries

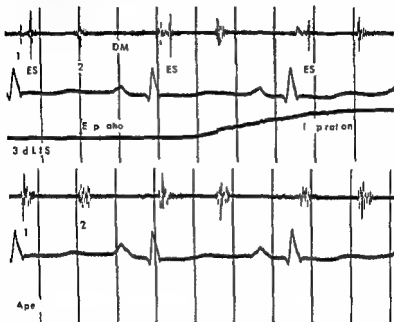

FIG. 8—Pulmonary early systolic sound in pulmonary hypertension with dilation of pulmonary artery. This sound (ES) is best heard in the second and third left intercostal spaces and is loudest in expiration. It has a clicking quality. The auscultatory impression is very similar to that of a split first sound with a loud second component. The sound is not heard at the apex (lower tracing). A high pitched diastolic murmur (DM) is present (upper tracing) and is produced by a pulmonary insufficiency. As is generally true, a high pitched murmur is much more evident to the ear than on a tracing.

with or without pulmonary hypertension and in pure pulmonary stenosis when mild. The impression given may be that of an accentuated first heart sound in the second and third left intercostal spaces or of an early systolic clicking sound. This sound is loudest in expiration and is poorly heard at the apex. Occasionally a similar sound may be heard in the aortic region in systemic hypertension, mild aortic insufficiency or mild aortic stenosis with a poststenotic

dilation This aortic systolic sound is usually well heard at the apex

Auricular contraction may at times produce sufficient sound to give the impression of a split first sound with separation of the components The conditions favoring this increased sound production by the auricle are described on page 55 Abnormal sounds of undetermined origin may occur in close proximity to the first sound and give the impression of a split first sound

SECOND HEART SOUND

DESCRIPTION

The second heart sound is produced by vibrations initiated by the closure of the aortic and pulmonary semilunar valves These vibrations occur in the semilunar valves and in the adjacent portions of the aorta and pulmonary artery The sound produced by the aortic semilunar valve is usually heard over the entire precordium that produced by the pulmonary valve is normally heard in a much smaller area centering around the second left interspace (Fig 9) In expiration the aortic and pulmonary semilunar valves close almost synchronously and produce a single sound With inspiration systole of the right ventricle is slightly prolonged probably because of increased filling of the right ventricle and the pulmonary valves close later than the aortic valves This results in an inspiratory splitting of the second sound which varies in degree and is commonly most marked in the heart beat at the peak or immediately after the peak of inspiration Splitting will be evident only in the area where the pulmonic as well as the aortic second sound can be heard

The degree of splitting varies in different individuals In children some degree of splitting can almost always be recognized In many adults especially if the second sound is not too well heard because of a heavy chest wall or emphysema no splitting can be recognized Often even when a clear splitting may not be evident a definite change in the quality of the sound occurs with respiration A slight degree of splitting may normally be present in expiration The splitting is best determined during ordinary respiration although occasionally if respiration is shallow the patient may be asked to breathe somewhat deeper Abnormally deep respiration and held respiration may be confusing In held expiration the second sound which is at first single often becomes split although not usually to the degree noted on inspiration With held inspiration the second sound first split becomes single Recognition of splitting is like

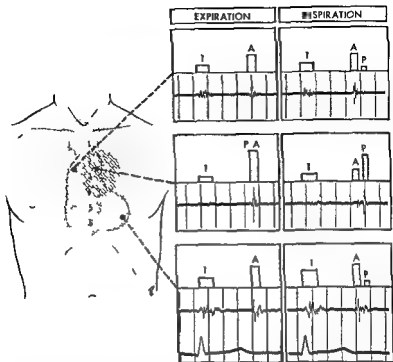

FIG 9—Second heart sound composition in different areas of precordium and effect of respiration. The stippling indicates the area where the aortic second sound is heard the shaded portion the area in which the pulmonic second sound is normally heard. As is noted the second sound in the second right intercostal space and at the apex is essentially of aortic origin. In the second left intercostal space the second heart sound is composed of both aortic and pulmonic second sounds. In different persons the relative intensities of the two components in this area will vary and often the aortic component is louder than the pulmonic component even in this area. In expiration the aortic and pulmonic components are superimposed and produce a single sound. In inspiration right ventricular systole is prolonged and the pulmonic second sound is delayed. In the area therefore in which the pulmonic second sound is evident a splitting of the second sound will occur. In the case illustrated the pulmonic component of the second sound can be seen on the phonocardiogram during expiration in both aortic and apical regions. It was not evident however to the ear.

everything else a matter of training and direction of attention once the examiner becomes conscious of the occurrence of splitting it opens a new field of auscultatory enjoyment

Phonocardiograms indicate that the pulmonic component of the second sound may be present in the aortic area (Fig 9) however here it is faint masked by a preceding louder aortic component and not normally heard The aortic second sound is often louder than the pulmonic second sound in the pulmonic area Both the aortic and the pulmonic second sound may occasionally be louder in the third left intercostal space than in any other area Although the phonocardiogram may show a faint pulmonic sound at the apex the second sound at the apex is almost entirely aortic in origin

Since the second heart sound is usually split in inspiration the expression normally split is used to indicate this finding Splitting of clear degree in expiration is usually abnormal

The wider distribution of the sound produced by closure of the aortic semilunar valves probably results from the much higher closing pressure in the aorta and the deeper location of the aorta The sound produced by the closure of the pulmonary valves is less intense because of the lower closing pressure But since the pulmonary artery is close to the chest wall the sound is well heard though in a small area During the first three to four decades of life the loudness of the second sound in the second left intercostal space is usually louder than that of the sound in the second right intercostal space In older people the situation is reversed This change in relative intensities may result from the increase in the systemic pressure the change in the relative position of the aorta and pulmonary artery and the changes in the structure of the aorta and aortic valves that occur with age

The second sound is normally louder at the base than at the apex At the base the second heart sound is louder than the first heart sound At the apex the second heart sound is not usually as loud as the first heart sound but may be of equal intensity and not infrequently is louder than the first sound

Variations to be noted in the second sound are *changes in loudness* and *changes in degree of splitting* Changes in quality of the second sound occur and sometimes are significant but generally are less important than changes in loudness

CHANGES IN LOUDNESS OF THE SECOND HEART SOUND

An increased or decreased intensity of the aortic second sound results in a change of intensity of the second sound in the second right intercostal space and apex. In persons in whom the heart sounds are faint at the base because of emphysema or a heavy chest wall the character of the second heart sound at the apex gives a clue to changes in the aortic second sound for example the second sound at the apex may be increased in hypertension. An increase in the pulmonic second sound results in a loud pulmonic second sound in the second left intercostal space. Since the sound is also more widely heard splitting of the second sound may be evident in a wide area including the second right intercostal space down the left border of the sternum and often at the apex.

The factors that produce changes in loudness of the second sound may be divided into *extracardiac* and *cardiac*. The *extracardiac factors* are similar to those that influence the first heart sound (p 31) and the two heart sounds are usually affected at the same time. Fibrosis of one or the other of the upper lobes of the lungs may increase the second heart sound in the area without especially affecting the first heart sound.

The *cardiac factors* affecting the loudness of the second sound are (1) the pressure in the aorta or pulmonary artery (2) pathologic changes in the valves (3) changes in the structure of the valve ring and great vessels (4) masking.

1 ARTERIAL PRESSURE—The greater the closing pressure in the vessel the louder the sound produced by closure of the valve. Exercise excitement and essential hypertension increase the pressure in the aorta and may increase the aortic second sound. Any of the many conditions associated with pulmonary hypertension—congenital heart disease mitral stenosis congestive heart failure and idiopathic pulmonary hypertension—will produce an increased pulmonic second sound.

The faster the pressure falls during the latter part of systole the more abrupt the closure of the valve. The result may be a greater proportion of high pitched vibrations and a louder sound. The increased aortic second sound in some patients with aortic insufficiency may in part be produced by this mechanism.

A fall in systemic blood pressure due to hypotension, circulatory failure or shock will result in a diminished aortic second sound. With infundibular and valvular pulmonary stenosis the pulmonic

second sound will be diminished or absent owing in part to the low closing pressure

In congestive failure in older patients the relative loudness of the aortic and pulmonic second sounds may show changes that are of diagnostic value. When the failure in these patients is compensated the aortic second sound is louder than the pulmonic second sound. When failure occurs the pulmonary artery pressure increases and the pulmonic second sound increases. At the same time the systemic pressure may decrease and the aortic second sound decrease. Thus the pulmonic second sound will be louder than the aortic sound. As the patient improves with treatment the pulmonary artery pressure decreases and the systemic pressure increases. The aortic second sound first becomes equal to the pulmonic second sound and then becomes louder.

2 PATHOLOGIC CHANGES IN THE VALVES —If the valve remains flexible mild thickening of the valve such as occurs with rheumatic fever and possibly arteriosclerosis may increase the second sound. If the valves are markedly thickened and calcified and the motion is limited the second sound is diminished or absent as in aortic stenosis.

3 CHANGES IN THE STRUCTURE OF THE VALVE RING AND GREAT VESSELS —Arteriosclerotic or syphilitic changes in the vessel may increase sound production. Dilation of a vessel may change the quality of a sound and in aortic aneurysm the second sound may have a peculiarly resonant quality. Arteriosclerosis of the aorta may increase the aortic second sound especially if there is some dilation. Temporary mild hypertension such as occurs in persons who are blood pressure hyperreactors is less likely to be associated with an accentuated second sound than a persistent hypertension of the same degree with aortic changes.

4 MASKING —A loud systolic murmur may mask a normal or somewhat diminished second sound in aortic stenosis, pulmonic stenosis, patent ductus arteriosus and mitral insufficiency.

SPLIT OR REDUPLICATED SECOND HEART SOUNDS

As has been noted inspiratory splitting is normal and is usually evident only in a small area centering around the second left intercostal space. Splitting of the second sound may not be evident in normal persons. It is difficult to recognize splitting in infants and small children with rapid heart rates and rapid respirations. If respi-

rations are very shallow splitting may be absent. When the intensity of the second heart sound is decreased because of emphysema or a heavy chest wall splitting may not be evident. In older persons the pulmonic second sound may be faint and only the aortic second sound may be heard. In some normal persons no reason may be evident for the absence of recognizable splitting.

Splitting is *absent* in some congenital and acquired heart conditions owing to the following causes: (1) only one valve may be producing sound. In the tetralogy of Fallot (Figs 12 and 37) only

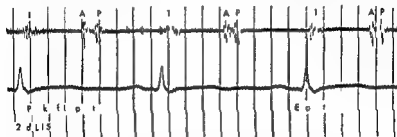

FIG 10—Increased splitting of second sound in right bundle branch block. The splitting is evident in expiration and becomes more marked on inspiration. The aortic second sound (*A*) precedes the pulmonic second sound (*P*). There is a faint systolic murmur in this patient but most of the vibrations other than the heart sounds are due to respiration and muscle noises.

the aortic sound can be heard. The second sound may have a pure and tonelike quality. (2) one of the sounds may be masked by a loud murmur. This masking may occur in aortic or pulmonic stenosis (Figs 36 and 38). (3) one sound may be so accentuated that it masks the other sound. This situation may occur with pulmonary or systemic hypertension (Fig 12). By listening in an area where the sound is not so intense one may sometimes recognize splitting, e.g., listening in the fourth left intercostal space in pulmonary hypertension.

Splitting may be *increased or altered* in the following conditions:

1. **RIGHT BUNDLE BRANCH BLOCK**—In this condition excitation of the right side of the heart is delayed and as a result the pulmonary valve closure is delayed. Splitting of the second sound is present in expiration and is further increased and marked in inspiration (Figs 10 and 12). The diagnosis of right bundle branch block can often be made or suspected on this finding alone.

2. **LEFT BUNDLE BRANCH BLOCK**—Excitation of the left side of

the heart and aortic closure are delayed. The aortic component of the second sound will follow the pulmonic component a reversal of the usual state because of this the splitting is more evident in expiration (paradoxical splitting) when right ventricular systole is shortest and the pulmonic second sound early (Figs 11 and 12). The splitting of the second sound in left bundle branch block is not as evident as that in right bundle branch block—possibly because it is more common in age groups where splitting may normally not be evident.

3 INCREASED RIGHT VENTRICULAR EMPTYING TIME—In atrial septal defects the increased blood flow through the right ventricle

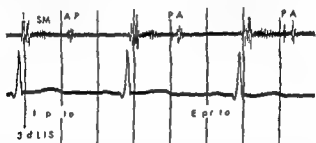

FIG 11—Paradoxical splitting of second sound in congenital aortic stenosis. Because of the aortic stenosis the left ventricular systole is prolonged and the aortic second sound is delayed. In expiration therefore when the right ventricular systole is short the pulmonic second sound occurs early and there is splitting. In inspiration right ventricular systole is prolonged and the pulmonic second sound now falls at about the same time as the aortic sound giving a single or almost single sound.

produces a delay in the pulmonic second sound (Figs 35 and 38). Partial right bundle branch block if present may also play a part. With large atrial septal defects the splitting is slightly or not at all increased by inspiration—presumably because filling of the right ventricle is already markedly increased and cannot be further increased by inspiration.

Pulmonary valvular and infundibular stenosis produce a delay in the pulmonic second sound if the sound is heard (Figs 12, 36 and 38).

4 INCREASED LEFT VENTRICULAR EMPTYING TIME—In most patients with aortic stenosis normal splitting of the second sound occurs if an aortic second sound is present. However severe aortic stenosis may be associated with a delay in the aortic second sound because of increased left ventricular emptying time. The pulmonic

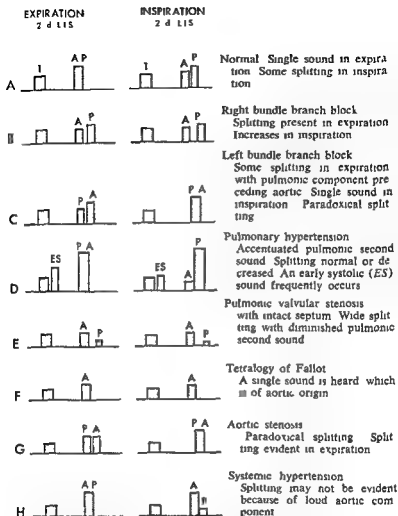

FIG 12—Changes in second sound A aortic second sound P pulmonic second sound ES early systolic sound

second sound then precedes the aortic second sound and a paradoxical splitting occurs since the splitting is most evident in expiration (Fig 11) If a loud systolic murmur masks the pulmonic second sound splitting may not be evident The resulting pure second sound is especially evident in congenital aortic stenosis

THIRD HEART SOUND

The third heart sound occurs shortly after the second heart sound (0.13 to 0.18 second) (Fig 2 A) It is produced either by the closure of the atrioventricular valves at the end of the rapid ventricular filling or by the vibrations of the ventricular walls under the impact of and distention by the incoming stream of blood in rapid ventricular filling Because of its low intensity and low pitch (lower than either of the other heart sounds) it is not commonly heard although it can often be recorded The frequency with which it is heard depends on how often it is looked for in the correct manner (1) it is best heard in children and patients with thin chest walls (2) the room must be quiet and the patient recumbent or in the left lateral position The sound may disappear if the patient sits up (3) the examiner must hold the bell chest piece very lightly and must concentrate on early diastole (4) the third sound is usually best heard at the point of the apex impulse or just medial to the apex impulse (5) it is best heard usually just at the onset of expiration Occasionally a third heart sound produced in the right side of the heart is better heard during inspiration The third sound may disappear if the breath is held after a deep inspiration (6) the sound is increased by exercise pressure on the abdomen or lifting of the legs (7) for some reason the sound is best heard at the very start of auscultation Some type of accommodation occurs with continued listening which makes the sound less evident

If attention is paid to the factors mentioned above a normal third heart sound may be heard in many children and in some adults The occurrence of an abnormally loud third heart sound is discussed under *protodiastolic triple rhythms* on page 58

CHAPTER 5

Abnormal and Extra Heart Sounds

OPENING SNAP OF THE MITRAL VALVE

A STENOTIC MITRAL VALVE that has retained some degree of flexibility may produce a sound when it opens. This sound usually occurs 0.08 to 0.10 second after the second sound and has been called the opening snap of the mitral valve. Phonocardiograms occasionally show small vibrations at this point in normal persons but usually no audible sound is present. In such cases of mitral stenosis the valve resembles a hammock with a hole in the middle (Fig. 42 A). During systole the hammock bulges into the atrium. At the end of systole as the pressure in the left ventricle drops below that in the left atrium the hammock is snapped back and bulges into the left ventricle. The higher the pressure in the left atrium the more forcible the movement of the valve and the louder the sound. Other factors involved in the increased sound production would be similar to those resulting in an increased first sound in mitral stenosis (p. 36).

The sound is high pitched and of a snapping or clicking quality. It may be louder in some areas than the second heart sound which it resembles. It is always associated with a good and usually accentuated first heart sound. The opening snap may be heard over the entire precordium but is best heard along the left border of the sternum at about the fourth intercostal space (Fig. 13). In this area the sharp clicking character is marked and the sound can be easily recognized. At the apex the other sounds associated with mitral stenosis, accentuated first sound and middiastolic murmur, may mask the opening click unless attention is directed toward it. In the

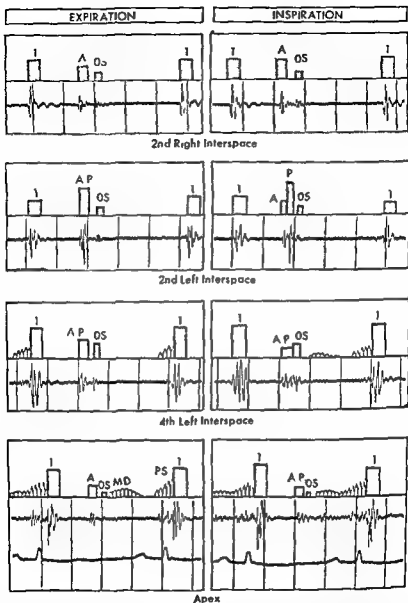

FIG 13—Opening snap of mitral valve The opening snap of the mitral valve (OS) is usually loudest in the fourth left intercostal space. In this area it has a clicking sound. It is most evident in expiration but is usually recognized in inspiration. In the second left interspace the opening snap is usually heard in expiration. However, in inspiration in this area the pulmonic second sound (P) moves into the space between the aortic second

pulmonic area the opening snap must be separated from a split second sound. Separation can usually be accomplished by recognition of both the split second sound and the opening snap on the basis of differential changes that occur on respiration; these are described in detail below. The sound is often well heard in the aortic area where it has less of a snapping quality. The opening snap of the mitral valve is probably the most commonly heard extra sound in the aortic area.

The opening snap of the mitral valve usually indicates a flexible valve and its presence is evidence that the valve is probably suitable for operation. Since it is often an early sign of mitral stenosis, the opening snap is not in itself an indication for operation. The snap is not heard with few exceptions when the valve is markedly fibrosed and calcified and cannot move—although it is heard at times when the valve is quite thickened. It persists after the onset of auricular fibrillation and in most instances after mitral commissurotomy even though the clinical results may be excellent.

Since the time interval between the beginning of the second sound and the opening snap of the mitral valve represents the time from the closing of the semilunar valves until the pressure in the left ventricle falls below that in the left atrium, the higher the left atrial pressure, the shorter will be the time between the second sound and the opening snap. Furthermore, with increased left atrial pressure, the first heart sound will be delayed as the pressure in the left ventricle during isometric contraction builds up to that in the left atrium (Fig. 25). If the left atrial pressure decreases as a result of mitral commissurotomy, the delay in the first sound (as measured by the interval between the onset of the QRS complex of the electrocardiogram and the beginning of the first heart sound) should decrease and the second sound opening snap interval should increase. These changes can be evaluated only on phonocardiograms.

sound (A) and the opening snap and it is often difficult to hear the opening snap after the pulmonic sound, especially if the pulmonic second sound is accentuated. With careful listening, all three sounds can sometimes be distinguished. The opening snap is usually well heard in the second right intercostal space and is the most common extra sound heard in that area. Since the pulmonic second sound is not evident in this area, the sound is equally well heard in inspiration and expiration. The opening snap is present at the apex but usually is not as loud as in the fourth left intercostal space. Often the accentuated first sound and the middiastolic (MD) and presystolic murmurs (PS) mask the opening snap.

but may be helpful as a simple way of evaluating the result of mitral commissurotomy

The opening snap can be distinguished from a split second sound on the following bases

1 A split second sound is loudest in the pulmonic area the opening snap is loudest to the left of the sternum in about the fourth intercostal space When the pulmonic component is accentuated a reduplicated second heart sound may be heard along the left

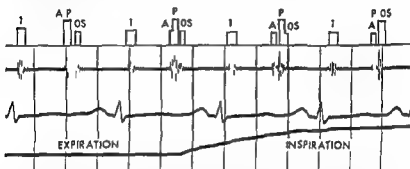

FIG 14—Opening snap of mitral valve In this patient the opening snap (OS) is quite close to the aortic (A) and pulmonic (P) second sound in expiration and the splitting that occurs on inspiration is enough to place the pulmonic second sound on top of the opening snap The two sounds heard on expiration are therefore (1) the combined aortic and pulmonic second sounds and (2) the opening snap On inspiration the two sounds are (1) the aortic second sound and (2) the combined pulmonic second sound and opening snap

border of the sternum but the splitting is still most evident in the pulmonic area

2 With careful listening in the pulmonic area during respiration both the split second sound and the opening snap can be recognized On expiration the splitting of the second sound is minimal or absent and the opening snap is evident at a definite interval after the second sound (Figs 13 and 14) On inspiration the splitting of the second sound is increased and becomes evident (Figs 13 and 14) The opening snap maintains a constant interval to the aortic or first component of the second sound and when the second sound is split the pulmonic component moves into the interval between the aortic second sound and the opening snap Since the pulmonic second sound is often somewhat accentuated the opening snap which now immediately follows it is heard with difficulty When the

pulmonic second sound is not loud all three sounds may often be recognized in inspiration a very obvious snap that follows a single second sound is heard in expiration When the opening snap closely follows the second sound the pulmonic second sound during inspiration may actually be superimposed on the opening snap (Fig 14)

3 The opening snap of the mitral valve is usually evident in the aortic area and here it follows the second aortic sound at an interval which is not affected by respiration

4 Although a split second sound may occur with or without an accentuated first heart sound the opening snap of the mitral valve occurs only with a good or accentuated first sound

The opening snap can be distinguished from a normal or abnormally accentuated third heart sound on the following bases

1 The third heart sound is loudest near the apex and unless quite loud is not easily heard elsewhere in the precordium Some of the protodiastolic triple rhythms and right sided gallop rhythms may be heard best along the left border of the sternum but these occur infrequently in mitral stenosis

2 The third heart sound normal or abnormal is more widely separated from the second heart sound than the opening snap

3 The third heart sound is of much lower pitch and does not have the sharp character of the opening snap in the fourth left inter costal space

4 An opening snap is associated with a normal and usually accentuated first sound and other evidences of mitral stenosis

An opening snap of the tricuspid valve may occur It is of maximum intensity at the lower end of the sternum and may be well heard or even maximum along the lower right border of the sternum Since the opening snap of the mitral valve is much more common and is widely heard caution must be exercised in making the diagnosis of an opening snap of the tricuspid valve It may be considered when in the presence of other evidence of tricuspid stenosis the opening snap is of maximum intensity at the lower end of the sternum or to the right of the sternum

It should be possible to distinguish the tricuspid opening snap phonocardiographically since with respiration the snap should maintain a constant time interval with the pulmonic component of the second sound rather than with the aortic component A phono-

cardiographic study of several patients with tricuspid stenosis associated with mitral stenosis indicates that the opening snap of the tricuspid valve usually occurs just before that of the mitral valve and is difficult to recognize by ear in the presence of an opening snap of

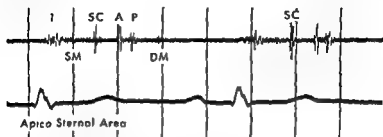

FIG 15—Systolic click. This patient had an atrial septal defect and the midsystolic click (SC) was heard only on one occasion. The patient had been seen several other times and no systolic click was heard. The click was most evident in expiration. It was not heard in the pulmonic or aortic region but was confined to the area between the apex and the left border of the sternum.

Note the split second sound which is characteristic of atrial septal defect. In this condition the split second sound is often evident at the apex in spite of the absence of an accentuated pulmonic sound. A middiastolic (DM) murmur is frequently heard in the apico sternal region in patients with atrial septal defects.

the mitral valve. With marked tricuspid stenosis the normal inspiratory splitting of the second sound is decreased, possibly because filling of the right ventricle is limited by the stenosis.

SYSTOLIC CLICKS

Sharp clicking sounds are sometimes heard during systole. They commonly seem to be midsystolic (Fig 15) but may occur in any part of systole. Although there is usually a single click, two or three closely spaced clicks may occur. They show a marked variability in intensity; they may be loud one moment and gone the next. Such variability may occur with change in position, with respiration, or with no obvious cause. The clicks are usually best heard between the lower end of the sternum and the apex. Sometimes very short systolic murmurs start or end with the click.

Systolic clicks are commonly heard in apparently normal persons and seem to have no special significance even when heard in diseased hearts. They may be pleuroperecardial in origin and in

some instances seem closer to the ear than the heart sounds. They have been heard in connection with pericarditis and thickened roughened areas on the pericardium have been found in patients who have displayed these clicks.

Systolic clicks may be confused with a split second sound or opening snap of the mitral valve. Clicks are recognized by their sharp quality, timing, variability and location. The term "systolic gallop rhythm" commonly used when the clicks are present is a poor one since there is usually no gallop cadence.

AUSCULTATORY EVIDENCES OF AURICULAR CONTRACTION

SOUNDS AND MURMURS

1. Phonocardiograms often show some vibrations at the beginning of the first heart sound (Fig. 5). These have been attributed to auricular contraction since they occur before the onset of the QRS complex of the electrocardiogram. Occasionally in normal persons an auricular sound (also called fourth heart sound) may be audible immediately before the first heart sound (Fig. 16). The sound is low pitched and can be heard only if the room is quiet and the bell chest piece is held very lightly on the chest wall (Fig. 2 D).

The sound produced by the auricles may be increased as a result of auricular hypertrophy, increased venous return and changes in ventricular distensibility. The auricular sound thus produced is occasionally louder than the first heart sound. An auricular sound occurs in many conditions and as one becomes aware of this sound it is heard with increasing frequency.

The auricular sound may be produced by either the right or the left auricle. A left auricular sound is best heard near the apex and usually in expiration. The sound is heard in many patients with hypertension and with coronary artery disease (Fig. 16). A right auricular sound is best heard along the left border of the sternum and increases in loudness with inspiration. This sound may occasionally be heard in a normal person (Fig. 16). It occurs in atrial septal defects (Fig. 2 D), severe pulmonary stenosis with intact septum, pulmonary hypertension and Ebstein's disease.

The presence of an auricular sound produces a *presystolic triple rhythm* (p. 58). The sound may be mistaken for a component of

a split first heart sound or for a presystolic murmur except that it is short and not in crescendo

2 With delayed atrioventricular conduction, an auricular sound may occasionally be heard before the first sound in the absence of any other evident cardiac pathology (Fig 18 D) The diagnosis of prolonged atrioventricular conduction can sometimes be made on this basis If the factors favoring production of an auricular sound

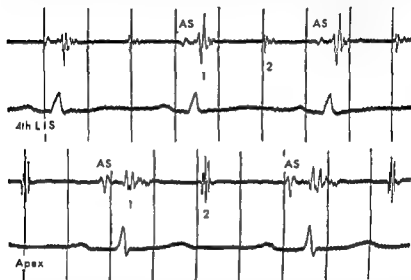

FIG 16—Auricular sounds Upper tracing An auricular sound (AS) was heard along the left border of the sternum in a 28 year old woman with a normal cardiovascular system Because of the location in which it was maximum and the increase in intensity with inspiration it was felt that the sound had its origin on the right side of the heart Auricular sounds produced in the right side of the heart are commonly heard in patients with atrial septal defects (Fig 2 D) and with pure pulmonary stenosis Lower tracing An auricular sound (AS) in a 48 year-old man with systemic hypertension and some left ventricular hypertrophy

are present the sound is more easily recognized in the presence of prolonged atrioventricular conduction When conduction is prolonged the auricular sound may at more rapid heart rates be early or middiastolic rather than presystolic

3 In complete heart block a sound produced by auricular contraction can very often be heard It is most evident in early diastole when the auricular contraction is superimposed upon the phase of rapid ventricular filling (Fig 7)

4 In the presence of mitral stenosis auricular contraction pro

duces a presystolic murmur or a presystolic accentuation of a mid diastolic murmur (p 87)

EFFECT ON THE FIRST HEART SOUND

The intensity of the first heart sound is affected by the time interval between the ventricular contraction and the preceding auricular contraction. Changes in the loudness of the first heart sound due to changes in this time relationship can be recognized in complete heart block (p 33) ventricular tachycardia with independent auricular rhythm (p 35) and acute rheumatic fever with changing atrioventricular conduction (p 33)

TRIPLE RHYTHMS (GALLOP RHYTHMS)

A rhythm consisting of three sounds is called a triple rhythm. The three sounds are usually the first and second heart sounds and a third sound of varied origin e.g. an accentuated third heart sound, an auricular sound, a systolic click. If the three sounds are unevenly spaced and of unequal intensity they may give the impression especially at faster heart rates of a gallop. It seems unwise to label all triple rhythms as gallop rhythms since most of them do not have a gallop cadence and gallop rhythm has by usage over the years become associated with a specific type of triple rhythm. I should like to retain the term gallop rhythm for the triple rhythm produced by an extra sound in diastole and associated with a failing myocardium.

In the gallop rhythm associated with a failing myocardium three factors are usually present: (1) the heart rate is over 90 and usually over 100; (2) a sinus rhythm is present; the gallop rarely if ever occurs in auricular fibrillation; (3) a weakened myocardium is present. Because of the rapid heart rate the gallop sound is usually quite close to mid-diastole; it is difficult and useless to attempt to determine by auscultation whether the extra sound is closer to the second heart sound (protodiastolic) or the first heart sound (presystolic) (Fig 17 and 18 E). It can be made to sound like either one according to how the rhythm is set up in the listener's mind. When the left ventricle is failing the gallop is best heard within the apex but may be widely heard. In chronic right ventricular failure the gallop may be equally loud or louder near the sternum. In acute right heart failure due to a pulmonary embolus the gallop is most definite closer to the sternum. A pulsus alternans and bundle branch

block are often found when a gallop rhythm occurs with left ventricular failure. The gallop rhythm is most commonly seen in failure associated with hypertension, chronic coronary artery disease, and myocardial infarction. Diastolic murmurs are not usually present.

The extra sound in this gallop rhythm is probably produced by the superimposition of the auricular contraction on the phase of rapid diastolic filling; thus the two factors that can produce a diastolic sound in the presence of a failing myocardium are merged (summation gallop). The lack of auricular contraction would account for the absence of this gallop in patients with auricular fibrillation. When the heart rate slows below 90, the gallop usually dis-

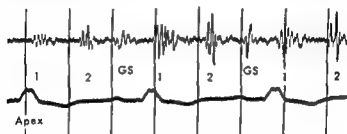

FIG. 17—Gallop rhythm in patient with arteriosclerotic heart disease and failure. The rate is rapid. The gallop sound (GS) occurs in middiastole.

appears, but a faint sound may persist which can now be recognized as occurring either early in diastole or in presystole.

Two types of triple rhythm can usually be recognized at slower heart rates: a *protodiastolic triple rhythm* (*protodiastolic gallop*, *rapid filling gallop*) in which the extra sound is probably an accentuated third sound, and a *presystolic triple rhythm* (*presystolic gallop*, *gallop rhythm auricular gallop*) in which the extra sound is produced by auricular contraction (Fig. 18). These rhythms occur at a normal heart rate and do not have the same implication of myocardial failure as the previously described gallop rhythm. They are, however, usually associated with cardiac disease; occasionally no other evidence of heart disease is present.

A protodiastolic triple rhythm occurs in some patients with mitral insufficiency (Fig. 29), hypertension, left heart failure, and chronic right ventricular failure. In right ventricular failure, the sound is often well heard near the sternum. The protodiastolic sound differs from the normal third heart sound in being louder, more widely heard, and less influenced by position. The abnormal increase in the

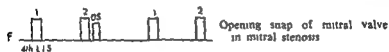

FIG. 18—Table of triple rhythms

third heart sound may be due to one or more of several factors (1) increased flow through the mitral or tricuspid valve resulting in an increase in the forcefulness with which the blood enters the ventricles (2) changes in the muscular tone of the ventricles due to incipient failure of the right or left ventricle and (3) an increased amount of residual blood in the ventricles. The intensity of the protodiastolic sound can be decreased by pooling the blood in the extremities by means of tourniquets.

In constrictive pericarditis an extra sound may be heard that is closer to the second sound than the usual protodiastolic gallop sound. Nevertheless this sound is probably a rapid filling sound rather than an opening snap and may occur early because the resistance of the ventricle to filling is increased by the constrictive pericarditis.

Presystolic triple rhythms have been discussed under auricular sounds (pp 55 and 56)

CHAPTER 6

Murmurs General Considerations

PRODUCTION

MOST MURMURS ARE produced by turbulent blood flow. The occurrence and degree of turbulence will depend on the velocity of blood, the nature and configuration of any obstruction, and the viscosity of the blood. A brief review of some of these factors is warranted.

1 VELOCITY OF BLOOD FLOW—The center part of the blood stream flows faster than the periphery, and above a certain velocity eddies form in the current because of this difference in speed of flow. Turbulence with resulting murmurs may be produced in a normal heart if the velocity of flow exceeds a critical level. Increased velocity of flow may be a partial cause of murmurs heard in exercise, thyrotoxicosis, and anemia. With roughening of a vessel wall the critical speed necessary to produce turbulence is decreased; on the other hand, a murmur due to obstruction may disappear if the velocity of blood flow becomes less than the critical speed necessary to produce turbulence.

2 OBSTRUCTION—A gradual constriction of a vessel will not produce turbulence, but a sudden constriction followed by a return to the original size will produce turbulence and a murmur. A sudden dilation of a vessel without a previous constriction will produce turbulence; in comparison with the dilation, the normal vessel is now relatively constricted. Mitral stenosis and aortic stenosis constitute a constriction that produces a murmur. Similar murmurs may be heard when the left ventricle is dilated and the mitral valve is of normal size, or when the aorta is dilated and the aortic valve is of normal

size Here the normal mitral and aortic valves are relatively constricted in relation to the dilated left ventricle and aorta

3 **VISCOSITY**—The dampening effect of the viscosity of the blood on turbulence possibly accounts for the fact that very few murmurs are normally heard With marked increase in the viscosity of the blood such as occurs in some congenital cardiac anomalies the tendency for production of murmurs is decreased On the other hand the diminished viscosity of the blood in anemia may account in part for the murmurs heard in this condition

4 **OTHER SUGGESTED MECHANISMS OF MURMUR PRODUCTION** When a regurgitant stream strikes the edge of a valve and causes it to vibrate a murmur is produced in the same manner that a note is produced in a reed instrument The pitch in this type of murmur may be higher than that resulting from a constriction

Collision murmurs may originate when the cardiac or vascular wall is struck by a current of blood for example when the regurgitant current of blood in mitral insufficiency strikes the wall of the left auricle or when a stream of blood through a stenosed aortic or pulmonary valve strikes the vessel wall

Normal structures such as the chordae tendineae or unusual structures such as the so-called ventricular moderator bands may be set into vibration and produce rather musical murmurs It is conceivable that the entire heart or a major section of the heart or great vessels may be set into vibration at its natural frequency by the motion of the blood through it Some such mechanism may play a part in the production of innocent murmurs

5 **COMBINATION OF FACTORS**—The velocity of blood flow is a factor influencing the occurrence of murmurs with any of the other factors The murmur of mitral stenosis may not be heard at rest but becomes evident with exercise tachycardia and thyrotoxicosis On the other hand a quite evident murmur of mitral stenosis may disappear with decrease in blood flow resulting from decompensation or severe myxedema Most murmurs are louder after exercise In anemia there is an increased velocity of blood flow and a decrease in viscosity both of which would tend to produce murmurs Vibration of the valve together with collision of the regurgitant stream with the heart wall may play a part in producing the murmur of mitral insufficiency Constriction together with the collision of the stream with the vessel wall may play a part in producing the murmurs of aortic and pulmonary stenosis

INSUFFICIENCY AND STENOSIS

INSUFFICIENCY—A valve that cannot close and thus permits the reflux of blood is said to be insufficient. Insufficiency or regurgitation may occur either because of pathologic changes involving the valve or because of changes in the supporting structures around the valves. The pathologic changes in the valves may vary from minor deformities to marked thickening and shortening of the cusps and chordae tendineae with immobilization of the valves. Changes in the supporting tissues consist of dilation of the valve ring and in the case of the atrioventricular valves dilation of the ventricles to the point where the chordae tendineae may not be long enough to permit the valve edges to approximate. Involvement of the valve cusps is called *organic insufficiency*. When the valve cusps are not involved the terms *functional insufficiency*, *valvular incompetence* and *relative insufficiency* have been used. Since the insufficiency is due to pathology involving the heart muscle if not the valves the term *functional* is misleading. If *valvular incompetence* were used to refer only to the insufficiency occurring without valvular damage it would be an excellent term for this condition. In general however *insufficiency* and *incompetency* are used interchangeably when the pathology is in the valves. The term *relative insufficiency* does not give an accurate description of the condition since the insufficiency is not relative to anything. *Relative insufficiency* however does not have the objection of implying a functional heart condition and clearly separates the condition from organic mitral insufficiency.

STENOSIS—A decrease in the size of a valve due to pathologic changes in the valve produces an *organic stenosis*. The term *relative stenosis* is used when the valve itself is normal but when the chamber or vessel beyond the valve is enlarged in this instance the term *relative* is highly appropriate.

DESCRIPTION OF MURMURS

TIMING AND DURATION—Systolic murmurs that last throughout systole are called *holosystolic murmurs*. If the rate is slow enough variations in the timing of a murmur during systole may be evident. The quality of the murmur and the point of maximum intensity however are much more important than timing in the case of systolic murmurs. Diastolic murmurs may very definitely occupy one or another portion of diastole and therefore may be described as

early diastolic when they start with the second sound *middiastolic* when there is a short pause after the second sound and *late diastolic* or *presystolic* when due to auricular contraction A *continuous murmur* is heard in systole and diastole and has the same quality in both phases

INTENSITY—Freeman and Levine's* system of grading intensity on a basis of one to six intensity works very well A system based on one to four does not give an adequate range In the one to six system the numbers have the following connotations

- One—Very faint
- Two—Faint
- Three—Moderately loud
- Four—Loud
- Five—Very loud
- Six—Loudest possible

Grade One murmurs can be heard only with concentration in quiet rooms Grade Six murmurs can usually be heard without holding the stethoscope on the chest wall The intensity number should be followed by a six to indicate that the scale of six has been used thus a loud murmur would be indicated by 4/6

The *point of maximum intensity* of a murmur is usually the most important characteristic of the murmur and must be determined accurately Murmurs produced in different portions of the heart are transmitted to different locations on the chest wall

The loudness of a murmur like the loudness of the heart sounds will vary with extracardiac factors This variation must be taken in to consideration when correlating the intensity of a murmur with the amount of valvular involvement

It has been noted that the intensity of a murmur will vary with velocity of blood flow Since heart rate is often closely correlated with cardiac output and therefore velocity of flow murmurs may be less evident at slow rates than at rapid rates This fact should be recognized in making comparison of murmurs on different occasions

When the intensity of a murmur during any one cycle increases the murmur may be said to be *crescendo* When it decreases during the cycle it is said to be *decrecendo*

PITCH AND QUALITY—Low pitched murmurs are usually described as rumbling high pitched murmurs as blowing Both low

*Freeman A R and Levine S A The Clinical Significance of the Systolic Murmur Ann Int Med 6 1371 1933

and high pitched murmurs as they increase in loudness become more harsh as a result of the addition of medium and high pitched vibrations. Harsh murmurs give an impression of marked turbulence. A medium pitched murmur often gives the impression of roughness. Murmurs like heart sounds are essentially noises but when the pitch is clear the sound may have a tonelike or musical quality. Murmurs with unusual qualities have been described as sea gull murmurs, cooing murmurs etc.

EFFECT OF EXERCISE ON MURMURS—Exercise increases the velocity of blood flow and in most instances the loudness of murmurs. Occasionally at rapid heart rates and with the extraneous noises incident to the exercise murmurs may become less evident. Exercise is valuable for increasing the intensity of faint murmurs and often important murmurs may be heard only after exercise. On the other hand faint murmurs of no significance may be heard in normal persons after exercise. They have the characteristics of innocent murmurs and not of the murmur of mitral insufficiency. Exercise is of no value in distinguishing innocent murmurs from organic murmurs since both are usually increased in loudness by exercise. For evaluation of the degree of valvular involvement and for comparison of auscultatory findings on different days observations made with the patient at rest are more valuable than those after exercise.

TRANSMISSION OF MURMURS

Three phases of the transmission of murmurs will be considered (1) factors influencing the location of the point of maximum intensity of a murmur (2) factors influencing the transmission from the point of maximum intensity (3) changes in the quality of murmurs on transmission.

1 FACTORS INFLUENCING THE LOCATION OF THE POINT OF MAXIMUM INTENSITY OF A MURMUR—This point is primarily of course determined by the location of the valve involved. The direction of the stream of blood through the valve however is of great importance because in addition to the vibrations produced in the valve the turbulence produced by the stream accounts for much of the sound. Any surgeon can prove this by noting on which side of a pathologic valve the thrill is felt. The importance of the direction of the stream of blood is illustrated in the case of aortic valve lesions. In aortic stenosis some of the sound is produced by vibrations set

up in the valves as the blood rushes at high speed past a narrowed orifice. Much of the sound is produced in the aorta by turbulence and collision. The murmur therefore is better heard in the second and first right interspaces and up into the neck. In aortic insufficiency the murmur is produced by the regurgitant stream of blood flowing into the left ventricle. Most of the murmur is probably produced in the region of the valve and the murmur is best heard along the left border of the sternum.

Another factor influencing the point of maximum intensity is the nature of the tissues between the point of origin of the murmur and the chest wall. In an open chest it can easily be shown that the murmur of mitral insufficiency is best heard over the left auricle. The left auricle however is separated from the chest wall by sound insulating tissue—the lung. The murmur is thus best heard over the left ventricle at the apex. In unusual instances in which the left auricle is markedly enlarged and extends anteriorly the murmur may be best heard above the apex where the auricle is close to the chest wall.

2 FACTORS INFLUENCING THE TRANSMISSION OF A MURMUR FROM THE POINT OF MAXIMUM INTENSITY—The most important factor influencing the transmission of a murmur is the intensity of the murmur. The louder a murmur the greater the area over which it will be heard and very loud murmurs will be heard all over the chest and may be transmitted by the bones of the arms to the olecranon process. This does not mean that the bones play an important role in the transmission of most murmurs. Bones transmit sounds much better than soft tissues because of their rigidity. The murmurs however are produced in the soft tissues and a marked difference in the density and structure occurs at the interphase between the soft tissues and the bone. Most of the sound when it reaches this interphase will be reflected and very little sound will enter the bone. If a very loud murmur is present it may enter the bone in some strength and be widely transmitted by the bone.

The direction of the stream which produces turbulence can play a part in the direction in which a murmur is heard. The loud systolic murmur heard in aortic stenosis is produced for the main part at the valve and the first part of the aorta. Since it is close to the neck and loud it should be and is well transmitted into the neck. It would seem quite likely however that the turbulent flow could extend high into the aorta and possibly the larger vessels. Thus the sound heard

in the neck may represent not only sound transmitted from the valve and ascending aorta but some sound actually produced in the neck. A moderately loud murmur of aortic stenosis is transmitted into the neck better than a louder murmur of patent ductus arteriosus in which the turbulent jet is into the pulmonary artery.

3 CHANGES IN QUALITY OF MURMURS WITH TRANSMISSION — The reason why the quality of a murmur may change on transmission has been discussed on pages 12 and 13. Harsh murmurs may lose their harshness and most murmurs become lower in pitch.

An additional factor influencing the quality of transmitted murmurs might be considered. Most structures when set into vibration have a natural vibration frequency. In transmitting sound these structures exaggerate frequencies similar to their natural frequency. Frequencies lower than the natural frequency are much better transmitted than higher frequencies. The lungs have a natural frequency somewhere between 130 and 180 per minute and they should therefore favor transmission of frequencies at and below this range. What the natural vibration frequency of the heart is and how it affects transmission is not known.

RELATION OF MURMURS AND THRILLS

A thrill is a palpable manifestation of a murmur; the fingers instead of the ears are used to determine the presence of vibration. Since the fingers are much less sensitive and discriminating than the ears, the vibrations have to be more intense before they are felt. The fingers furthermore do not make the fine distinction of pitch and quality. A thrill does not tell more about the nature of the underlying lesions than the ear has already learned. The association of a thrill with certain lesions such as aortic stenosis in the minds of most people has done more harm than good. Many lesions which when severe produce a thrill should and can be recognized by trained auscultation long before the onset of the thrill.

Thrills are most commonly felt in association with loud, harsh murmurs. High pitched murmurs such as the murmurs of aortic and mitral insufficiency are not usually associated with thrills. Low pitched murmurs might theoretically be felt better than they can be heard since the fingers are sensitive to vibrations that the ear cannot hear (below 20 per second). There is however little practical value in this theory.

CHAPTER 7

Systolic Murmurs

THE QUESTION is often asked: How significant is a systolic murmur? The answer is: What systolic murmur and at what stage in its development? The importance of systolic murmurs is often judged by their loudness and it is true that there may be a correlation between the loudness of a systolic murmur and the presence of underlying pathology. Some innocent murmurs however may be loud especially in children and some faint organic murmurs may be very significant. Nearly all loud organic murmurs other than congenital murmurs must have been faint at one time. Other criteria than loudness are better when one is judging the importance of a systolic murmur. Most systolic murmurs can be correlated with the underlying pathology and the question then becomes not what is the significance of the murmur but what is the significance of the pathology.

THE SYSTOLIC MURMUR OF MITRAL INSUFFICIENCY

TIMING AND DURATION —The murmur of mitral insufficiency is systolic because it is produced by regurgitation through a valve which should be closed during ventricular systole (Fig 20). The murmur usually starts with the first sound and if loud may mask the first sound. Louder murmurs last throughout systole (holosystolic) and changes in loudness during systole are not very evident.

POINT OF MAXIMUM INTENSITY AND AREA OF TRANSMISSION —Maximum intensity is usually at the apex. If the murmur is faint it is heard only in a small area at the apex (Fig 19). When of moderate intensity the murmur may be heard medially in diminishing intensity. If the heart is not enlarged the murmur is poorly transmitted

Standard for Sounds at Apex

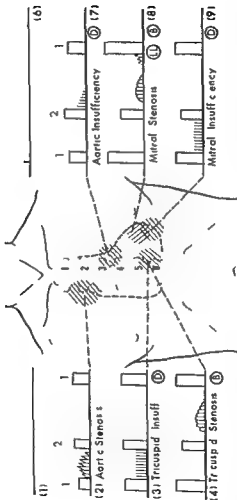

Fig 19 ---Areas in which murmurs produced by aortic mitral and tricuspid valves are heard when they are faint These are also usually the areas in which these murmurs are of maximum intensity when they are loud With increase in heart size the point of maximum intensity of the mitral and tricuspid murmurs may move laterally

toward the axilla since the lungs effectively dampen it. If the murmur is loud and especially if the heart is enlarged so that it is closer to the chest wall laterally the murmur may be clearly heard in the axilla and even posteriorly in the lung bases. Even when the murmur is very loud it is poorly transmitted above the third intercostal space into the basal area.

A markedly enlarged left auricle that extends anteriorly to the chest wall may cause the maximum intensity to be above and medial to the apex. Lung pathology that changes the position of the heart may also change the position of the murmur.

PITCH AND QUALITY —When the murmur is of faint or moderate intensity it is characteristically high pitched and has a blowing quality. A murmur with this characteristic pitch and quality and of maximum intensity at the apex can be considered as due to mitral insufficiency in the absence of other corroborative findings. As the murmur increases in intensity it may remain essentially high pitched or become more harsh because of the addition of medium pitched components. This change in pitch and quality in part may be due to the greater amount of sound produced and in part may be associated with differences in pathology of the valve. Since the murmur is high pitched the *diaphragm chest piece* is best for its detection.

POSITION OF THE PATIENT —The murmur is usually evident in all positions but when faint it may be best heard in the left lateral position immediately after exercise. In some patients it is best heard when they are sitting up leaning forward and to the left. For faint murmurs the room must be quiet and it may take a minute or two of concentration on systole to hear the murmur. One is often asked

Why worry about such a faint murmur? Does it have any significance? The answer is definitely Yes. The murmur is characteristic and even if it is faint it indicates mitral insufficiency. In a child with questionable symptoms of acute rheumatic fever this is a highly important finding.

EFFECT OF RESPIRATION —With inspiration the murmur remains unchanged or diminishes somewhat in loudness. This is probably due to the increased size of the lungs and their increased dampening effect on the heart sounds and murmurs.

CHANGES IN THE HEART SOUNDS —With a fibrotic immobile valve the first sound may be diminished. If the valve remains flexible the first heart sound may be normal and actually if some mitral

stenosis is present it may be increased. Loud systolic murmurs may mask the first sound so that even if it is normal it may appear to be faint or absent. If the bell chest piece is held first lightly and then heavily in contact with the chest wall the change that occurs in loudness of the first sound will make the sound more evident. With loud murmurs the second sound may also be masked at the apex.

Splitting of the second sound is usually normal but may be increased in severe mitral insufficiency because of rapid emptying of the left ventricle with early closure of the aortic valve.

An abnormally loud third heart sound is often present with

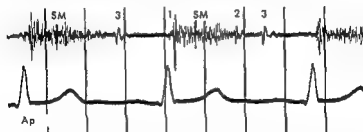

FIG 20—Murmur of mitral insufficiency. The holosystolic character of the murmur is illustrated. The intensity shows some variation but remains very much the same throughout systole. The murmur (SM) starts with the first heart sound and continues up to the second heart sound. Both heart sounds may be masked by the murmur. A third heart sound which is often heard in severe mitral insufficiency is present. When the third heart sound is loud it may be mistaken for a masked second heart sound. Although the murmur is so loud that the first heart sound is not very evident to the ear the phonocardiogram shows a good first heart sound.

marked degrees of mitral insufficiency (Fig 20). This third sound may be louder than and be mistaken for the second heart sound. The presence of a third heart sound in a patient with mitral valve involvement is of diagnostic value since it indicates that the valvular lesion is predominantly an insufficiency and not a stenosis (p 91).

RELATION OF LOUDNESS OF MURMUR TO DEGREE OF MITRAL INSUFFICIENCY—It is frequently stated that in some patients no mitral insufficiency is present even though there is a loud murmur and that a marked mitral insufficiency can occur with practically no murmur. These situations in my opinion are rare. A surprisingly good correlation between the intensity of the murmur and the degree of mitral insufficiency (as determined in operation for mitral steno-

sis) will be found if the following factors are taken into consideration

1 If all the auscultatory phenomena are decreased because of emphysema large breasts or obesity a faint murmur is more significant and must be interpreted in relation to the loudness of the other sounds

2 The murmurs of mitral insufficiency and tricuspid insufficiency must be differentiated (p 74)

3 A loud first sound will mask a following systolic murmur The masking may be overcome in part by using the diaphragm chest piece or by using the bell chest piece with pressure Attention must be directed to systole

4 In the presence of loud or moderately loud systolic murmurs in the aortic area systolic murmurs at the apex must be interpreted cautiously (pp 73 and 80)

If these factors are taken into consideration the correlation between the intensity of the murmur and the degree of insufficiency is good although some discrepancies will be observed Some investigators have found that of patients operated on for mitral stenosis a moderate percentage will have systolic murmurs with no mitral insufficiency This has been infrequent in my experience Scarring and calcification of the anterior leaflet of the mitral valve have been considered a cause of the systolic murmur in such patients and it is possible that this condition may produce a systolic murmur but I doubt that this lesion would produce the characteristic murmur of mitral insufficiency

CONDITIONS PRODUCING MITRAL INSUFFICIENCY—Mitral insufficiency resulting from rheumatic or rarely arteriosclerotic involvement of the mitral valve is referred to as *organic mitral insufficiency* Mitral insufficiency due to conditions which involve the heart but do not affect the valves is referred to as *relative or functional insufficiency* Relative insufficiency may result from

1 Dilation of the mitral ring or failure of the muscles around the mitral ring to contract properly because of weakness of the muscles or calcification of the annulus fibrosus

2 Dilation of the left ventricle so that the chordae tendineae are too short to permit the valve to close

3 Improper closure of the mitral valve because of the absence of auricular contraction as in auricular fibrillation

DIFFERENTIATION—The systolic murmur of mitral insufficiency

SYSTOLIC MURMURS

cy must be differentiated from other systolic murmurs of maximum intensity at the apex. Not many murmurs fortunately other than mitral insufficiency are maximum at the apex and very few of these are high pitched. Murmurs having their origin in the aortic valve and possibly the first part of the aorta are usually well heard at the apex and in older patients with deep chests or emphysema the murmur is often louder at the apex than in the second right intercostal space (p 76). Analysis of an apical systolic murmur depends therefore on the findings in the aortic area. If no systolic murmur is heard in the second right intercostal space a high pitched systolic murmur of maximum intensity at the apex is almost surely due to mitral insufficiency. If a systolic murmur is heard in the second right intercostal space an apical systolic murmur must be interpreted more cautiously. This is discussed on page 80.

Apical systolic murmurs that are medium pitched and rough rather than high pitched present a problem. (1) Many of these murmurs have their origin in the aortic region. This is true even when on first examination there appeared to be no murmur in the second right intercostal space. A careful re-examination of the aortic region with the patient sitting and holding his breath in expiration may reveal a faint systolic murmur that has the same pitch as the apical murmur. (2) Careful check will sometime show that the murmur is actually louder medial to the apex or along the left border of the sternum. Such a murmur should be studied for the characteristics of an innocent systolic murmur (p 82). (3) Some medium pitched apical systolic murmurs may be due to mitral insufficiency but other evidence should be sought for confirmation. Loud murmurs of mitral insufficiency may be somewhat harsh. (4) Some of these medium pitched murmurs are best labelled as of unknown origin.

A *late systolic murmur* with a crescendo character is occasionally heard. It is often mistaken for a presystolic murmur. This murmur is of maximum intensity at the apex and is high pitched. Because it is often found in patients with no other evidence of heart disease it has been considered by some to be an innocent systolic murmur (p 82). I have seen this murmur in several patients who showed other evidence of cardiac involvement including left auricular enlargement and feel that it is at times due to some type of mitral valve involvement.

THE SYSTOLIC MURMUR OF TRICUSPID INSUFFICIENCY

The murmur of tricuspid insufficiency begins with the first sound and when faint is rather short and decrescendo. Louder murmurs last throughout systole. The *point of maximum intensity* is to the left of the lower end of the sternum (Figs 19 and 42 B). When the murmur is faint it is heard only in this area. Louder murmurs, associated with right ventricle enlargement, may be heard as far laterally as the anterior axillary line (Fig 44). The point of maximum intensity however remains between the left border of the sternum and the midclavicular line. Loud murmurs are transmitted to the right of the sternum but fade rapidly toward the base of the heart.

The *pitch and quality* of the murmur are similar to those of the murmur of mitral insufficiency—high pitched and blowing. The murmur is therefore best heard with the *diaphragm chest piece*.

Respiration has a characteristic effect on the murmur of tricuspid insufficiency. The murmur increases in loudness, often quite markedly, with deep inspiration and usually with normal inspiration. In some patients the murmur will be heard only during inspiration. Augmented filling of the right ventricle during inspiration probably produces this phenomenon. With marked tricuspid insufficiency and a loud murmur the effect of respiration on the intensity of the murmur may not be evident. This is true especially in the presence of right ventricular failure and increased systemic venous pressure. Inspiration may not be able to augment the filling of the right ventricle under these conditions. Inspiratory splitting of the second sound may be absent for the same reason.

The *first heart sound* in the tricuspid area may be increased, normal or somewhat decreased, depending on the pathology of the valve and on masking.

Differentiation of the systolic murmurs of mitral and tricuspid insufficiency can usually be made on the basis of the effect of respiration and the difference in the points of maximum intensity. Mitral murmurs are unchanged or diminished on inspiration and the point of maximum intensity is at the apex or, in large hearts, lateral to the apex. Tricuspid murmurs increase in loudness on inspiration and their point of maximum intensity is closer to the sternum. The sign classically associated with tricuspid insufficiency, systolic expansion of the neck veins and liver, is seen only with severe tricuspid insufficiency, is usually associated with right heart failure, and need not be present for the diagnosis to be made.

Relative tricuspid insufficiency as a result of right heart failure is common. In patients with right heart failure it is impossible to determine whether the tricuspid insufficiency is due to organic involvement of the valve, relative tricuspid insufficiency or both. In the absence of evidence of increased pressure in the right ventricle tricuspid insufficiency can be recognized on the basis of the characteristic murmur alone and can be assumed to be of organic origin (Fig. 42).

In acute pulmonary infarction the temporary occurrence of the murmur of tricuspid insufficiency (usually not very loud) has not been given the attention it deserves.

THE SYSTOLIC MURMUR OF AORTIC STENOSIS AND AORTIC VALVULAR DEFORMITY

Aortic stenosis must involve more than 75% of the opening before changes in the pulse wave and blood pressure occur. Minor grades of deformity may produce a systolic murmur with little or no change in the circulatory dynamics. Many murmurs may represent roughening or perhaps mild deformity of the valve without any significant stenosis; one hesitates therefore to call this murmur the murmur of aortic stenosis. It is in these cases that the term aortic valvular deformity is used.

TIMING AND DURATION — The murmur of moderately severe and severe aortic stenosis builds up to a peak in midsystole and then decreases; it is faint or absent by the time the aortic second sound occurs. The murmur recorded on phonocardiograms thus has a diamond shape (Fig. 21). The ear can learn to recognize this very characteristic sound. With lesser degrees of aortic deformity the murmur reaches a peak earlier in systole.

POINT OF MAXIMUM INTENSITY AND AREA OF TRANSMISSION — The point of maximum intensity is usually in the second or first right intercostal space (Figs. 19 and 22). A murmur well heard in the first right intercostal space is likely to be of aortic origin. Murmurs of only moderate intensity are usually well transmitted to the apex and the neck. When the murmur is very loud it is heard over the entire thorax and as far down as the olecranon process of the ulna. In older patients with deep chests and in the presence of emphysema the murmur is often louder at the apex than in the second right interspace. In transmission from the base to the apex there is often an area along the left border of the sternum where the mur-

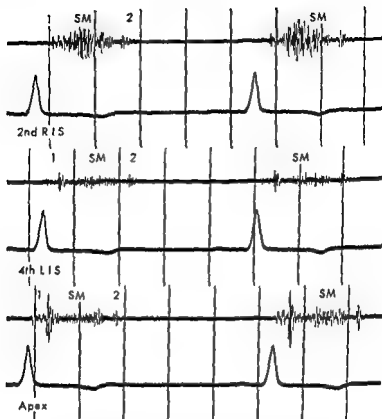

FIG 21 —Murmur of aortic stenosis This murmur (SM) is loudest in the second right intercostal space (upper tracing) and in this area it often shows its characteristic "diamond shape" on the phonocardiogram. Note that the murmur stops well before the second heart sound and that if a second heart sound is present it can usually be heard although if the murmur is very loud there may still be some masking. The murmur is heard well at the apex (lower tracing) and in this area has a quality similar to that in the second right intercostal space. In the fourth left intercostal space (middle tracing) the murmur is not as loud as it is at the apex. Faint murmurs may be heard at the second right intercostal space and at the apex and not be evident along the left border of the sternum.

mur is less intense than it is at the apex or base (Fig 22) Because of changes during transmission (p 67) the murmur may sound somewhat less harsh at the apex than at the base The question of two separate murmurs may thus be posed and at times it may be difficult to decide this point Usually however the rather characteristic quality and pitch of the aortic murmurs will still be recognizable at the apex

PITCH AND QUALITY—Faint murmurs are rough and of medium pitch louder murmurs are harsh and often associated with a thrill Either chest piece may be satisfactorily used At times the murmur is so loud that it can be heard with the stethoscope away from the chest wall

POSITION OF THE PATIENT—The murmur is heard best with the patient sitting up and leaning forward and with the breath held in expiration

CHANGES IN HEART SOUNDS—With advanced degrees of valvular stenosis the second heart sound may be entirely absent in the second right intercostal space with lesser degrees it may be normal or diminished Even when no second sound is heard at the base a second sound of aortic origin may at times be heard at the apex indicating a masking of the sound at the base Sometimes because of some flexibility of the valve a relatively good second sound may be heard in marked stenosis especially congenital aortic stenosis An accentuated pulmonic sound may occasionally account for a second sound heard in the second right intercostal space When both aortic and pulmonic second sounds are heard either normal splitting or paradoxical splitting (Figs 11 and 12) may occur

A third heart sound is at times heard at the apex

RELATION OF INTENSITY OF MURMUR TO SEVERITY OF LESION—Several factors disturb this relationship

- 1 In persons with deep chests or with emphysema the intensity of all sounds at the base may be diminished and severe aortic stenosis may exist with a faint murmur which is easily overlooked The murmur in these patients may be better heard at the apex and mistaken for that of mitral insufficiency The quality of the murmur at the apex is a clue to listen more carefully at the base

- 2 In the presence of marked or moderate aortic insufficiency the amount of blood flowing through the valve during systole is increased and flows by the deformed valve at an increased velocity This velocity of blood flow may increase the loudness of the mur

(1) and second (3) right intercostal spaces. It is well heard at the apex (9). Along the left border of the sternum (4) the murmur usually is less intense than it is at the apex. The murmur is well heard on the right side of the neck (1). The first heart sound is often split (9). A paradoxical splitting of the second heart sound occurs in some patients. It occurs usually in patients with severe stenosis in whom an aortic second sound is still present. The splitting is more evident on expiration (7) than on inspiration (6). A third heart sound is frequently heard at the apex (9) is shown in the third left intercostal space (8). This is frequently heard in patients with aortic stenosis.

(1) and second (3) right intercostal spaces. It is well heard at the apex (9). Along the left border of the sternum (4) the murmur usually is less intense than it is at the apex. The murmur is well heard on the right side of the neck (1). The first heart sound is often split (9). A paradoxical splitting of the second heart sound occurs in some patients. It occurs usually in patients with severe stenosis in whom an aortic second sound is still present. The splitting is more evident on expiration (7) than on inspiration (6). A third heart sound is frequently heard at the apex (9) is shown in the third left intercostal space (8). This is frequently heard in patients with aortic stenosis.

murmur beyond what would be expected from the degree of stenosis

3 With the onset of failure arrhythmia, or shock the murmur may decrease markedly in loudness

OCCURRENCE —Rheumatic fever is the most common cause of aortic valvular deformity and aortic stenosis. Calcific aortic stenosis occurs in an older age group and may be of rheumatic origin. Congenital aortic stenosis occurs more frequently than has been recognized in the past.

DIFFERENTIATION —Differentiation from the more common basal systolic murmur associated with arteriosclerosis and hypertension is given on page 81. When a murmur of mitral insufficiency is present by itself its recognition is no problem. Difficulty arises when a classic murmur of aortic stenosis is present and one must decide whether there is also a murmur of mitral insufficiency. The murmur of aortic stenosis is well transmitted to the apex whereas the murmur of mitral insufficiency is poorly transmitted to the aortic region. The presence of a murmur of similar quality in the two areas therefore usually leaves little doubt that there is an aortic lesion. It may be difficult or impossible however to rule out by auscultation the simultaneous presence of a mitral insufficiency. When the aortic murmur is not too loud and the murmurs are of different quality both lesions are probably present.

THE BASAL SYSTOLIC MURMUR ASSOCIATED WITH ARTERIOSCLEROSIS AND/OR HYPERTENSION

A basal systolic murmur is probably the most common murmur heard in older people and is frequently associated with other evidence of arteriosclerosis or hypertension. The aorta is often widened and tortuous. The murmur is of maximum intensity in the second right intercostal space (Fig. 23). It is of medium pitch and rough rather than harsh like the murmur of aortic stenosis. The murmur is not usually very loud and does not get as loud as the murmur of aortic stenosis but an overlap occurs both in intensity and in quality. The murmur is best heard when the patient is sitting up and leaning forward. Either the diaphragm or the bell chest piece may be used.

The murmur is often well transmitted to the apex and it may be difficult to decide whether an apical systolic murmur in these patients is transmitted from the aortic area or whether it represents a mitral insufficiency. If the aortic systolic murmur is moderately loud and the apical systolic murmur does not have the high pitch and blowing

SYSTOLIC MURMURS

quality of a mitral insufficiency murmur the murmur should usually be considered as having been transmitted from the aortic area. Since all the sounds may be faint at the base because of emphysema or a deep chest the murmur may be louder at the apex than at the base. Transmission into the neck occurs but is not marked possibly because the murmur is usually not very loud.

The second sound is of normal or increased loudness.

Factors that may play a part in the production of this murmur are

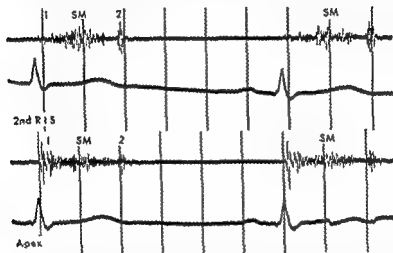

FIG. 23.—Basal systolic murmur associated with arteriosclerosis. This murmur (SM) is best heard in the second and first right intercostal spaces. It is often transmitted to the apex. It is usually not as long a murmur as that of aortic stenosis and reaches a peak earlier in systole.

arteriosclerotic roughening of the aorta and aortic valves and *relative aortic stenosis* resulting from dilation of the aorta (p. 61).

This murmur will not be confused with that of aortic stenosis when the latter is loud and harsh. When the murmurs are of moderate intensity the following factors help to distinguish the two:

1. The age group in general is different although calcific aortic stenosis often occurs in the same group.
2. The presence of a dilated aorta, hypertension, or arteriosclerosis favors the diagnosis of relative aortic stenosis. The presence of other murmurs (indicating aortic insufficiency or mitral stenosis) favors the diagnosis of organic aortic stenosis.
3. The second aortic sound is of normal or increased loudness in

patients with arteriosclerosis or hypertension and is often diminished or absent in patients with aortic stenosis

INNOCENT SYSTOLIC MURMURS

Innocent systolic murmurs are systolic murmurs not due to any recognizable heart pathology. As here used, however, the term innocent systolic murmurs refers to a clear cut group of murmurs with definite characteristics that permit their recognition. The term does not include murmurs that are clearly recognized as being produced in some valve or congenital defect but are innocuous (innocent) in that there is no other evidence of cardiac involvement. Nor is the term to be used as a catchall for murmurs of which the origin is unknown but which do not have the characteristics of the murmurs to be described.

Innocent systolic murmurs are also called *accidental murmurs* and *physiologic murmurs*. Unfortunately they are also often called *functional murmurs*. As previously noted (p. 63) the term functional is commonly used to describe murmurs that occur in diseased hearts but are not due to organic valvular involvement, e.g., functional pulmonary insufficiency in pulmonary hypertension. Because the term functional is ambiguous and often misleading, it is best not used at all. The innocent murmurs here described should not be called functional murmurs. When the murmur is produced at a valve because of myocardial rather than valvular involvement, the term *relative* is preferred to functional, e.g., relative mitral stenosis or relative mitral insufficiency. If the murmur does not fit any of the described murmurs and its cause is unknown, it is best labeled a murmur of unknown etiology.

The innocent systolic murmurs are the most common systolic murmurs heard in children, and their main importance is that they must be separated from those murmurs that indicate organic valvular pathology or congenital heart disease. Some studies of children demonstrate that as many as 50% may show at one time or another an innocent murmur. These murmurs may persist for years or disappear quickly. The exact mode of production of most of them is not known.

Innocent systolic murmurs tend to be short and rarely extend through entire systole (Fig. 24 B).

POINT OF MAXIMUM INTENSITY—Innocent systolic murmurs may be separated into two groups: (1) those of maximum intensity

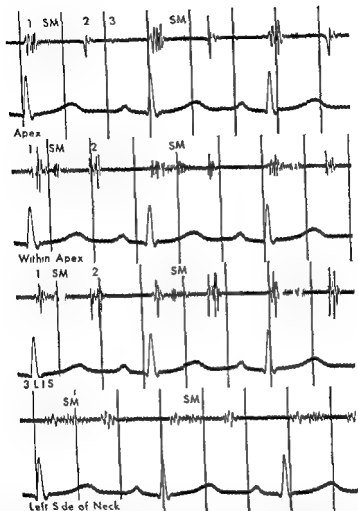

FIG. 4 A—Innocent systolic murmur. This murmur was of maximum intensity between the apex and the left border of the sternum although it can be noted that the intensity within the apex (second tracing) and in the third left intercostal space (third tracing) = similar and it would be difficult to say that the murmur was louder in one area than in the other. It was definitely not loudest at the apex (first tracing). Note the intensity in the left side of the neck (fourth tracing).

in the apico sternal region (the area from within the apex to the left sternal border) and (2) those of maximum intensity in the second left intercostal space. In the apico sternal group, localization of the exact point of maximum intensity may at times be difficult because the murmur may be of almost equal intensity over much of the apico sternal area (Fig 24 A). The point of maximum intensity will vary somewhat with the patient's position and is about an intercostal space lower when the patient sits up. *These murmurs are not of maximum intensity at the apex.*

AREA OF TRANSMISSION—A very interesting and important differentiating characteristic of the apico sternal murmurs is that these



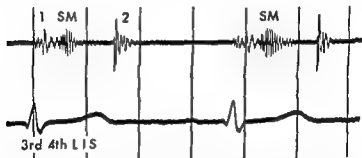

FIG 24 B—Innocent systolic murmur. Note the uniform vibrations that are characteristic of those innocent systolic murmurs that have a "vibratory" quality. Also note that the murmur is short and that it is mainly in the first half of systole.

murmurs considering their intensity are heard in a wide area from the point of maximum intensity. A murmur of moderate intensity and maximum in the third left intercostal space may be heard at the apex in the aortic area and usually into the neck. Many innocent systolic murmurs are especially well transmitted into the neck actually much better than most organic murmurs e.g. the murmur of patent ductus arteriosus. Because they may be heard at the apex they will be recorded as apical systolic murmurs if the precordium is not carefully investigated to determine the point of maximum intensity. These murmurs are almost always heard in the pulmonic area no matter where they may be most intense. This is not true of the systolic murmur of mitral insufficiency.

An innocent murmur that is of maximum intensity in the second left intercostal space tends to be localized and does not show the wide transmission of the apico sternal murmurs.

SYSTOLIC MURMURS

LOUDNESS—Some of the innocent murmurs may be quite loud in children. Exercise as it does for most murmurs increases the loudness of innocent murmurs and is of no value in differentiating them from other murmurs. Fever and tachycardia will increase the loudness of a murmur and often a murmur will be heard only when these conditions are present.

PITCH AND QUALITY—Innocent systolic murmurs are of medium pitch and are not usually harsh. They are *not* high pitched. The term vibratory has been used and is descriptive of the quality of many of the innocent systolic murmurs heard in the apico sternal region (Fig. 24 B). To realize the true quality of the murmur one must listen to it with a bell chest piece held lightly. With heavy pressure on the bell the murmur is usually greatly diminished but often some high pitched components remain which may resemble the murmur of mitral insufficiency. The diaphragm chest piece may also be misleading with regard to the quality of the murmur.

Most innocent murmurs of maximum intensity in the second left intercostal space and some murmurs of maximum intensity in the apico sternal region may be rough rather than vibratory.

POSITION OF THE PATIENT—Innocent systolic murmurs are usually best heard when the patient is lying down but may occasionally be heard better when the patient is sitting up. The murmur will often increase at the apex in the left lateral position in a manner suggesting the murmur of mitral insufficiency. However the murmur will usually be found to have also increased in intensity along the left border of the sternum and will be louder in that region than at the apex.

EFFECT OF RESPIRATION—Held expiration will increase these murmurs especially those that are loudest in the pulmonic area. There are few children in whom a faint systolic murmur will not be heard in the pulmonic area if the child expires forcibly and stops breathing for 15 or 20 seconds.

CHANGES IN THE HEART SOUNDS—With innocent systolic murmurs there are no changes in the heart sounds. The clear-cut presence of heart sound changes especially an abnormally split or accentuated second sound should therefore make one consider the possibility of a congenital heart murmur.

DIFFERENTIATION—The differentiation of these murmurs from the murmurs produced by rheumatic heart disease is usually easy and depends on the *point of maximum intensity*, *quality* and *transmission* which as has been indicated are quite different from those

of the murmurs described up to this point. In doubtful cases the presence of a clear cut diastolic murmur is helpful in deciding whether the murmur is innocent or organic. However innocent murmurs may occur in the presence of organic murmurs and can often be recognized as such. In some normal children after exercise the third heart sound at the apex may be prolonged and give the impression of a middiastolic murmur. If this sound is mistaken for a middiastolic murmur an innocent systolic murmur may be given more importance than it deserves.

The differentiation of innocent systolic murmurs and some systolic murmurs occurring in acyanotic congenital heart disease may present some problems.

1. An innocent systolic murmur of maximum intensity in the second left intercostal space may sound very much like the murmur of an atrial septal defect. Here the helpful differentiating point is the presence of a split second sound in atrial septal defects (Fig. 35).

2. An innocent systolic murmur of maximum intensity in the third or fourth left intercostal space may need to be differentiated from the murmur of a small ventricular septal defect. If the innocent murmur has a vibratory quality this is helpful. The point of maximum intensity of an innocent murmur is not as sharply localized as that of the murmur of a ventricular septal defect. An innocent murmur is more widely heard than a murmur of a ventricular septal defect of comparable intensity. Finally innocent systolic murmurs are much more common than ventricular septal defects; nevertheless differentiation may at times be impossible.

CARDIOPULMONARY MURMUR

The cardiopulmonary murmur is frequently mentioned in the literature but does not seem to occur commonly although it may be that it is so easily recognized that one soon learns to ignore it. Along the borders of the heart where the respiratory sounds can be heard along with the heart sounds the inspiratory sound will seem at times to be broken up and heard only during systole. It gives the impression of a faint high pitched murmur resembling the murmur of mitral insufficiency. This apparent murmur occurs only during inspiration or at least is much louder during inspiration. Having the patient hold his breath does away with the murmur and is the most important means of recognizing the murmur if there is any doubt. The heart action against the adjacent lung tissue may account for the production of this apparent murmur.

Diastolic Murmurs

THE DIASTOLIC MURMUR OF MITRAL STENOSIS

TIMING AND DURATION—The murmur of mitral stenosis is produced by the flow of blood into the ventricles during diastole and is most intense when the flow is greatest. Figure 25 A shows the ventricular volume curve in a normal heart. The greatest filling occurs during the phase of rapid inflow following the opening of the atrioventricular valves. By the time of the auricular contraction most of the ventricular filling has occurred and little is added by auricular contraction. If the mitral valve becomes mildly stenotic a murmur is heard during the phase of rapid inflow (Fig 25 B). If the heart rate is slow this murmur is at first short. Since the murmur occurs an appreciable time after the second sound it has been called a middiastolic murmur. A murmur may occur with auricular contraction at this stage especially at more rapid rates since auricular contraction now occurs before ventricular filling is complete. At slow rates only the middiastolic murmur may be present.

As the degree of stenosis increases the filling of the ventricle is slower and the murmur becomes longer. Since the ventricle is less likely to be filled by the time of auricular contraction the increased flow produced by auricular contraction produces a murmur (Fig 25 C). This murmur is called presystolic and to the ear is crescendo in character ending in the first sound. As the stenosis increases the middiastolic and presystolic components blend into one murmur which all too often is called presystolic when it is really middiastolic and presystolic (Fig 26). At rapid rates the two murmurs telescope so that the murmur is shorter and mainly presystolic.

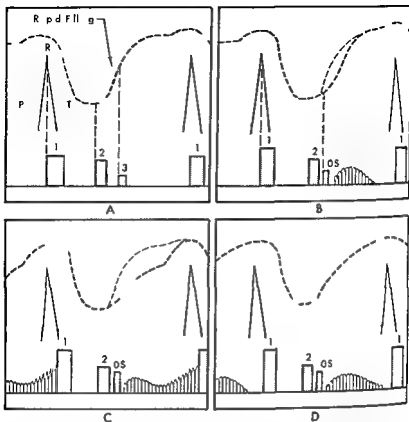

FIG. 25—Mitral stenosis—relation of ventricular filling to heart sounds and murmurs. Upper dashed line, ventricular volume. Middle curve, electrocardiogram. Lower line, heart sounds and murmurs.

A normal. The first heart sound usually begins near the peak of the R wave of the electrocardiogram. The second heart sound indicates the end of systole and usually occurs at the end of the T wave. The third heart sound occurs near the end of rapid ventricular filling. **B** early mitral stenosis. Because of changes in the mitral valve, the first heart sound is somewhat increased and a sound is produced when the mitral valve opens (OS). This opening snap occurs shortly after the second sound. Ventricular filling is slightly delayed, and a murmur is produced during the period of rapid ventricular filling. The fine dashed line indicates normal ventricular filling. Because the stenosis is mild, ventricular filling, although somewhat slowed, is adequate, and if the heart rate is slow, the ventricles are full by the time auricular contraction occurs. Auricular contraction adds little to the flow, and a presystolic murmur may not be present or may be very faint. **C** severe mitral stenosis. The first sound is accentuated and is delayed owing to the high pressure in the left auricle and the time necessary for the ventricle to build up a pressure equal to that in the auricle. Because of this delay in the first sound, systole is shortened. This is a characteristic auscultatory

In auricular fibrillation (Fig 25 *D*) only the middiastolic component is present. If however a loud snapping first sound occurs while the middiastolic murmur is fairly loud the impression the ear gets is one of a crescendo presystolic murmur.

It is important to repeat that the earliest murmur of mitral stenosis is nearly always a middiastolic murmur although occasionally only a presystolic murmur can be heard. However it is always dangerous to make the diagnosis of mitral stenosis on what appears to be a presystolic murmur alone since other sounds occurring at the time

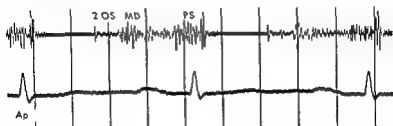

FIG 26—Diastolic murmur of mitral stenosis. The second sound is followed by a faint opening snap (*OS*). Diastole is long and the middiastolic murmur (*MD*) begins to fade before auricular contraction produces the presystolic (*PS*) murmur.

of the first sound can give the impression of a presystolic murmur e.g. an auricular sound or a split first sound.

MAXIMUM INTENSITY AND AREA OF TRANSMISSION—The murmur of mitral stenosis is of maximum intensity just within and above the apex (Fig 19). It is generally confined to a rather small area even when the murmur is quite loud in this area. It is heard at the base only if very loud and then not commonly. With enlargement of the right ventricle the left ventricle and auricle may be pushed laterally and posteriorly and the murmur in these cases will often be heard in the axillary or midaxillary line.

PITCH AND QUALITY—When faint or moderately loud the middiastolic murmur is low pitched and rumbling. As it becomes louder it becomes more harsh. Because the murmur is low pitched it is

tatory feature in severe mitral stenosis. The opening snap is loud. Because of the stenosis a murmur starts shortly after the opening of the mitral valve and persists throughout diastole. At the time of auricular contraction the ventricles are still not full and auricular contraction increases the flow producing a harsh presystolic murmur which ends with the accentuated first heart sound *D*. With the onset of auricular fibrillation the presystolic murmur produced by auricular contraction disappears.

best heard with the bell held very lightly on the skin in fact when the murmur is faint it will be heard only with the bell held lightly The use of the diaphragm chest piece or heavy pressure on the bell will completely obliterate a faint murmur that is clearly heard with the bell held lightly (Fig 2 B) Since even faint middiastolic murmurs are highly significant the skilled use of the bell is one of the important assets in auscultation As the murmur becomes louder it becomes more harsh and may be heard equally well with bell or diaphragm The presystolic murmur is more harsh than the middiastolic murmur and is heard almost equally well with the bell or diaphragm

POSITION OF THE PATIENT —The murmur is best heard when the patient is in the recumbent position even when the murmur is loud in this position it may not be heard at all in the upright position To listen to the patient only in the upright position therefore is to ignore one of the most important murmurs in cardiac auscultation The murmur is often better heard in the left lateral position but not always Nevertheless an examination for this murmur is incomplete unless the patient is turned into the left lateral position The murmur is usually increased for a few beats just as the patient is turned from recumbent to the left lateral position or from the left lateral to the recumbent and it is therefore important to listen while turning the patient

EFFECT OF RESPIRATION —The murmur is either unchanged by respiration or somewhat diminished on inspiration

CHANGES IN HEART SOUNDS —Mitral stenosis is usually associated with an accentuated first heart sound When the first sound is loud there is usually an opening snap of the mitral valve (p 49) If the valve and chordae tendineae are markedly fibrosed and the cusps are immobile the first sound is diminished in loudness and usually there is no opening snap of the mitral valve The second heart sound may be accentuated in the pulmonic area but this accentuation is due to an increase in pulmonary artery pressure and is a late change The presence or absence of an accentuated pulmonic second sound gives information regarding pulmonary artery pressure and not regarding the presence or absence of mitral stenosis The frequent occurrence of an opening snap of the mitral valve accounts for the common impression that the second heart sound is abnormally split in mitral stenosis The splitting is usually of normal degree

A third heart sound at the apex is rarely heard if there is a significant degree of mitral stenosis. The production of a third sound depends in part on rapid ventricular filling. This cannot occur with tight mitral stenosis. The presence of a third heart sound at the apex therefore accentuates the importance of a systolic murmur and indicates that the insufficiency is the predominant lesion. A right sided triple rhythm may occur in mitral stenosis with right ventricular failure, however this third sound will not usually be mistaken for that heard in mitral insufficiency. Since an opening snap of the mitral valve can occur in the presence of mild mitral stenosis it may occasionally be heard in the presence of mild stenosis with fairly marked mitral insufficiency and a third heart sound.

EFFECT OF EXERCISE — Since exercise increases the cardiac output and the speed of blood flow it will increase the intensity of the murmur of mitral stenosis or will bring out a murmur not evident when the patient is at rest. Since even a faint murmur brought on by exercise is significant it is important if there is any suspicion of mitral stenosis that the patient be exercised.

RELATION OF INTENSITY OF MURMUR TO SEVERITY OF LESION — To make any correlation the following factors must be considered.

- 1 The general intensity of all the sounds and murmurs must be compared since a heavy chest wall or emphysema may dampen a loud murmur. In marked emphysema a significant mitral stenosis may be present with a very faint murmur which because of the voluminous lungs is heard much closer to the sternum than normally.

- 2 The cardiac output mainly as judged by heart rate must be considered. The increase in heart rate that occurs with excitement, exercise, thyrotoxicosis and fever is associated with a marked increase in intensity of the murmur. A decrease in output such as occurs in decompensation may make the murmur much less evident or may make it disappear. The murmur is less evident at rest and in myxedema. For comparison of the murmur on different occasions it is best to use the intensity at rest.

- 3 When an enlarged right ventricle pushes the left auricle and left ventricle laterally and posteriorly the murmur is heard faintly in the midaxillary line and may be completely overlooked.

- 4 When a stenosis becomes very marked the stream producing the murmur may be small and the murmur actually less evident.

- 5 The murmur produced by a given degree of mitral stenosis will

be increased by a significant degree of mitral insufficiency. A significant degree of mitral insufficiency implies of course that the stenosis is not marked. In mitral insufficiency the flow through the mitral valves is increased since there must be enough flow during each diastole to make up for what is to be regurgitated on the next beat. There is also an increase in the size of the left ventricle in mitral insufficiency which would make the stenosis relatively greater. In the presence therefore of mitral insufficiency a murmur of mitral stenosis is increased out of proportion to the degree of stenosis.

In spite of the many factors influencing the relation between the intensity of the murmur and the degree of mitral stenosis there is usually a rough correlation.

The duration of the murmur should be given as much attention as the intensity since it is closely correlated with the degree of stenosis and may be subject to fewer modifying factors.

DIFFERENTIATION —The murmur of mitral stenosis can be separated from the early diastolic murmurs of aortic and pulmonary insufficiency with no difficulty. The main problem is differentiating it from the murmurs of tricuspid stenosis and of relative mitral stenosis. These will be discussed below.

EFFECT OF MITRAL COMMISSUROTOMY —See page 146

THE DIASTOLIC MURMUR OF TRICUSPID STENOSIS

The diastolic murmur of tricuspid stenosis usually has the same timing and much the same pitch and quality as that of mitral stenosis occasionally however the murmur seems higher pitched and earlier in diastole and may somewhat resemble the early diastolic murmur of aortic and pulmonary insufficiency. The murmur is best heard in the recumbent position with the bell chest piece. The first sound is less commonly accentuated than in mitral stenosis.

Tricuspid stenosis practically always occurs in association with mitral valvular lesions which may overshadow it. However the presence of a tricuspid stenosis can usually be recognized even in the presence of a mitral stenosis by the characteristic location of the murmur and its reaction to respiration. The murmur is best heard just to the left of the lower end of the sternum and in the fourth left intercostal space near the sternum. It is usually fairly well localized and does not extend far to the left even when loud and when the right side of the heart is quite enlarged. If the murmurs of mitral stenosis and tricuspid stenosis are both present two arcs of maxi-

mum intensity can often be determined one close to the sternum and the other at the apex. With cardiac enlargement both areas may be shifted somewhat to the left.

Like the murmur of tricuspid insufficiency the murmur of tricuspid stenosis is markedly increased in loudness with inspiration. It may be several times as loud in inspiration as in expiration and may be heard only in inspiration. The murmur of mitral stenosis will be essentially unchanged or slightly decreased on inspiration. Tricuspid insufficiency will increase the loudness of the murmur of a mild tricuspid stenosis. This effect results from the increased

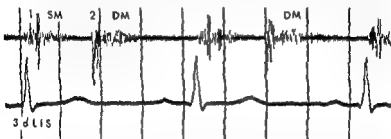

FIG 27 —Diastolic murmur of aortic insufficiency. The high pitched diastolic murmur (*DM*) starts with the second sound. It is loudest early in diastole and in this case is heard throughout diastole in diminishing intensity. A moderately loud medium pitched systolic murmur (*SM*) is present in this patient. The second sound is normal or slightly accentuated.

flow through the tricuspid valve during diastole and the relative stenosis produced by the dilation of the right ventricle. A stretching and distortion of the valve has also been suggested. With marked tricuspid insufficiency a diastolic murmur can occur even in the absence of stenosis. Since some tricuspid insufficiency is nearly always associated with tricuspid stenosis, caution must be exercised in estimating the degree of tricuspid stenosis from the loudness of the diastolic murmur.

A palpable shock in the jugular vein synchronous with the pre-systolic portion of the murmur may if present be a valuable confirmatory sign.

THE DIASTOLIC MURMUR OF AORTIC INSUFFICIENCY

TIMING AND DURATION —The maximum intensity of the diastolic murmur of aortic insufficiency occurs immediately after the second sound as the pressure in the aorta falls and the ventricles fill. The murmur decreases in intensity (Fig 27). Since it is loudest in early

Standard for Sounds at Apex

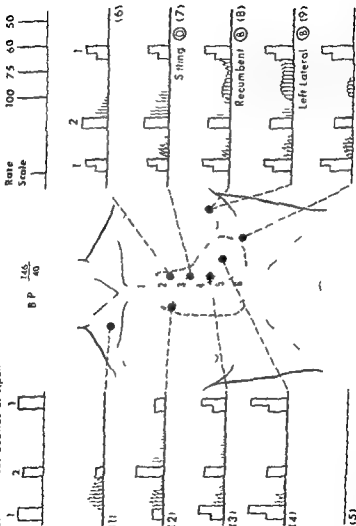

FIG 28.—Severe aortic insufficiency. A mild mitral stenosis or an Austin Flint murmur is also present. The numbers in parentheses refer to the lines on the chart. The following features are present:

- a) A high pitched diastolic murmur starting with the second sound and diminishing in intensity is the characteristic finding. The murmur is loudest in the third left intercostal space (7) and is usually well heard in the fourth left intercostal space (3). When loud it is heard to a lesser degree in other areas of the precordium. It is occasionally loudest in the second right intercostal space.
- b) When the heart is very large the early diastolic murmur is often well heard in the anterior axillary line above the apex (8) (9). It is often of greater intensity in this area than it is in any other area except the third left intercostal space.
- c) At the apex and laterally from the apex a rumbling middiastolic murmur and a presystolic murmur are present (8) (9) (10). This middiastolic and presystolic murmur may represent a mild degree of organic mitral stenosis or it may be an Austin Flint murmur. If the cardiac lesion is due to rheumatic fever one must assume that the middiastolic murmur is probably due to mitral valve involvement.
- d) A rough systolic murmur is usually present in the second right intercostal space (2). This may occur even in the absence of aortic stenosis and may be due in part to roughening of the aortic valves and in part to a relative aortic stenosis produced by some aortic dilation and by the marked increase in flow through the aortic valve.
- e) Although the heart sounds are often unchanged a split first sound with a second component louder than the first component is often present.

diastole it is considered an early diastolic murmur even though it may last throughout diastole. Phonocardiograms occasionally show that the murmur has a short period of crescendo and then becomes decrescendo; the ear can occasionally distinguish this sequence but essentially the murmur can be considered decrescendo. The murmur may be very short or may last throughout diastole.

PITCH AND QUALITY—The murmur is high pitched and blowing and usually remains so even when loud. When aortic insufficiency is very severe the murmur may be harsh and surprisingly short for the degree of insufficiency. A loud high pitched musical murmur may occur when the insufficiency is associated with a retroverted cusp.

Since the murmur is high pitched the diaphragm chest piece is essential when the murmur is faint. The room must be quiet and attention must be directed at early diastole. A normal or accentuated second sound may mask a faint murmur unless the latter is carefully sought.

POINT OF MAXIMUM INTENSITY—This is usually in the third left intercostal space next to the sternum and when the murmur is faint it may be heard only in this area (Fig. 19). When the aorta is dilated the murmur may be loudest in the second right intercostal space. When the murmur is loud and has its point of maximum intensity to the right of the sternum the diagnosis of a dissecting aneurysm or an aneurysm of the sinus of Valsalva should be considered. Occasionally when all sounds are faint at the base the murmur may be most intense to the left of the lower end of the sternum or at the apex.

AREA OF TRANSMISSION—When the murmur is loud it may be heard over most of the precordium. In some cases when the left ventricle is quite enlarged the murmur may be loudest along the left border of the sternum but is also very well heard in an area above the apex in the anterior axillary region (Fig. 28). Between these two areas the murmur may not be heard at all or may be only faintly heard. With transmission the murmur loses some of its characteristic high pitch but is not difficult to recognize because of its timing.

When the aortic insufficiency is marked and associated with a moderately loud systolic murmur of aortic stenosis an unusual auscultatory phenomenon may occasionally be heard in the left anterior axillary region. In this area the transmitted systolic and early dias-

tolic murmurs combine with an apical middiastolic murmur due to relative mitral stenosis (p 98) to give the impression of a continuous murmur similar to that heard in arteriovenous fistulae. The lowered pitch of the early diastolic murmur resulting from transmission favors this impression.

POSITION OF THE PATIENT—Older patients should be sitting up and leaning forward with respiration held on expiration. In younger patients the murmur is often as well or better heard in the recumbent position.

CHANGES IN HEART SOUND—The aortic second sound is frequently increased in aortic insufficiency (pp 43-44). With syphilitic involvement of the aorta the second sound may also have a resonant or tympanitic quality. If there is an associated aortic stenosis the aortic second sound may be diminished.

RELATION OF INTENSITY OF MURMUR TO SEVERITY OF LESION—When the insufficiency is mild a faint murmur may be the only evidence of the lesion. When a lesion is severe enough to produce peripheral signs of aortic insufficiency the murmur is usually more intense and prolonged. On occasion marked peripheral evidence of insufficiency may be associated with a very short, harsh murmur.

OCCURRENCE—The diastolic murmur of aortic insufficiency is most commonly heard in association with rheumatic heart disease. Syphilitic aortic insufficiency is becoming less frequent. Faint murmurs are heard sometimes in hypertension and less commonly in arteriosclerotic heart disease. The sudden appearance of this murmur in a patient with hypertension should make one think of a dissecting aneurysm. Aortic insufficiency occurs with some congenital heart defects, especially in association with a bicuspid aortic valve. A loud, high pitched musical murmur associated with a retroverted cusp or possibly a ruptured cusp occurs primarily in syphilitic aortitis but is also heard occasionally in rheumatic aortic insufficiency or bacterial endocarditis and rarely in arteriosclerosis. This loud musical murmur may persist for years or gradually be replaced by the usual murmur of aortic insufficiency.

APICAL DIASTOLIC MURMURS NOT ASSOCIATED WITH ORGANIC MITRAL STENOSIS

Murmurs resembling the murmur of mitral stenosis in quality and timing occur in a number of conditions in which an organic mitral stenosis is not present. In general one or both of two con-

ditions are present when these murmurs are found : an increase in the size of the left ventricle or an increased flow of blood through the mitral valve. A normal mitral valve may be relatively stenotic if there is a markedly enlarged left ventricle. An increased flow through the mitral valve occurs in such conditions as patent ductus arteriosus, ventricular septal defect, and mitral insufficiency. Poor tone of the muscle of the left ventricle may at times play a part, e. g. in rheumatic carditis.

A similar murmur may be heard in relative tricuspid stenosis when the same factors are present.

The murmur is most often seen in children, and this is probably due in part to the fact that blood flow through the mitral valve in children seems more likely to produce sound. Phonocardiograms in normal children may show a few vibrations during diastole in association with a third heart sound.

The *timing* of the murmur is similar to that of the murmur of mitral stenosis. Since the mitral valve is widely opened, most of the ventricular filling is completed before auricular contraction, so that auricular contraction may produce no murmur. A presystolic murmur will therefore usually not be present if the heart rate is slow. When the rate is rapid, auricular contraction is superimposed in part on rapid ventricular filling, and a presystolic murmur is heard (Fig. 35). Since similar murmurs may be produced at both the mitral and the tricuspid valve, these murmurs are heard over a fairly wide area. The point of maximum intensity is commonly just medial to the apex and between the apex and sternum. Judged on the basis of intensity, these murmurs may be more widely heard than the murmurs of mitral stenosis, possibly because of the larger size of the ventricles.

The middiastolic murmurs are low pitched, with a rumbling quality, and are best heard with the bell chest piece in the recumbent or left lateral position. When produced at the tricuspid valve, they may be louder with inspiration.

OCURRENCE AND DIFFERENTIATION

1. **AORTIC INSUFFICIENCY**—Since Austin Flint in 1862 described a diastolic murmur at the apex in patients with aortic regurgitation, there has been much difference of opinion as to the cause of this phenomenon, its frequency, and the exact nature of what is heard. Considered unusual by some, it has been heard frequently

by others the murmur has been described as presystolic middiastolic or both middiastolic and presystolic the murmur has even been considered an auditory illusion Whatever the background may be not infrequently in patients with aortic insufficiency and no mitral involvement a diastolic murmur which to the ear is indistinguishable from that of mitral stenosis is heard at the apex (Fig 28) There may be a rumbling middiastolic component a presystolic component or both

Much of the controversy regarding the occurrence of an Austin Flint murmur has resulted from the fact that the presence of a mid diastolic or presystolic murmur may be simulated by changes in the heart sounds the presence of extra sounds and changes in the early diastolic murmur that occur on transmission to the apex Accentuated third heart sounds auricular contraction sounds and split first heart sounds might be mistaken for a rumbling middiastolic murmur and presystolic murmur but in most instances do not give the characteristic sound of the murmur of mitral stenosis The early diastolic murmur of aortic insufficiency in transmission to the apex may become lower pitched If careful attention is not paid to timing the murmur may be considered middiastolic especially if the heart rate is somewhat rapid

The apical murmur has been considered to be the murmur of relative mitral stenosis resulting from the enlargement of the left ventricle It has however been reported in hearts showing very little enlargement The rather commonly seen presystolic component is also somewhat unusual in relative mitral stenosis The hypothesis has been advanced that the anterior cusp of the mitral valve may be partially closed by the regurgitant aortic stream with production of a functional stenosis Another cause may be turbulence produced by the striking together of the mitral inflow stream and the aortic regurgitant stream

Differentiation depends on the history and findings of syphilitic aortitis on one hand and of rheumatic fever on the other If the patient has had a clear-cut episode of rheumatic fever the murmur should be considered as resulting from mitral stenosis An accentuated first heart sound is more likely to occur with true mitral stenosis An opening snap of the mitral valve is helpful if present

■ ACUTE RHEUMATIC CARDITIS—A middiastolic rumbling murmur will not infrequently be heard in children in their first attack of rheumatic carditis Cardiac enlargement is always present

and mitral insufficiency is usually present. Since mitral stenosis takes years to develop the occurrence of a middiastolic murmur during the early phases of rheumatic fever would indicate that it was not due to organic mitral stenosis. In a child with a large heart and active carditis the diagnosis of organic mitral stenosis should not be made on a middiastolic murmur alone. A presystolic component is unusual even when the middiastolic component is loud. These murmurs disappear as the inflammation subsides and the heart decreases in size.

The differentiation of an organic mitral stenosis and a relative mitral stenosis during an episode of acute rheumatic carditis is often complicated by the fact that it is difficult to be sure whether the attack being witnessed is the first attack or whether there has been scarring of the valves from previous attacks.

3 CONGENITAL HEART DISEASE—Apical diastolic murmurs can occur in several forms of congenital heart disease. Their occurrence in patent ductus arteriosus and ventricular septal defects causes no difficulty in diagnosis if it is realized that these murmurs may be part of the picture. The other characteristic findings usually make the diagnosis apparent. The murmur probably results from the increased flow through the mitral valve and the enlargement of the left ventricle.

Since atrial septal defects do not have a very characteristic murmur it is important to recognize that apical diastolic murmurs can occur in this condition otherwise the diagnosis of organic mitral stenosis may be made. In most patients considered to have Lutembacher's syndrome (atrial septal defect and organic mitral stenosis) the condition has probably been misdiagnosed on this basis. The murmur probably results from the increased flow through the tricuspid valve and from the increase in the size of the right ventricle. In atrial septal defects the murmur is heard along the left border of the sternum and out toward the apex and consists mainly of a middiastolic component but may at more rapid rates have both middiastolic and presystolic components (Fig. 35). Differentiation from mitral stenosis on the basis of auscultation depends on the following: (1) a pulmonic systolic murmur and a widely split second sound are usually present; (2) the diastolic murmur is better heard between the apex and the lower end of the sternum or along the left border of the sternum; (3) no opening snap is present; and (4) the first sound is usually not as loud as in mitral stenosis.

4 INACTIVE RHEUMATIC HEART DISEASE WITH MARKED MITRAL INSUFFICIENCY—A patient with marked mitral insufficiency and a large left ventricle may have a middiastolic murmur in the absence of any mitral stenosis (Fig 29). Patients with marked insufficiency and very mild stenosis may have a middiastolic murmur out of all proportion to the degree of the lesion. This is especially true in children. The murmur results from the increased flow

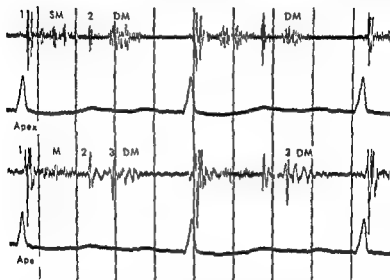

FIG 29—Middiastolic murmur in patient with mitral insufficiency. Upper tracing: The first sound is followed by a systolic murmur (SM). The second sound is of normal intensity. A moderately loud middiastolic murmur (DM) is present. Lower tracing: In a slightly different area at the apex and with a different method of recording, it is evident that there is a loud third sound (3) followed by a diastolic rumble (DM).

through the mitral valve and the enlargement of the left ventricle. It may be distinguished from the murmur of organic mitral stenosis on the following bases:

- The presence of a marked mitral insufficiency, especially with a systolic expansion of the left auricle, indicates that there can not be any important degree of mitral stenosis.
- The murmur at slower rates is nearly always limited to mid diastole, even when the murmur is loud and the rhythm regular. A presystolic component may occur at rapid rates.
- The first sound is not accentuated.

d) An opening snap of the mitral valve is rarely present. It is sometimes heard in the presence of a moderate mitral insufficiency associated with moderate stenosis.

e) A third heart sound is often present (Fig. 29). It may be mistaken for the second heart sound or may be masked by the middiastolic murmur.

f) In the presence of a large left ventricle the diagnosis of a significant mitral stenosis must be made with hesitancy even in the presence of a middiastolic murmur.

5 LEFT VENTRICULAR ENLARGEMENT — Middiastolic murmurs are occasionally heard in conditions showing only marked left ventricular enlargement. The cause of the enlargement may be hypertension, coronary artery disease, or acute myocarditis other than rheumatic. Differentiation is usually not difficult since the murmur is not especially marked and the condition producing the cardiac enlargement evident. In cardiac enlargement associated with severe anemia a middiastolic murmur may be heard. The increased blood flow associated with the anemia is probably an additional factor in this condition.

THE DIASTOLIC MURMUR OF PULMONARY INSUFFICIENCY (Graham Steell Murmur)

This murmur has the same timing, pitch, and quality as the murmur of aortic insufficiency. The *point of maximum intensity* is in the second or third left intercostal space. *Transmission* is down the left border of the sternum, but the murmur is not transmitted far unless quite loud. Because this murmur is high pitched, the *diaphragm* chest piece is preferred. Since the pulmonic second sound is accentuated, masking occurs. It is therefore important to direct attention to the period immediately after the second sound. Because pulmonary hypertension is present, the second heart sound is usually accentuated. What appears to be an accentuated first sound or an early systolic sound may occur (p. 38).

Pulmonary insufficiency is occasionally due to rheumatic fever, congenital deformity, or an aneurysm, but is most commonly associated with pulmonary hypertension and/or dilation of the pulmonary ring. Any condition producing pulmonary hypertension may be associated with this murmur: mitral stenosis, left heart failure, idiopathic or primary pulmonary hypertension, pulmonary

hypertension secondary to lung changes such as emphysema and pulmonary hypertension associated with congenital heart diseases

This murmur may be a valuable clue to the patient's clinical condition. In patients with pulmonary hypertension associated with lung changes, marked variations in the degree of hypertension occur and depend on the status of the lungs. In such patients a Graham Steell murmur may come and go depending on the degree of pulmonary hypertension.

Differentiation of the murmur of pulmonic insufficiency from that of aortic insufficiency presents difficulties when the peripheral vascular signs of aortic insufficiency are not clear-cut. The following factors may help.

1 If other evidence of rheumatic heart disease is present, it is best to assume that the murmur is that of mild aortic insufficiency unless the evidence in favor of pulmonary hypertension is strong.

2 The presence of a systolic murmur of aortic stenosis should usually be considered as evidence that the murmur is due to aortic insufficiency.

3 If a loud pulmonic second sound is present and there is no evidence of rheumatic heart disease, the murmur may be considered due to pulmonary insufficiency.

4 A loud murmur with no peripheral evidence of aortic insufficiency favors the diagnosis of pulmonary insufficiency.

5 Wide transmission favors aortic insufficiency. The murmur of pulmonary insufficiency is rarely heard in the second right intercostal space.

6 In some patients with pulmonary insufficiency the murmur is louder in inspiration than in expiration. This respiratory effect is usually not evident and when present it is not as evident as it is in the case of tricuspid murmurs. The murmur of aortic insufficiency is usually louder in expiration.

7 If the insufficiency is of significant degree, fluoroscopy may help by indicating whether it is the aorta or pulmonary artery that shows evidence of increased pulsation. A large pulmonary artery favors pulmonary insufficiency.

CHAPTER 9

Pericardial Friction Rub, Venous Hum, Extracardiac Auscultation

PERICARDIAL FRICTION RUB

THE PERICARDIAL FRICTION RUB is produced by the rubbing on each other of the parietal and visceral surfaces of the roughened pericardium. The sound is usually both systolic and diastolic with a to-and-fro character but the systolic component predominates and sometimes the sound is heard only during systole. A pericardial friction rub with a clearly recognizable presystolic component is commonly heard postoperatively in patients who have had a mitral commissurotomy and is probably produced by auricular contraction. The sound often resembles that produced by squeaky saddle leather and may be described as scratching, grating or rasping at times it may be musical. The rub seems closer to the ear than the heart sounds especially if some pressure is applied to the chest piece. It may be so loud that it masks all other cardiac sounds. Occasionally a rub may so closely resemble a murmur that it is difficult to be sure whether a pericardial rub or a murmur is present. Continued observation over several days is usually decisive.

The rub is most commonly heard between the apex and the sternum but may be very widespread. It is usually fairly well localized and persists only for a day or two in cases of myocardial infarction. It is much more widespread and may last longer in idiopathic pericarditis and often in rheumatic pericarditis. It is heard postoperatively in most cases of cardiac surgery and is loudest in the third or fourth left intercostal space.

A characteristic feature of the pericardial rub is its variability. The intensity or even the presence of the rub may vary from moment to moment. It is markedly influenced by position and may be more evident with the patient in the upright position. When looking for a pericardial rub one should check the patient in many dif-

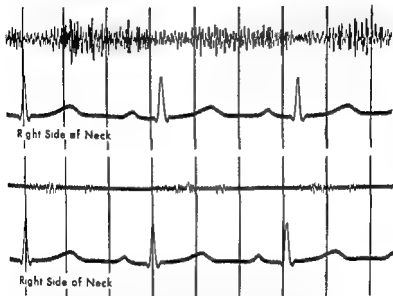

FIG 30—Venous hum. This illustrates the same case for which an innocent systolic murmur was shown (Fig 24 A). In an attempt to get a tracing from the right side of the neck the patient was instructed to turn her head to the left. She did this and raised her chin immediately the loud hum was heard (upper tracing). Note that the hum is loudest during diastole. Also note the similarity to the tracing of a murmur of patent ductus (Fig 31). The lower tracing was obtained by placing the finger over the jugular vein above the microphone. Nothing else was changed. The hum disappeared leaving only a systolic murmur. The innocent systolic murmur was somewhat less intense than it was in the left side of the neck (Fig 24 A).

ferent positions. The intensity of the rub may vary with respiration. Often pressure with the stethoscope on the chest wall will increase the rub or make the rub more evident by decreasing the intensity of the heart sounds.

VENOUS HUM

The venous hum is a continuous low pitched hum heard in the neck and upper part of the chest in many children and in some

adults (Fig 30) The point of maximum intensity is usually just above the clavicle in the angle between the insertion of the sternocleidomastoid muscle and the clavicle However it is also heard at the base of the heart and rarely may be heard far down the sternum The hum is heard on both the right and the left side but is more common on the right It is better heard with the patient sitting up than with the patient lying down and is accentuated on the right by having the patient turn the head to the left and lift the chin It is louder in diastole Normal respiration may not affect the intensity or may increase it during inspiration

The hum is produced by turbulence in the blood flow in the internal jugular vein possibly where it enters the innominate vein It can therefore be stopped by placing a finger on the internal jugular vein in the neck between the trachea and the sternocleidomastoid muscle at about the level of the thyroid cartilage

The incidence of the hum is increased in conditions associated with increased blood flow e.g. thyrotoxicosis and anemia

When the hum is well heard at the base of the heart it must be differentiated from the murmur of patent ductus arteriosus The main point in differentiation is to remember the possibility of a venous hum since it is easily recognized if considered and can be stopped by neck pressure

EXTRACARDIAC AUSCULTATION

Auscultation of arteries and veins outside of the thorax may yield helpful information The venous hum that is heard in the neck and may be heard in the precordium has already been described In patients with thyrotoxicosis a continuous bruit may sometimes be heard over the thyroid gland because of a marked increase in vascularity of the gland In some patients with cirrhosis of the liver and portal hypertension a continuous high pitched hum may be heard near the xiphoid and in the epigastric region This venous hum results from the formation of anastomoses between the portal and systemic circulations especially those involving the paraumbilical veins A venous hum may rarely be heard over an enlarged spleen

The continuous murmur heard in a patient with patent ductus arteriosus is the prototype for the murmur heard wherever an arteriovenous fistula or aneurysm exists A continuous murmur with a systolic accentuation and a palpable thrill will occur at the site of the lesion

Normally no murmurs are heard over the arteries. However, on compression of a larger artery a murmur can be elicited that is synchronous with the pulse wave. The murmur is produced by turbulent blood flow at the point of compression. In aortic insufficiency and conditions characterized by large pulse pressure and increased blood flow the murmur produced by compression is louder and often both a systolic and a diastolic murmur can be heard. This double murmur has been called the sign of Duroziez. It is heard in aortic insufficiency and thyrotoxicosis and occasionally in hypertension and in fevers. A pistol shot sound over the femoral and larger arteries may be present in aortic insufficiency. This sound is loud and short and is produced by the sudden and marked expansion of the almost collapsed artery.

CHAPTER 10

Arrhythmias

THE ARRHYTHMIAS ARE NOT covered in this book. Recognition of arrhythmias on auscultation depends primarily on knowledge of the characteristics of the various arrhythmias. In the differential diagnosis of these, auscultation serves merely to give information about rate and timing, both usually easily determined and not depending on special auscultatory skill. The special aid that auscultation can give to the detection of arrhythmias has already been noted (pp 31-35). Most important is the pathognomonic variation in the intensity of the first heart sound that occurs in complete heart block. A similar variation in the first heart sound in paroxysmal ventricular tachycardia may at times help separate this tachycardia from other forms of tachycardia.

The first sounds of ventricular premature contractions may be more clearly split than those of sinus produced contractions. They are not, however, always split. Auricular premature contractions do not show increased splitting over the regular sinus beats. The first sound of both auricular and ventricular premature beats is often more intense than that of normal beats.

CHAPTER 11

Congenital Heart Disease

THE DISCOVERY OF A cardiac murmur is usually the event that directs attention to the presence of acyanotic congenital heart disease. In many acyanotic patients a single defect is present which produces auscultatory findings so characteristic as to be diagnostic. In cyanotic patients however several defects are usually present and the auscultatory findings show variations depending on the combination of septal, arterial and valvular lesions.

Special attention to the character of the second sound yields valuable information. Because the deformities are often associated with displacement of the large vessels coming from the heart one cannot judge from location whether a single second sound is coming from the aorta or from the pulmonary artery. Careful attention however to the pureness or degree of splitting of the sound will give a valuable clue to whether one or both vessels are present. The intensity of the second sound furnishes information on the pressure in the vessels. In very small children with rapid heart rates splitting of the second sound is difficult to determine.

A systolic murmur that disappears within a week or two may normally be present at birth. Persistence of a significant murmur usually indicates some congenital malformation.

PATENT DUCTUS ARTERIOSUS

The characteristic murmur of patent ductus arteriosus is a continuous murmur with systolic accentuation (Fig. 31). The murmur starts with the first sound, increases in intensity to the second sound and then decreases in intensity during diastole, reaching a

minimum at the time of the next first sound. Many of the murmurs are not actually continuous in that they start a little after the first sound and fade away somewhat before the beginning of the next first sound. A thrill can usually be felt when the murmur is loud. The intensity of the murmur is increased by exercise. Occasionally in an adult at rest the murmur may be so short that it appears to be entirely systolic; on exercise a typical continuous murmur develops. The intensity of the murmur shows only a rough correlation with the size of the lesion.

The characteristic continuous murmur may be present during the first year of life. Commonly, however, only a systolic mur

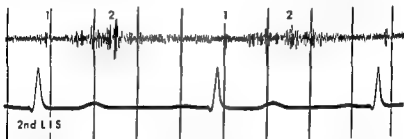

FIG. 31.—Murmur of patent ductus arteriosus. This is a continuous murmur which reaches its peak at about the time of the second heart sound and often masks the second heart sound even though the latter may be accentuated. It diminishes during diastole.

mur can be recognized during the first 6 to 18 months; then a continuous murmur becomes evident. Some investigators have recently indicated that the presence of only a systolic murmur even during the first year or two of life is indicative of the presence of pulmonary hypertension or cardiac failure. This view is not acceptable to those who have followed children for a number of years; have heard a systolic murmur change into a typical continuous murmur and have later had the child operated on for an uncomplicated patent ductus. It is true that an infant in cardiac failure because of a large patent ductus will often have only a faint systolic murmur.

The point of maximum intensity of the murmur is almost always in the second left intercostal space next to the sternum; occasionally it may be in the first left intercostal space. When the murmur is faint it may be limited to this area; with increased intensity the systolic component is much better transmitted than the diastolic component and can be heard along the left border of the sternum.

and occasionally at the apex (Fig 32) When the murmur is loud anteriorly the systolic component may be heard in the interscapular region especially in children Transmission to the neck is not especially good

When the murmur is faint it is medium pitched and rumbling as it becomes louder it becomes more harsh The murmur has the same quality during systole and diastole and because of its harshness and its varying intensity during the cardiac cycle it has been described as a machinery type murmur—a very descriptive term The murmur is well heard with either the bell or the diaphragm

Since the murmur is most intense at the time of the second sound this sound is often somewhat masked and may not be obvious even when accentuated The first sound is unchanged

Apical diastolic murmurs similar to those heard in mitral stenosis are frequently heard in children with patent ductus arteriosus The murmur is usually middiastolic but occasionally at rapid rates a presystolic component may be present The occurrence of such a murmur is evidence of a marked shunt The factors in the production of these murmurs have been discussed (p 98) The murmurs disappear with repair of the ductus

Some patients with patent ductus arteriosus develop marked pulmonary hypertension This may occur at any age The pulmonary hypertension first decreases the flow through the duct during diastole the diastolic component of the murmur disappears and only the systolic component remains (Fig 33) With further increase in pulmonary pressure the murmur may disappear or become insignificant Some of these patients will develop the early diastolic murmur of pulmonary insufficiency The pulmonic second sound is accentuated An ejection sound or early systolic sound at times may be heard in the pulmonic area The murmur of tricuspid insufficiency is commonly present A middiastolic murmur previously present becomes less evident or disappears

Following the successful closure of a patent ductus arteriosus the continuous murmur always disappears and often no murmur at all remains Occasionally a systolic murmur in the pulmonary region may persist even this murmur may disappear over a period of months or years

DIFFERENTIATION—1 When the murmur of a patent ductus arteriosus in an infant is entirely systolic it is often difficult or impossible to separate it from the murmur of a ventricular septal defect

Standard for Sounds at Apex

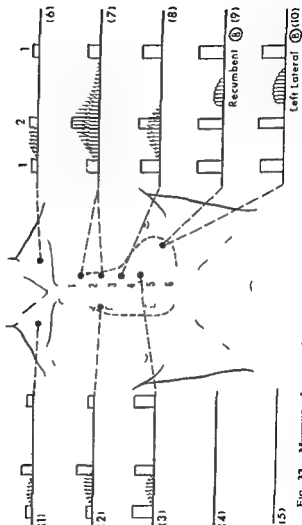

FIG 37—Murmur of patent ductus arteriosus. The figures in parentheses refer to the lines in the chart. The following features are shown:
a) Murmur is usually of maximum intensity in the first or second left intercostal space (7)

- b) The murmur is rather harsh. It starts with the first sound and reaches a maximum at the time of the second sound and then diminishes during diastole.
- c) If the murmur is loud the systolic component may be transmitted down along the left border of the sternum (8) and somewhat into the neck (6) and right side of the sternum (2). The murmur is not especially well transmitted to the neck.
- d) An apical mid-diastolic murmur that is low pitched and rumbling is often present at the apex (9) (10) if there is a large shunt. This is best heard with the bell and when the patient is in the recumbent or left lateral position.

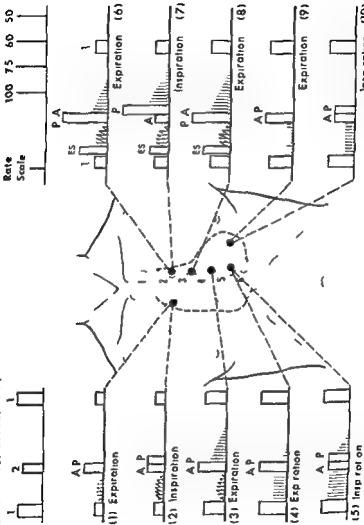

FIG 33—Patent ductus arteriosus with pulmonary hypertension. The following features are shown

a) The continuous murmur previously present disappears and a rough systolic murmur may

be heard along the left border of the sternum. Sometimes no murmur at all is present.

b) The pulmonary second sound is markedly accentuated (6) (7) and because the splitting may be much louder than the aortic second sound splitting is not too evident. The pulmonary second sound is not heard in the lower part of the sternum (4) (5) where the pulmonary second sound is not heard as it is in the second and third left intercostal spaces. The degree of splitting may be decreased.

c) Usually pulmonary insufficiency develops with the production of a high pitched early diastolic murmur heard along the left border of the sternum (6) (7) (8).

d) A tricuspid insufficiency often develops. This is recognized by a high pitched systolic murmur of maximum intensity at the lower end of the sternum. This murmur is louder in inspiration (5) than in expiration (4).

e) Frequently an early systolic sound (ES) is heard in the second and third left intercostal spaces. This is of clicking quality and louder in expiration (6) than in inspiration (7).

The heart is small and the difference in point of maximum intensity is not great enough to be of importance

2 A venous hum can be confusing only if one does not consider the possibility of its presence. The hum will be loudest above the clavicle usually on the right and can be stopped by correct pressure on the neck

3 An aortopulmonary septal defect a defect between the aorta and pulmonary artery just above their origin gives a murmur almost identical with that of patent ductus arteriosus in timing and quality. In this condition the point of maximum intensity of the murmur may be in the third intercostal space and may be somewhat more medial than that of patent ductus arteriosus. The murmur is usually loud and harsh. Perforation of an aortic sinus into the pulmonary artery will give a similar murmur

4 In a tetralogy with severe stenosis or atresia of the pulmonary artery and no patent ductus arteriosus the blood reaches the lungs through markedly dilated and tortuous bronchial arteries. In such a condition one may hear a continuous murmur very similar in quality to that of patent ductus arteriosus. The murmur is much more diffusely heard however than that of patent ductus arteriosus and is usually better heard in the back. The murmur is apparently produced by vibrations of the tortuous bronchial arteries. A pure second sound is heard in this condition

5 The murmur that occurs after a successful shunt operation for congenital heart disease is also similar to that of patent ductus arteriosus. The location will vary with the location of the shunt

■ Other conditions producing a continuous murmur include (a) perforation of an aortic sinus into the right ventricle. The maximum intensity of the murmur is lower than in patent ductus arteriosus and may be in the fourth left intercostal space (b) arteriovenous aneurysms of any of the vessels in the thorax—bronchial pulmonary coronary or intercostal (c) total anomalous drainage of the pulmonary veins

VENTRICULAR SEPTAL DEFECTS

The murmur of a ventricular septal defect is systolic (Fig. 34) it extends throughout systole and when loud has a peak in mid systole (diamond shaped). Less intense murmurs may be maximum earlier in systole. The murmur consists of high and medium frequency vibrations and when of any intensity it is quite harsh. A

thrill is present with louder murmurs. The murmur may be very loud. The point of maximum intensity is most often in the third or fourth intercostal space to the left of the sternum. Rarely very high septal defects give a murmur that is most intense in the second left intercostal space when the patient is lying down. Transmission

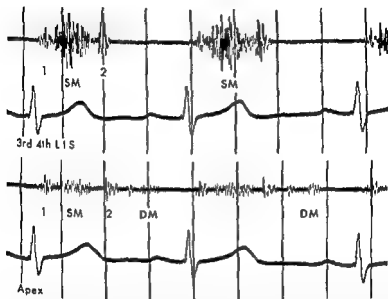

FIG 34—Ventricular septal defect. Upper tracing: A loud systolic murmur (SM) with a diamond shape is present in the third to fourth left intercostal spaces. It extends to the second sound but the second sound is evident. Lower tracing: A mid-diastolic murmur is evident at the apex. This is often present with large shunts and indicates a relative mitral stenosis. The systolic murmur is much less intense at the apex than along the left border of the sternum.

depends mainly on the intensity; the more intense murmurs may be heard over the entire precordium and posteriorly but are poorly heard in the neck.

The heart sounds are unchanged when the defect is not marked. Loud murmurs may partially mask the aortic second sound. When the defect is severe, the pulmonic second sound may be accentuated. Splitting of the aortic and pulmonic components of the second sound is of normal degree.

When the defect causes left ventricular enlargement, a rumbling apical mid-diastolic murmur may be present (Fig 34). An occa-

sional patient with a very high ventricular septal defect will have an incompetent mitral cusp of the aortic valve which gives an early diastolic murmur, the combination of systolic and early diastolic murmurs may be mistaken for the continuous murmur of a patent ductus arteriosus

If pulmonary hypertension develops the left to right shunt is decreased and the murmur becomes less intense and less harsh. With a mixed shunt the murmur may become quite faint. Under such conditions the pulmonic second sound is increased in loudness, pulmonary insufficiency commonly occurs and a tricuspid insufficiency develops. A pulmonary ejection sound may occur. The auscultatory findings may now be indistinguishable from those of patent ductus arteriosus with pulmonary hypertension (Fig 33)

Innocent systolic murmurs that are most intense in the third and fourth intercostal space may at times be difficult to distinguish from the murmur of a small ventricular septal defect (*maladie de Roger*). In general the murmur of a small ventricular septal defect is more localized and of different quality than the innocent murmur (p 86)

The murmur of mild pulmonary valvular stenosis usually has a point of maximum intensity higher than that of a ventricular septal defect and if the second sound can be heard it is more widely split (Fig 38). A mild isolated pulmonary infundibular stenosis however may give a murmur very similar in quality and location and if increased splitting of the second sound cannot be determined auscultatory differentiation may be impossible.

The auscultatory findings in *Eisenmenger's complex* are those of a ventricular septal defect with pulmonary hypertension.

ATRIAL SEPTAL DEFECT

Even in its milder form an atrial septal defect is almost always associated with a systolic murmur and a widely split second sound (Figs 35 and 38). The systolic murmur is of medium pitch and rarely as harsh or loud as that of a ventricular septal defect. A thrill rarely occurs. The point of maximum intensity is usually in the second but may be in the third left intercostal space and the murmur is often transmitted to the left along the second intercostal space. The murmur may be due to a relative pulmonary stenosis resulting from enlargement of the right ventricle and pulmonary

artery and from the marked increase in blood flow through the valve

The second sound is almost always widely split. The pulmonic component is not usually accentuated but in some patients may show mild to moderate accentuation. The pulmonic second sound although of normal intensity is more widely heard than usual and

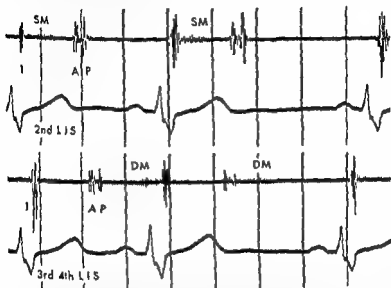

FIG 35—Atrial septal defect. Upper tracing. The systolic murmur (SM) in the second left interspace is of medium pitch and not very loud. It sounds much like an innocent murmur that is of maximum intensity in the second left intercostal space. The second heart sound is clearly split in both inspiration and expiration. Lower tracing. In the third to fourth left intercostal spaces a midsystolic murmur (DM) is present. Although one does not expect to get a presystolic murmur in a functional mitral or tricuspid stenosis, this tracing shows why a presystolic murmur may occur. Following the second beat there is a long diastole; one sees only a midsystolic murmur with no presystolic murmur. However, after the first beat diastole is shortened by the more rapid rate; atrial contraction now falls during or near the period of rapid ventricular filling and the result is a combination of a midsystolic and a presystolic murmur.

the split second sound is therefore evident along the left border of the sternum and often at the apex (Fig 15). With large atrial septal defects, an increase in the splitting of the second sound with inspiration may not be evident, presumably the flow into the right auricle as a result of the defect is so great that inspiration does not further increase the filling of the right auricle and ventricle. The first sound may be somewhat increased in loudness.

A rumbling middiastolic murmur is not infrequently heard between the apex and the left border of the sternum or along the left border of the sternum (Fig 35) This murmur may be produced by a marked increase in flow through the tricuspid valve the increase in flow producing a relative tricuspid stenosis At times an auricular sound may be heard in the same area (Fig 2 D) The middiastolic murmur and the auricular sound may increase in loudness with inspiration

If pulmonary hypertension develops the following changes occur (1) the pulmonic second sound increases in loudness (2) an early diastolic murmur of pulmonary insufficiency frequently develops, (3) a pulmonic early systolic ejection sound may be heard (4) with right ventricular failure the systolic murmur of tricuspid insufficiency frequently is present and may be loud (5) if the pulmonary hypertension is severe the degree of splitting of the second sound is decreased and may be of normal degree or entirely absent

It is obvious that the auscultatory findings in atrial septal defect with severe hypertension are similar to those already described for patent ductus arteriosus and ventricular septal defect with pulmonary hypertension (Fig 33) Similar auscultatory findings may occur in *primary pulmonary hypertension*

The pulmonic early systolic sound may occasionally occur in the absence of pulmonary hypertension

The auscultatory findings in *partial anomalous pulmonary venous drainage* are the same as in atrial septal defect In some patients with a persistent *ostium primum* a deformed mitral valve produces the murmur of mitral insufficiency and helps to differentiate this lesion from defects in other parts of the septum

COARCTATION OF THE AORTA

Although coarctation of the aorta sometimes produces no auscultatory findings it usually causes a basal systolic murmur which is heard as well or better posteriorly in the interscapular region Anteriorly the systolic murmur is of maximum intensity usually in the second left intercostal space but occasionally on the right and rarely at the apex It may be difficult to decide whether the murmur is louder on the left or the right but this in itself is significant indicating the deep origin of the murmur Over the dorsal spine the murmur may be continuous and not infrequently is both systolic

and diastolic although it is difficult to recognize this since the heart sounds are not well heard. The diastolic element may be recognized by using the symballophone. The murmur is rarely loud anteriorly and the presence of a loud murmur should make one consider the possibility of additional defects.

The important feature of the murmur of coarctation is not that it is well heard in the interscapular region since many loud murmurs may be heard there but that it is often louder in the interscapular region than it is anteriorly.

Sometimes the early diastolic murmur of aortic insufficiency is present and suggests a bicuspid aortic valve. Because of the increased systemic pressure the aortic second sound may be increased. Occasionally systolic murmurs are heard along the left border of the sternum. These may represent associated anomalies since most of them persist after operation.

AORTIC AND SUBAORTIC STENOSIS

The auscultatory findings in congenital aortic stenosis are those described for aortic stenosis (p. 76). The systolic murmur of subaortic stenosis has the same pitch and quality as that of aortic stenosis. Differentiation of aortic and subaortic stenosis is difficult and usually not possible on the basis of auscultation. Theoretically the point of maximum intensity should be somewhat lower in subaortic stenosis than in aortic stenosis and a maximum intensity in the third left intercostal space should suggest subaortic stenosis. The aortic second sound is usually of normal loudness in subaortic stenosis but may be diminished in aortic stenosis; however a normal aortic second sound is usually present in mild aortic stenosis and at times in severe aortic stenosis. Tracings of the carotid pulse should show an incisura followed by after vibrations in subaortic stenosis and no incisura in aortic stenosis but I have found this point to be of little value since both tracings can be obtained in aortic stenosis. An early diastolic murmur of aortic insufficiency suggests valvular rather than subvalvular stenosis.

PULMONARY STENOSIS WITH AN INTACT VENTRICULAR SEPTUM

Pulmonary stenosis with an intact ventricular septum is associated with a harsh systolic murmur of maximum intensity in the second left intercostal space (Figs. 36 and 38). The murmur has

much the same pitch and quality as that of aortic stenosis and on a phonocardiogram is also diamond shaped. There is a poor correlation between the intensity of the murmur and the degree of stenosis.

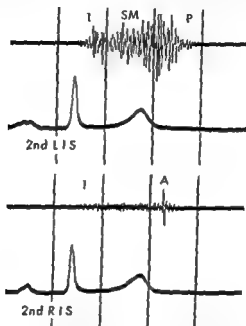

FIG. 36.—Pulmonary stenosis with an intact ventricular septum. The first heart sound is faint and followed by a long systolic murmur which reaches a peak very late and ends with a faint pulmonic second sound. The second sound is not evident on auscultation. In the second right intercostal space the murmur is much less intense and the aortic second sound is heard before the end of the murmur. It is evident that in the second left intercostal space the aortic second sound is masked by the murmur.

The murmur is often widely transmitted and is better heard on the left side of the neck than on the right. A thrill is usually present if the murmur is loud.

In severe pulmonary stenosis with an intact ventricular septum right ventricular systole is prolonged because of the increased load and delayed emptying. This results in a long murmur that extends through and masks the second aortic sound (Fig. 36). Since the pulmonic second sound is faint or absent, no second sound is evident in the area where the murmur is loudest (Fig. 38), although an aortic second sound may be heard at the apex and in the second right intercostal space. With milder degrees of pulmonary stenosis

the pulmonic second sound is usually present and may be of normal intensity. Even with mild stenosis, however, the pulmonic second sound is nearly always delayed and wide splitting is present. If the murmur is not too loud, this splitting is usually very noticeable. The splitting is often more evident in the third left intercostal space where the murmur is not so loud and the sounds better heard.

In mild pulmonary stenosis, an early systolic sound (p. 38) may occasionally be heard in the second and third left intercostal spaces. An auricular sound may occur, resulting in a presystolic triple rhythm. The hypertrophy of the right auricle may be a factor in its production.

TETRALOGY OF FALLOT

Tetralogy of Fallot is usually associated with a systolic murmur heard along the left border of the sternum (Figs. 37 and 38). With very severe grades of pulmonary stenosis or with pulmonary atresia, there may be no murmur, and it would seem that the murmur when present is primarily due to the pulmonary stenosis. Since in fundibular stenosis is most common in tetralogy of Fallot, the murmur is usually loudest in the third or fourth left intercostal space. The murmur is harsh and often loud, but in general it is not as loud as the murmur of pulmonic valvular stenosis with intact



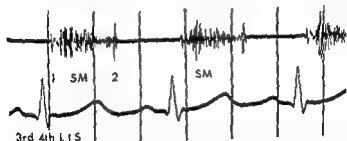

FIG. 37.—Tetralogy of Fallot. The systolic murmur (SM) is faint by the time the second sound occurs. The second sound is clearly heard and shows no evidence of splitting. The second sound is produced by the aortic valve.

ventricular septum. Whereas in pure pulmonary stenosis the right ventricle can empty itself only through a stenosed pulmonic valve, in tetralogy the right ventricle can easily empty itself into the aorta through the ventricular septal defect. Right ventricular systole is therefore not prolonged and the murmur produced is shorter than

2nd LIS

3rd LIS

4th LIS

FIG 38—Comparison of murmurs in more common types of congenital heart disease. The murmurs and heart sounds are shown in the second, third, and fourth left intercostal spaces. The second heart sounds are all shown in *inspiration*. For changes in the second heart sound with respiration in these conditions, see Figure 12. The point of maximum intensity of the murmur is shown by the height of the lines indicating the murmur, and by underscoring the base line. The murmur of congenital aortic stenosis is maximum in the second right intercostal space (not shown).

CONGENITAL HEART DISEASE

that in pure pulmonic stenosis The systolic murmur in tetralogy stops somewhat before the second sound permitting the second sound to be well heard

The second sound in tetralogy tends to be pure since the pulmonic second sound is faint and not usually heard Because of displacement of the aorta the second sound that is heard to the left of the sternum is the aortic second sound At the site where the murmur is loudest the second sound is thus often clearly heard in contrast to what is found in pulmonary stenosis with an intact ventricular septum

OTHER CONGENITAL HEART LESIONS

In *transposition of the great vessels* a murmur is usually associated with the presence of a ventricular septal defect When this defect is not present there may be no murmur The second sound is often booming and two components are present but are not often easy to recognize because of the rapid heart rate

In *tricuspid atresia* the murmur may be due to the presence of a ventricular septal defect Occasionally the murmur of mitral insufficiency is heard

In *Ebstein's disease* a wide variety of findings may occur A widely split second sound is common because of the frequent presence of some right bundle branch block A systolic murmur may be present and is probably due to tricuspid insufficiency but it is often more harsh than the usual tricuspid insufficiency murmur A middiastolic and occasionally a presystolic murmur probably associated with the tricuspid deformity may occur The murmurs may seem to be quite loud at the apex but it should be recalled that in this condition the tricuspid valve is usually far to the left A triple rhythm probably due to an auricular sound may at times be heard along the left border of the sternum

CHAPTER 12

Auscultatory Phenomena in Rheumatic Heart Disease

ACUTE RHEUMATIC CARDITIS

1 The first sound may be diminished because of prolongation of atrioventricular conduction (p 33)

2 Wenckebach's phenomenon (recognized by recurrent dropped beats) and a 2:1 block occur with more severe involvement of the conduction system

3 A pericardial rub may be present early

4 A systolic murmur with the characteristics of an innocent murmur is often heard (p 82) This is not due to valvular involvement and may be associated with the fever and increased heart action

5 A gallop rhythm may develop if the heart enlarges and failure occurs (p 57)

6 The faint murmur of mitral insufficiency (p 68) may be present early and remain faint or increase rapidly in loudness If the heart size is normal the murmur is produced by valvular deformity resulting from the acute endocarditis Cardiac enlargement is associated with a loud systolic murmur that is usually due in part to relative mitral insufficiency

7 A middiastolic murmur that does not indicate organic mitral stenosis may occur with the cardiac enlargement (p 99)

8 A faint murmur of aortic insufficiency (p 93) is sometimes present early often with no other murmur

9 A pulmonary systolic murmur rather musical in quality

and often varying from day to day occasionally occurs Its cause and significance are not clear

REGRESSION OF THE ACUTE PHASE —1 The first heart sound improves as the atrioventricular conduction time shortens

2 The pericardial rub disappears

3 The middiastolic murmur disappears as the heart decreases in size

4 The systolic murmur may become much less intense and if not too loud when the heart was enlarged it may disappear entirely or become very faint

5 The murmur of aortic insufficiency usually persists but may if it was faint disappear If associated with peripheral signs of insufficiency it does not disappear

SUBSEQUENT COURSE —The subsequent course depends on the amount of inflammation that occurred in the acute phase and on the amount of scarring that will supervene Even more important may be recurrences of activity of rheumatic fever *Rheumatic fever would seem to be a chronic smoldering disease with recurrent flare ups of subacute and subclinical severity in addition to the recognized acute incidents Repeated insults to the valve over a period of years rather than one injury with scarring account for the damage*

MITRAL VALVE INVOLVEMENT

Figure 39 presents in diagrammatic form the changes that can occur in the mitral valve As a result of an episode of acute rheumatic fever the patient may be left with a mild mitral insufficiency The mitral valve cusps are somewhat thickened and possibly shortened but remain flexible The edges of the cusps may be firm and rolled The chordae tendineae remain flexible but may also be somewhat thickened and shortened The mitral insufficiency produces a typical murmur This murmur can be recognized and the diagnosis of mitral insufficiency can be made in the absence of any other finding The heart sounds are essentially unchanged Occasionally a patient may recover from acute rheumatic fever with no evidence of valvular damage and then over a period of years with no evidence of further rheumatic activity develop a murmur of mild mitral insufficiency

The involvement of the mitral valve may stop with production of a mild or moderate insufficiency which can be recognized only by



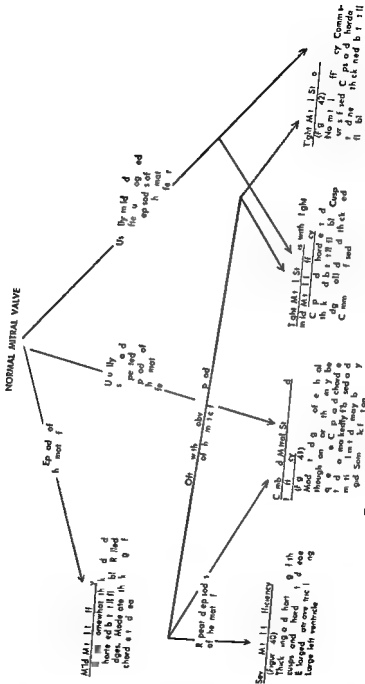

Changes in mitral valve resulting from rheumatic fever

the presence of the typical murmur. Frequently the involvement progresses even without evidence of acute rheumatic fever. Depending on the type and severity of the valvular changes severe mitral insufficiency, mitral stenosis or any combination of the two may result. Patients with no recognizable recurrences of acute rheumatic fever are more likely to develop mitral stenosis. Patients with repeated severe attacks of rheumatic fever are more likely to show a combination of mitral stenosis and mitral insufficiency or severe mitral insufficiency.

SEVERE MITRAL INSUFFICIENCY—When severe mitral insufficiency with little or no stenosis occurs (Fig 40) the valve cusps become thickened and shortened but retain some flexibility; the chordae tendineae are also thickened and may show marked shortening. For some reason the atrioventricular ring is not involved in the fibrosis and seems to enlarge. Enlargement of the left ventricle as a result of the mitral insufficiency aggravates the mitral insufficiency because of relative shortening of the chordae tendineae. The result is a severe mitral insufficiency with little or no stenosis. The auscultatory findings are as follows:

- 1 The first sound is of normal or decreased intensity. A loud murmur may mask the sound which may be seen on a phonocardiogram.

- 2 A loud high pitched apical systolic murmur of mitral insufficiency is present (p 68).

- 3 The second pulmonary sound may be increased if there is an increase in left auricular and pulmonary artery pressure. The degree of splitting is usually unchanged but may be increased.

- 4 A third heart sound is often present at the apex and may be louder than the second sound in that area.

- 5 A middiastolic murmur is often heard. This is usually of faint or moderate intensity but in children it may be loud. A presystolic murmur is not usually present but may occur. Differentiation from the murmur of organic mitral stenosis is important (p 101).

COMBINED MITRAL STENOSIS AND INSUFFICIENCY—With extensive involvement of the cusps and the chordae tendineae a combination of mitral stenosis and mitral insufficiency results (Fig 41). The cusps and the chordae tendineae become fibrosed and rigid and there is little if any movement of the cusps. With severe involvement the valve ceases to function as a valve and there is merely a funnel shaped opening which is usually somewhat larger than that of a tight mitral stenosis. During ventricular systole free

Standard Ia Sounds at Apex

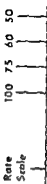

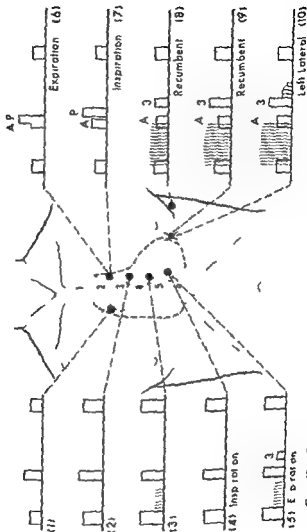

FIG 40—Severe mitral insufficiency. The numbers in parentheses refer to the lines on the chart. The following features are shown

a) A lot of high pitched systolic murmur of maximum intensity at the apex (9) (10) The mur

mur is well transmitted into the axilla (8) and is also heard medially often up to the lateral border
 (3) (4) (5) In this area the murmur is louder in expiration (5) than in inspiration (4) This
 murmur is heard in the aortic area only when very loud
 1) The first heart sound is diminished in intensity and masked by the loud systolic murmur
 (8) (9) (10)
 c) There is often some splitting of the second sound even in expiration in the second left in
 tercostal space (6) This is increased in inspiration (7)
 f) A third heart sound which is often louder than the second heart sound may be present
 at the apex (9) (10)
 e) A mid-diastolic murmur often follows the third heart sound (10) and in some areas only
 the mid-diastolic murmur without the third heart sound may be heard

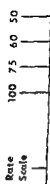

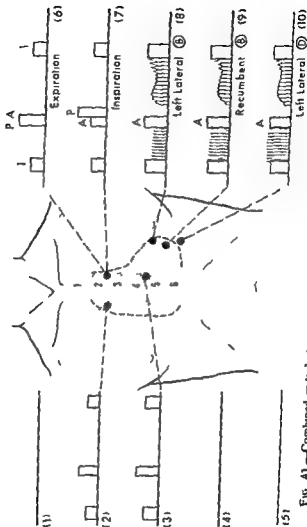

FIG. 41.—Combined mitral stenosis and mitral insufficiency. The following features are illustrated:
a) A systolic murmur of moderate intensity at the apex (8) (9) (10)

- b) A midd *a* tol c and p e y t lie rumbl ng mu n
lateral posit on in an area somewhat above the apex and w ith the bell nd p ec (8) The systole
murmur also is loudest with the patient in the left lateral po t on but usually in an area below that
at which the diastolic murmur is loudest—that is at the apex or slightly below the apex (10) It is
best heard with the diaphragm
- c) A normal or diminished first heart sound It is occasionally accentuated
- i) A normal splitting of the second heart sound (6) (7)

regurgitation occurs but is limited by the size of the opening. There will be a variation in the size of the opening and a corresponding reciprocal relationship between the amounts of stenosis and of insufficiency. Calcium deposits occur frequently. The involvement of the valve is often not uniform and one commissure or cusp may be more involved than the other. The auscultatory findings are as follows:

- 1 The first sound is diminished.
- 2 A moderately loud or loud systolic murmur of mitral insufficiency is present.
- 3 An accentuated pulmonic second sound may occur if the pulmonary arterial pressure is increased. The splitting of the second sound is normal.
- 4 The middiastolic and presystolic murmurs of mitral stenosis are moderately loud or loud. With mitral valve openings of $1\frac{1}{2}$ to 2 sq. cm. both the systolic and the diastolic murmurs may be loud.
- 5 Neither an opening snap of the mitral valve nor a third heart sound is present.

TIGHT MITRAL STENOSIS — In *tight mitral stenosis* (Fig. 42 A and B) without any insufficiency or with minimal mitral insufficiency the pathologic change is primarily a fusion of the commissures of the valve. The cusps and chordae tendineae remain flexible and only mildly fibrosed. The edge of the cusp is rolled and thickened. Many patients with tight mitral stenosis have no history of acute rheumatic fever. The auscultatory findings are as follows:

- 1 The first sound is accentuated.
- 2 The middiastolic and presystolic murmurs are moderately loud or loud.
- 3 An opening snap of the mitral valve is present.
- 4 A faint or moderately loud systolic murmur of mitral insufficiency may be present but frequently no systolic murmur is heard.
- 5 The second sound is normal and shows normal splitting. What is often described as a splitting of the second sound is usually due to the presence of an opening snap of the mitral valve. The pulmonic second sound may become accentuated with increase in pulmonary arterial pressure.

With the development of auricular fibrillation the presystolic murmur of mitral stenosis if present disappears. The findings are otherwise essentially unchanged.

TIGHT MITRAL STENOSIS WITH EARLY PULMONARY HYPERTENSION — When severe mitral involvement is present for a number

of years pulmonary hypertension right ventricular hypertrophy and dilation and tricuspid insufficiency occur. These produce the following auscultatory changes (Fig. 43)

- 1 The pulmonic second sound is accentuated
- 2 An early diastolic murmur of pulmonary insufficiency (Graham Steell murmur) may develop
- 3 The systolic murmur of tricuspid insufficiency is heard. This



FIG. 47 A.—Tight mitral stenosis and mild organic tricuspid insufficiency. Autopsy specimen from a 30-year-old woman who died of an arrhythmia 8 hours after a mitral commissurotomy. The atria have been cut away to expose both valves. The mitral valve was thickened but was quite flexible. The surgeon had fractured the valve along the anterolateral commissure (X) and along the posteromedial commissure (Y). The valve opening was originally about 9 mm long (the dark area in the center). The tricuspid valve shows a thickening and rolling of the valve edge, that is counted for the murmur of tricuspid insufficiency.

can be recognized by its location and its increased intensity with inspiration (p. 74)

TIGHT MITRAL STENOSIS WITH PULMONARY HYPERTENSION AND SEVERE TRICUSPID INSUFFICIENCY—The auscultatory findings in tight mitral stenosis may be so changed by marked tricuspid insufficiency and right ventricular enlargement that the diagnosis of mitral stenosis is made with difficulty. The right ventricle occupies most of the anterior precordium so that the auscultatory evidence of mitral stenosis is shifted to the axillary region. In addition a decreased

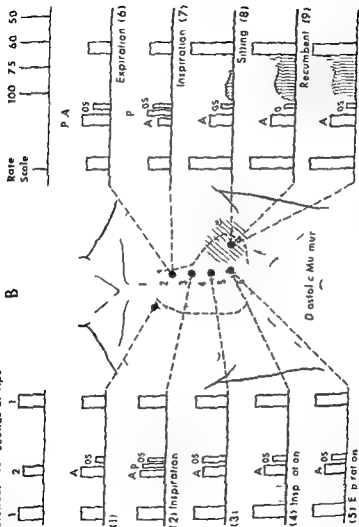

FIG 42 B.—Tight mitral stenosis with flexible valve and no mitral insufficiency. A very mild tricuspid insufficiency is present. These are the auscultatory findings for the patient whose heart valves are shown in Figure 42 A. The following typical features are shown

- a) An accentuated first sound. This is most evident at the apex (8) (9) (10) & is so in intensity of sound is increased in other areas as well.
- b) A middiastolic and presystolic murmur at the apex (8) (9) (10). This murmur is quite faint when the patient is in the sitting position (8) and much better heard when she is recumbent (9). In the left lateral position the murmur is still further accentuated (10).
- c) An opening snap of the mitral valve. This is faintest and most evident in the fourth left intercostal space (3) but is heard over the entire precordium. In the second left intercostal space it is most evident in expiration (6). In inspiration (7) it follows so closely upon the pulmonary second sound that it is heard with difficulty.
- d) A normally split second heart sound. The second sound is split in the second and third left intercostal spaces in inspiration (7). There is no split in expiration (6). This amount of splitting is within normal limits.
- e) The murmur of tricuspid insufficiency. The murmur heard to the left of the lower end of the sternum is high pitched and best heard with the diaphragm (4) (5). It shows a definite increase in loudness in inspiration.

Standard for Sounds at Apex

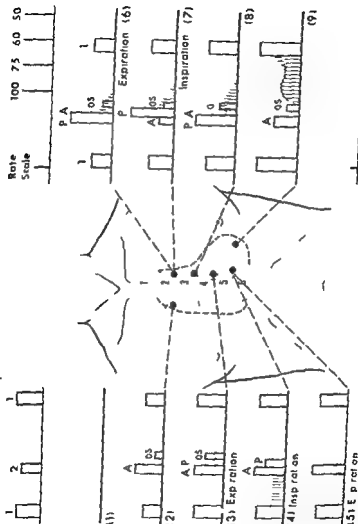

FIG 43 — Tight mitral stenosis with early pulmonary hypertension The following features are shown

a) An accentuated first heart sound

- b) A pulmonary second heart sound accentuated as a result of the pulmonary hypertension on the degree of splitting of the second sound is normal. Because the pulmonary component is accentuated the splitting of the second sound is evident over a wider area than normal (4)
- c) An opening snap of the mitral valve
- d) The middiastolic and presystolic murmurs of mitral stenosis (9)
- e) A high pitched early diastolic murmur in the second and third left intercostal spaces (6) (7) (8). This is the murmur of pulmonary insufficiency. It may at times be more evident in inspiration (7) than in expiration (6)
- f) Some tricuspid insufficiency. It is indicated by a high pitched systolic murmur heard best at the lower end of the sternum louder in inspiration (4) than in expiration (5)

Standard for Sounds at Apex

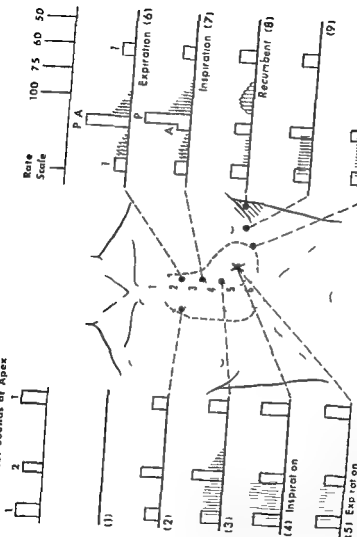

FIG 44.—Tight mitral stenosis with pulmonary hypertension and severe tricuspid insufficiency. The following features are shown:
a) A loud high pitched systolic murmur dom notes the 'auscultatory findings'. This is of maxi-

imum intensity at the lower end of the sternum or between the sternum and the apex. It is diminished in diminishing loudness from its point of maximum intensity and may be heard fairly well at the apex (10) and even more laterally (9). Because of the loudness of this murmur changes in intensity with respiration may not be evident.

b) The murmur usually masks the first heart sound.

c) The evidences of mitral stenosis are shifted laterally to the anterior axillary and even mid axillary region (shaded area). Here (8) the systolic murmur is faint and a rumbling diastolic murmur may be evident. It is not usually very loud.

d) The pulmonic second sound is accentuated and the degree of splitting may be somewhat diminished (6) (7).

e) A high pitched early diastolic murmur is heard along the left border of the sternum (3) (6) (7). This is the murmur of pulmonic insufficiency.

cardiac output results in a faint middiastolic murmur. The evidences of tricuspid insufficiency are dominant (Fig 44)

1 The first sound is normal or somewhat diminished but often masked by a loud murmur of tricuspid insufficiency

2 A loud systolic murmur is heard over most of the precordium but is usually recognizable as having its origin in the tricuspid valve by the following findings

a) The maximum intensity is at the lower end of the sternum or somewhat more lateral but usually within the midclavicular line. This murmur fades laterally more rapidly than would a loud murmur due to mitral insufficiency in a large heart

b) The murmur usually increases with inspiration (p 74)

3 As one moves the stethoscope laterally over the chest the systolic murmur fades and one hears a clear but usually rather faint first heart sound in an area where the systolic murmur is faint or absent. This may be at the anterior or at the midaxillary line

4 In this area where the first heart sound is heard a faint middiastolic murmur is usually evident. Occasionally no diastolic murmur can be heard

5 The murmur of pulmonary insufficiency is usually present

If the condition is compensated by intensive therapy the auscultatory pattern gradually shifts back to that of a mild tricuspid insufficiency with recognizable mitral involvement (Fig 43) sometimes the evidence of tricuspid insufficiency disappears almost completely leaving only the classic evidences of mitral stenosis (Fig 42 B). The Graham Steell murmur and the accentuated pulmonic second sound often persist even if the tricuspid insufficiency murmur disappears

It is extremely important to recognize patients with tight mitral stenosis in whom the tricuspid insufficiency dominates the auscultatory findings because these patients are often excellent candidates for mitral commissurotomy

AORTIC VALVE INVOLVEMENT

Aortic valve involvement occurs most commonly in association with mitral valve involvement but may be isolated. A faint early diastolic murmur of aortic regurgitation occurs sometimes early in the course of acute rheumatic carditis. This murmur usually persists but it frequently goes unrecognized because it is difficult to hear. There may be no associated systolic murmur in the aortic



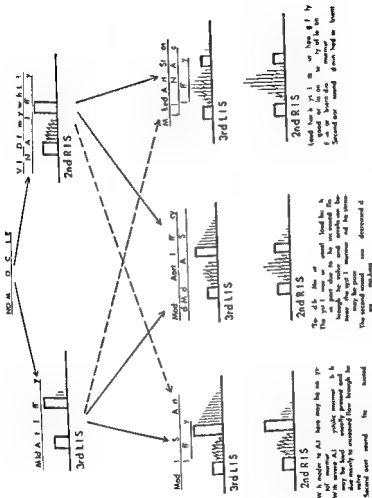

area. Mild to moderate degrees of aortic regurgitation may develop fairly soon after the acute episode (Fig 45). When the murmur of aortic insufficiency is moderately loud or loud there is almost always an associated systolic murmur in the second right intercostal space. The systolic murmur may be produced by deformity of the valve. An increased velocity of blood flow through the valve during systole can probably in itself produce the murmur or accentuate the murmur produced by any valvular deformity. The second heart sound may be accentuated.

A more common result than severe aortic insufficiency with little or no stenosis is the combination of insufficiency and stenosis (Fig 45). This condition will give a loud systolic murmur and moderately loud to loud diastolic murmur. The systolic murmur is often out of proportion to the degree of stenosis again because of the increased flow due to the regurgitation. The aortic second sound is decreased. The systolic murmur is well heard at the apex and often masks the murmur of mitral insufficiency.

Severe degrees of aortic stenosis with little or no regurgitation may possibly result from a continuation of the process that produces a moderate stenosis and regurgitation. However if calcific aortic stenosis is of rheumatic origin it is obvious that aortic stenosis can result without a stage during which there is significant aortic regurgitation. With severe aortic stenosis such as occurs with calcific aortic stenosis the systolic murmur may be very loud and a diastolic murmur of insufficiency is often not heard and if it is heard may be quite faint. The aortic second sound is faint or absent at the base but often when not heard at the base it may be heard at the apex.

During acute rheumatic fever a systolic murmur of medium pitch may develop in the aortic region which may or may not be associated with a faint early diastolic murmur. This systolic murmur may persist unchanged for years or become louder and then usually becomes associated with some early diastolic murmur. When of moderate intensity it may not have the harshness of a murmur of aortic stenosis and if no history of rheumatic fever is obtained its significance may be difficult to determine. It is always important in this instance to make a careful search for a murmur of aortic insufficiency even though it be of the faintest degree because such a murmur will immediately make the diagnosis.

When loud systolic and diastolic murmurs are present in aortic valvular disease they are often described as being 'to-and-fro'.

This term should not be used for the continuous murmur of patent ductus arteriosus

A middiastolic or presystolic murmur associated with aortic insufficiency in a patient with rheumatic heart disease should be considered as resulting from organic mitral involvement rather than relative mitral stenosis

SELECTION OF PATIENTS WITH VALVULAR INVOLVEMENT FOR CARDIAC SURGERY

MITRAL COMMISSUROTOMY—The ideal patient for mitral commissurotomy has a significant or tight mitral stenosis and a valve flexible enough to act after the operation very much like a normal valve. Such a patient shows the auscultatory findings illustrated in Figure 42 B. The long middiastolic murmur, the presystolic murmur, and the absent or faint systolic murmur indicate the presence of a tight mitral stenosis. The loud first sound and the opening snap of the mitral valve are evidence that the valve is fairly flexible. The result of mitral commissurotomy in such a patient is dramatic and most satisfying.

Until a successful operation is available for mitral insufficiency, the patient with a marked mitral insufficiency and minimal stenosis should not be operated upon with the mistaken idea that stenosis is the predominant lesion. The recognition of this patient from the auscultatory standpoint has been described (Fig. 40 and p. 129).

Patients who have pronounced pathology of the valve with a combination of stenosis and insufficiency represent a difficult group. It is obvious that if a valve and the chordae tendineae are markedly fibrosed and bound down, commissurotomy will be of little avail, since there will be nothing to hold the valves apart. The commissures often cannot be recognized and little can be done because of calcification and fibrosis. Fortunately, in many of these patients the pathology is spotty and although one commissure may be markedly involved, the other can be opened successfully with some benefit to the patient. If the stenosis appears to be the main lesion and if calcification is not pronounced, many of these patients deserve a chance to be helped by an operation. This is true especially if they are going downhill rapidly. Improvement is occasionally striking and many may receive some benefit. Pulmonary hypertension is common in these patients and when severe is a contraindication to operation.

Patients whose condition *must* be recognized are those in whom

the signs of a tight mitral stenosis are masked by the presence of tricuspid insufficiency. In such patients operation often gives dramatic results. The operation however must be done before the pulmonary hypertension becomes fixed and irreversible.

EFFECT OF MITRAL COMMISSUROTOMY ON MITRAL MURMURS — During the first week following commissurotomy all murmurs may be faint or absent. Thereafter a gradual return of the diastolic murmur occurs. The diastolic murmur rarely disappears completely even when the results are excellent; the murmur may be faint but it can usually be heard by listening to the patient in the left lateral position after exercise. A moderately loud diastolic murmur may persist when the clinical and physiologic results are excellent. Comparison of the murmurs before and after commissurotomy in a group of 50 patients showed that the intensity of the murmur decreased by a little over one grade; that is, if the murmur was of grade 3/6 intensity it became somewhat less than a grade 2/6. The better results were usually associated with a greater decrease in intensity. Many of the patients were examined at a time when the valve was not opened as widely as possible and perhaps the decrease in intensity now obtained would be somewhat greater. The fact remains however that a significant diastolic murmur usually persists. This is possibly due to some residual stenosis and to a loss of flexibility of the valve. An increased flow through the opened valve may tend to produce more murmur. If the valve becomes stenosed again the murmur increases in loudness. Since a residual murmur is usually present before stenosis recurs it is difficult to assess the degree of stenosis on the basis of the murmur alone.

A tight mitral valve without mitral insufficiency may be operated upon without the production of any mitral insufficiency. Not infrequently however a faint or moderately loud murmur of mitral insufficiency will be heard after commissurotomy when none was present before. The murmur usually persists but may become less intense over a period of time. A murmur of mitral insufficiency that is present before operation usually is present after operation and may be of the same or of increased intensity.

TRICUSPID COMMISSUROTOMY — The common error is overestimation of the degree of tricuspid stenosis. Even when the signs of tricuspid stenosis are marked the valve is rarely less than 2 sq cm in area. If a loud systolic murmur of tricuspid insufficiency is pres-

ent the diagnosis of tricuspid stenosis should be made with caution. The middiastolic murmur should be loud and the systolic murmur of tricuspid insufficiency should not be too loud.

AORTIC STENOSIS—Aortic stenosis resulting from rheumatic fever is associated almost always with some mitral valve involvement and usually with some degree of aortic insufficiency. The problem arises whether in a patient who is being operated upon for mitral stenosis the degree of aortic stenosis is such as would make the operation on the aortic valve worth while. In making the decision one finds the loudness of the murmur of aortic stenosis and the comparative loudness of the stenotic and insufficiency murmurs to be of limited help and they must be considered together with evidence obtained by other methods of examination.

AORTIC INSUFFICIENCY—The murmur can of course make the diagnosis but peripheral signs of aortic insufficiency and cardiac size are more valuable when one is making the decision regarding the severity of the condition and the need for operation. If the peripheral signs of aortic insufficiency are marked the importance of a loud systolic murmur should be minimized.

CHAPTER 13

Auscultatory Phenomena in Arteriosclerosis, Hypertension, and Syphilis

ARTERIOSCLEROSIS AND CORONARY HEART DISEASE

A **SYSTOLIC MURMUR** in the aortic region is a common finding and should be distinguished from the other basal systolic murmurs (p 81)

Apical systolic murmurs are not as frequently heard but often present a diagnostic problem

1 Many are transmitted from the aortic region. If the quality of the murmur is similar in the two regions the murmur should be considered as coming from the aortic region. This may be true even if the murmur is loudest at the apex because the sounds in the aortic region in older people are diminished by an increase in the diameter of the chest or by emphysema

2 Many apical systolic murmurs are of rheumatic fever origin. The patient may admit upon questioning that he has known about the murmur for many years. I have been impressed by the number of times a systolic murmur previously unknown and unheard in an older person has on autopsy turned out to have been due to mild rheumatic mitral involvement

3 The murmur should be carefully checked to see if it is actually of maximum intensity at the apex. Sometimes the murmur will be found to be of maximum intensity midway between the

apex and the sternal border. Such a murmur may perhaps be produced like the innocent murmurs by some change in flow rather than by any valvular involvement.

4 Arteriosclerotic involvement of the mitral valve or mitral annulus may sometimes be a cause of the murmur.

5 If the heart involvement is sufficient to produce increase in cardiac size with left ventricular dilation the murmur may be due to a relative mitral insufficiency. This murmur and that described under (2) above ought to have a higher pitch than the other murmurs.

ACUTE MYOCARDIAL INFARCTION

When the extent of infarction is sufficient to affect the functional capacity of the heart the heart sounds are often diminished with the first heart sound more affected than the second heart sound. A pericardial friction rub occurs in many cases. Auscultation may reveal various arrhythmias. An apical systolic murmur may develop during the first few weeks after an infarction since it is unlikely that this murmur is produced by valvular involvement the following possibilities are suggested:

1 A relative mitral insufficiency from increase in size of the left ventricle.

2 A weakening by infarction of one of the papillary muscles permitting the cusp to balloon into the left ventricle.

3 Rupture of some of the chordae tendineae resulting in a mitral insufficiency.

4 A weakening of the muscle around the mitral valve with an inability of the valve ring to contract properly.

The following causes of a suddenly occurring murmur in acute myocardial infarction can often be recognized:

1 Rupture of a papillary muscle. This occurs most commonly with a posterior myocardial infarction and the posterior papillary muscle is usually involved. The murmur is maximum at the apex and tends to be loud and harsh. There is usually no thrill. Severe pulmonary congestion sets in quickly.

2 Rupture of the interventricular septum. The murmur is at the lower end of the sternum and may develop suddenly or gradually. The intensity of the murmur as well as the clinical course of the patient will vary with the size of the lesion. The lesion occurs usually with anteroseptal infarctions.

CARDIAC DECOMPENSATION

- 1 The murmur of mitral insufficiency may develop as a consequence of dilation of the left ventricle. This is a relative mitral insufficiency.
- 2 The pulmonic second sound increases in intensity and becomes louder than the aortic second sound (p 43).
- 3 Very occasionally a faint early diastolic murmur of pulmonary insufficiency may develop (p 102).
- 4 The systolic murmur of tricuspid insufficiency can occur as a result of right ventricular dilation (p 74).
- 5 The first sound may be faint and prolonged and is not usually accentuated.
- 6 A gallop rhythm may occur (p 57).
- 7 In some patients with cardiac decompensation and a large left ventricle an apical middiastolic murmur will be heard (p 102).

HYPERTENSION AND HYPERTENSIVE HEART DISEASE

- 1 The aortic second sound is accentuated (p 43).
- 2 A systolic murmur may occur in the aortic region (p 80).
- 3 In a few patients the early diastolic murmur of aortic insufficiency may be heard (p 93).
- 4 An apical systolic murmur may result from left ventricular enlargement and relative mitral insufficiency (p 72).

CARDIOVASCULAR SYPHILIS

- 1 A systolic murmur may result from dilation of the aorta (p 80).
- 2 A tympanic and accentuated aortic second heart sound is heard with aortic dilation.
- 3 The diastolic murmur of aortic insufficiency (p 93) results from dilation of the aortic ring and widening of the commissures. This murmur may become very loud.
- 4 With marked aortic insufficiency a systolic murmur is present in the aortic region. This murmur is produced by the dilation of the aorta and the increased velocity of blood flow through the aortic valve. The murmur may be loud and suggest the murmur of aortic stenosis. The aortic second sound may be masked and difficult to recognize especially at the base.

5 A middiastolic and presystolic murmur may be heard as the left ventricle dilates (p 98)

6 An apical systolic murmur is usually present and may be transmitted from the aortic region or be the result of a relative mitral insufficiency

7 A loud, very musical diastolic murmur occurs in some patients in whom a cusp becomes retroverted (p 96)

The auscultatory findings in some patients with cardiovascular syphilis may be indistinguishable from those heard in patients with rheumatic heart disease with combined mitral and aortic involvement

Selected Bibliography

The Stethoscope

- Groom D The effect of background noise on cardiac auscultation *Am Heart J* 52 781 790 1956
- Hartert H Ueber Auskultation II Mitteilung Zwei weitere Hochtöne Stethophone *Klin Wchnschr* 27 224 225 1949
- Kerr W J *et al* The sphygmophone Modified stethoscope for lateralization and comparison of sounds *Am Heart J* 14 594 597 1937
- Luisada A A Richmond L and Aravans C Selective phonocardiography *Am Heart J* 51 221 233 1956
- McKusick V A Spectral phonocardiography Current status as a research clinical and teaching tool *Circulation* 12 744 1955
- McKusick V A *et al* On cardiovascular sound Further observations by means of spectral phonocardiography *Circulation* 11 849 870 1955
- Rappaport M B and Sprague H B Physiologic and physical laws that govern auscultation and their clinical application The acoustic stethoscope and the electrical amplifying stethoscope and stethograph *Am Heart J* 21 257 318 1941
- The effects of tubing bore on stethoscope efficiency *Ibid* 42 605 609 1951
- The effects of improper fitting of stethoscope to ears on auscultatory efficiency *ibid* 43 713 715 1952
- Sprague H B with the collaboration of Patrick Ongley The clinical value of phonocardiography *Circulation* 9 127 144 1954

Heart Sounds

- Contro S and Luisada A A Modification of the heart sounds in bundle branch block *J Mt Sinai Hosp* 19 70 79 1952
- Cossio P Dambrosi R G and Warnford Thomson H F The first heart sound in auricular and ventricular extrasystoles *Brit Heart J* 9 275 282 1947
- Counihan T *et al* The initial vibrations of the first heart sound *Circulation* 3 730 732 1951
- Dean, A L Jr The movements of the mitral cusps in relation to the cardiac cycle *Am J Physiol* 40 206 217 1916
- Dock W Further evidence for the purely valvular origin of the first and third heart sounds *Am Heart J* 30 332 334 1945
- Leatham A Splitting of the first and second heart sounds *Lancet* 2 607 613 1954

Selected Bibli

The Stethoscope

- Groom D The effect of background noise
Heart J 52 781 790 1956
- Hartert H Ueber Auskultation II Mitteln
Stethophone Klin Wchnschr 27 224 225 19
- Kerr W J *et al* The symballophone Modification
zation and comparison of sounds Am Heart J
- Luisada A A Richmond L and Aravanis C
raphy Am Heart J 51 221 233 1956
- McKusick V A Spectral phonocardiography Curr
clinical and teaching tool Circulation 12 744 1955
- McKusick V A *et al* On cardiovascular sound Fu
means of spectral phonocardiography Circulation 1
- Rappaport M B and Sprague H B Physiologic and
govern auscultation and their clinical application Th
scope and the electrical amplifying stethoscope and
Heart J 21 257 318 1941
- The effects of tubing bore on stethoscope efficien
609 1951
- The effects of improper fitting of stethoscope to cat
tory efficiency *ibid* 43 713 715 1952
- Sprague H B with the collaboration of Patrick Ongley Th
of phonocardiography Circulation 9 127 134 1954

Heart Sounds

- Contro S and Luisada A A Modification of the heart sound
branch block J Mt Sinai Hosp 19 70 79 1952
- Cossio P Dambrosi R G and Warnford Thomson H F 1
heart sound in aortic and ventricular extrasystoles Brit M
9 775 782 1947
- Counihan T *et al* The initial vibrations of the first heart sound, C
lation 3 730 732 1951
- Dean A L Jr The movements of the mitral cusps in relation to
cardiac cycle Am J Physiol 40 206 217 1916
- Dock, W Further evidence for the purely valvular origin of the first an
third heart sounds Am Heart J 30 332 334 1945
- Leatham A Splitting of the first and second heart sounds Lancet 60
613 1954

- McKusick V A *et al* Musical murmurs Bull Johns Hopkins Hosp 97 136-176 1955
- Mounsey P and Bridgen W The apical systolic murmur in mitral stenosis, Brit. Heart J 16 255-60 1954
- Onas O and Braun Menendez, E *The Heart Sounds in Normal and Pathological Conditions* (New York Oxford University Press 1939)
- Proc. O H Wood F Jr and Julian O C Diastolic murmurs of the tricuspid valve Hypervolemic murmurs in patients with atrial septal defect and murmurs of organic tricuspid stenosis Circulation 12 761 1955
- Rivero Carvallo J M A new diagnostic sign of tricuspid insufficiency Am. Heart J 33 778 1947
- Rodbard S and Saka Hiroshi Flow through collapsible tubes Am Heart J 46-715 775 1953
- Simon, M A and Liu S F Calcification of the mitral valve annulus and its relation to functional valvular disturbance Am Heart J 48 497 505 1954
- Wells B G The graphic configuration of apical diastolic murmurs Brit Heart J 14 261 270 1952
- The graphic configuration of innocent systolic murmurs *ibid* 19 129 134 1957
- White P D *et al* The clinical significance of aortic and aortic systolic heart murmurs (without diastolic murmurs) as heard with the stethoscope Am J M Sc 225 469 474 1953

Congenital Heart Disease

- Barber J M Magidson O and Wood P Atrial septal defect with special reference to the electrocardiogram the pulmonary artery pressure and the second heart sound Brit Heart J 1 277 1950
- Haring O M Luisada A A and Gasul B M Phonocardiography in patent ductus arteriosus Circulation 10 501 1954
- Kerr W J The differential diagnosis of aortic stenosis pulmonary stenosis patent ductus arteriosus and coarctation of the aorta Am Heart J 33 725 1947
- Hjelmberg, S R *et al* *Diagnosis of Congenital Heart Disease* (Chicago The Year Book Publishers Inc 1955)
- Leatham A and Gray I Auscultatory and phonocardiographic signs of atrial septal defect Brit Heart J 18 193-208 1956
- Nadas A S and Almurung M M Apical diastolic murmurs in congenital heart disease The rarity of Lutembacher's syndrome Am Heart J 43 691 1952
- Ravin A and Darley W Apical diastolic murmurs in patent ductus arteriosus Ann Int Med 33 903 1950
- Reinhold J D L and Nadas A S The role of auscultation in the diagnosis of congenital heart disease A phonocardiographic study of children Am Heart J 47 405 1954
- Richards M R *et al* Frequency and significance of cardiac murmurs in the first year of life Pediatrics 15 169 1954
- Taylor W C The incidence and significance of systolic cardiac murmurs in infants Arch Dis Child 28 57 1953
- Vogelpohl L and Schure V The role of auscultation in the differentiation of Fallot's tetralogy from severe pulmonary stenosis w

- ventricular septum and right to left interatrial shunt *Circulation* 11 714 1955
- Wells B G Rappaport M B and Sprague H B The sounds and murmurs in coarctation of the aorta A study by auscultation and phonocardiography *Am Heart J* 38 69 1949
- Wood P Congenital heart disease A review of its clinical aspects in the light of experience gained by means of modern techniques *Brit M J* 2 639 645 693 698 1950
- Wood P Magidson O and Wilson P A O Ventricular septal defect with a note on acyanotic Fallot's tetralogy *Brit Heart J* 16 387 1954

Rheumatic Heart Disease

- Bland E F and Jones T D The delayed appearance of heart disease after rheumatic fever *JAMA* 113 1180 1182 1939
- Bland E F Jones T D and White P D Disappearance of the physical signs of rheumatic heart disease *JAMA* 107 569 573 1936
- Bland E F White P D and Jones T D The development of mitral stenosis in young people With a discussion of the frequent misinterpretation of a middiastolic murmur at the cardiac apex *Am Heart J* 10 995 1004 1935
- Brigden W and Leatham A Mitral incompetence *Brit Heart J* 15 55 73 1953
- Brook R C The surgical and pathological anatomy of the mitral valve *Brit Heart J* 14 489 513 1952
- Froment R and Gravier J Apports de l'interrogatoire et de la stéthoscopie aux indications de commissurotomie mitrale Leur importance fondamentale (Rapport au I Congrès Européen de Cardiologie Londres Sept 1952) *Rev Lyonnaise de Med* 1 317 348 1952
- Glazebrook A J and Thomson S The changing heart murmurs of acute rheumatism *Edinburgh M J* 48 669 673 1941
- Lusada A A and Magn G Early changes of mitral valve function in rheumatic heart disease A clinical phonocardiographic and elektrokardiographic study *Am J Med* 15 25 34 1953
- Venner A and Holling H E Comparison of operation and clinical findings in mitral stenosis and incompetence *Brit Heart J* 15 205 213 1953
- Walsh B J Bland E F and Jones T D Pure mitral stenosis in young persons *Arch Int Med* 65 321 327 1940
- Wood P An appreciation of mitral stenosis Part I Clinical features *Brit M J* 1 1051 1063 1954 Part II Investigations and results *ibid* 1113 1124
- Zilk A and Gamboa G Evolution of murmurs in early rheumatic heart disease *Am J Med* 17 775 780 1954

General and Miscellaneous

- Biehl J P and Simon D L Auricular sounds in a case of auricular flutter *Am J Med* 15 134 136 1953
- Butterworth J S Chassin M R and McGrath R *Cardiac Auscultation Including Audio Visual Principles* (New York Grune & Stratton Inc 1955)
- Buttross D Jr The venous hum History pathogenesis incidence recognition and significance *Am Pract & Digest Treat* 6 342 345 1955

BIBLIOGRAPHY

- Harvey W P., and Levine E A The changing intensity of the first sound in auricular flutter an aid to the diagnosis by auscultation *Am Heart J* 35 974-939 1948
- Hecht, H H., and Myers G E Auricular heart sounds in auricular flutter *Am. Heart J* 29 610-627 1945
- Levine S A and Harvey W P *Clinical Auscultation of the Heart* (Philadelphia W B Saunders Company 1949)
- Luisada A A *Heart* (ed 2 Baltimore Williams & Wilkins Company 1954)
- Master A M and Friedman R A phonocardiographic study of the heart sounds in acute coronary occlusion, *Am. Heart J* 24 196-208 1942
- White P D *Heart Disease* (ed 4 New York The Macmillan Company 1951)

Index

A

- Acute rheumatic carditis *see* Rheumatic carditis
- Acute rheumatic fever 33 ff 57
70 126 ff 134 144
See also Rheumatic fever
- Acyanotic congenital heart disease
86 109
- Amplifying stethoscopes 16 f
- Anemia 61 f 102 106
- Aneurysms 44 102 106 116
dissecting 96 97
of the sinus of Valsalva 96
- Anteroseptal infarction 149
- Aorta coarctation of 140 f
- Aortic aneurysm 44
- Aortic area sounds heard at 51
- Aortic insufficiency 20 39 43 63
66 f 77 93 ff 97 98 f
107 121 147 150
rheumatic 97
severe 144
- Aortic regurgitation 98 f 142 144
- Aortic second sound 42 ff 52 ff
77 ff 97 117 121 f 144
150
- Aortic stenosis 39 44 46 48 61 f
65 f 76 f 80 ff 97 121 f
147
calcific 144
congenital 48 121
severe 46 144
subaortic 121
- Aortic valve
bicuspid 97
involvement 141 ff
sounds produced at 21 41 f 61
65 f
- Aortopulmonary septal defect 116
- Apical impulse 78
- Apical murmurs 20 73 97 ff
111 148 f
diastolic 97 ff
midsystolic 150
systolic 148 ff
- Arrhythmias 80 108 149
- Arterial pressure
and second heart sound 43 f
- Arteriosclerosis 44 80 ff 97
148 ff
auscultatory phenomena in 148 f
- Arteriovenous fistulae 97 106
- Asynchronism 37 f
- Atresia
pulmonary 116 123
tricuspid 125
- Atrial septal defect 46 55 86
118 ff
- Atrioventricular conduction 56 f
126 f
- Atrioventricular ring 129
- Atrioventricular valves
and first heart sound 29 31 ff
37 f
and murmurs 63
and third heart sound 48
- Auricular contraction 33 41 55 ff
72 87 104
- Auricular fibrillation 35 51 57 f
72 89 134
- Auricular hypertrophy 55
- Auricular sound 55 ff 140 173
125

Auscultation

- extracardiac 106 f
- graphic recording of
 - advantages 22
 - methods 22 f 28
- necessary conditions for 18 ff 21
- See also* Graphic recording of auscultation

Auscultatory areas 20 f

Austin Flint murmur 98 f

B

- Bacterial endocarditis 97
- Basal systolic murmur 80 ff
- Bell chest piece special cautions
 - 19 f 29 48 55
- Bicuspid aortic valve 97
- Binaural stethoscope *see* Stethoscope

Blood flow

- and murmurs 61 ff 64
- obstruction of 61 f
- turbulence of 61 f 99 106 f
- velocity of 61 f
- and viscosity 62

Blood pressure hyperreactors 44

Bowles chest piece 15 f

Bradycardia 33

Bundle branch block 38 45 f 57

See also Left bundle branch block
and Right bundle branch block

C

- Calcific aortic stenosis 80 f
- Calcium deposits 134
- Cardiac cycle
 - determining length of 26
- Cardiac decompensation 150
- Cardiac enlargement 69 91 99
 - 126 129 149
 - of left auricle 73
 - of left ventricle 96 101 102
 - 129 149
 - of right ventricle 74 135
- Cardiac failure 110
- Cardiac pathology 38 56
- Cardiac surgery 104 111 116
- Cardiopulmonary murmur 86
- Carditis 100
 - acute rheumatic 99 126 ff 142
 - rheumatic 98 ff 127
- Carotid pulsation 28 121
- Carotid sinus 28

Chest pieces of stethoscope

- application to chest wall 19 f
- bell type 14 f 19 72
- diaphragm type 14 ff 70 77
 - 74 80 85 90 96

Chest wall

- auscultatory areas 20 f
- and sound reflection 13
- thickness as factor in sound in
 - tensity 13 31

Children

- and congenital heart disease
 - 109 ff
- murmurs in 68 70 ff 85 f
 - 98 f 101
- variations in heart sounds 31 41
 - 44 48 105 109

Circulatory failure 43

Clicking sounds 39 49 54 f

See also Systolic clicks

Coarctation of the aorta 120 f

Collision murmurs 62

Commissurotomy *see* Mitral and
Tricuspid commissurotomy

Complete heart block 33 56 f

Conduction defects 38

Congenital aortic stenosis 48 80

Congenital heart defects 97 102

Congenital heart disease 17 43 8
86 100 103 109 ff

See also Aortic and subaortic st
enosis Atrial septal defec
Coarctation of the aorta Pi
tent ductus arteriosus Pulm
nary stenosis with intact ver
tricular septum Tetralogy c
of Fallot Ventricular septa
defects

acyanotic 109

Congestive heart failure 43 f

Constrictive pericarditis 60

Coronary artery disease 55 58 ff

Coronary heart disease and art
eriosclerosis 148 f

D

Diaphragm chest piece (Bowles
type) especially recommend
ed 14 f 70 72 74 80 85
90 96

Diastolic murmurs

- of aortic insufficiency 93 ff
 - 99 102 126 f 144 146
- 150

INDEX

- Diastolic murmurs (cont.)**
 area of transmission 96 f
 changes in heart sound 97
 pitch and quality 96
 point of maximum intensity 96
 position of patient 97
 relation of intensity to severity of lesion 97
 timing and duration 93 ff
 apical diastolic not associated with organic mitral stenosis 97 ff
Austin Flint murmur 98 f
 early 64
 late *see* Presystolic murmurs
Mitral stenosis 19 49 57 64 86 ff 129 142
 of mitral stenosis 87 ff 126
 changes in heart sounds 90 f
 differentiation 92 99 129
 effect of respiration 90
 intensity related to severity of lesion 91 f
 maximum intensity and area of transmission 88 f
 position of patient, 90
 timing and duration 87 ff
 and position of patient 19
 of pulmonary insufficiency (Graham Steell murmur) 102 f 111 135 150
 of tricuspid stenosis 92 f 111
Diastolic rumble 20
Differential stethoscope 16
Dilation of vessel 44
Ductus Arteriosus *see* Patent ductus arteriosus
Duroziez sign of 107
- E**
- Ear pieces** *see* Stethoscope
Ebstein's disease 55 125
Eisenmenger's complex 118
Electrocardiogram 48
Embolus pulmonary 57
Emphysema 31 41 43 45 72 f 76 f 81 91 10 148
Endocarditis acute 126
Epinephrine 37
Exercise changes due to 37 43 48 61 f 65 85 f 91 110
Extracardiac auscultation 106 f

F

Fever 37 85 91 107 1-6

for rheumatic fever *see* Rheumatic heart disease

Fibrillation

- auricular 35
 mitral stenosis and 35 ff 51
 phonocardiographic studies in 35 ff

Fibrosis of lungs 43

First heart sound

- abnormal changes in loudness 19 29 31 ff 49 53 74 90 101 119 1-6 129 134 1-42 150
 and atrioventricular valves 31 ff
 and auricular contraction 33 41 55 57
 cardiac factors in changes of loudness 31 ff
 components of 29 37 f
 description of 29 ff
 extracardiac factors in changes of loudness 31
 intensity cardiac factors 31 ff
 intensity extracardiac factors 31
 and masking 20 31 37 74 129 134
 splitting of 37 ff 89
 sick tick 29 ff
 timing of 28
 and triple rhythms 57 ff
 variations in pitch 11 29 ff

Fourth heart sound (auricular sound) 55

Friction effect on sound 13

G

- Gallop rhythms** 19 53 55 57 ff 1-6 150
 associated with failing myocardium 57 ff
 right sided 53 91
See also Presystolic triple rhythm and Protodiastolic triple rhythm
Graham Steell murmur 102 f 135 142
Graphic recording of auscultation
 advantages of 22
 methods of 22 ff 48
Great vessels changes in structure 44 125

H

Hartest Stere stethophone 16

- Heart block
 complete 33 56 f
 Heart failure 80 126
 left 102
 right 74 76
 Heart sounds 28 ff
 See also Masking Splitting
 diagraming *see* Graphic recording
 of auscultation
 first *see* First heart sound
 fourth *see* Fourth heart sound
 second *see* Second heart sound
 third *see* Third heart sound
 timing of 28 ff
 Hum venous 105 f
 Hypertension 38 f 43 f 55 58
 80 ff 97 102 107 148
 auscultatory phenomena in 150
 idiopathic pulmonary *see* Idio-
 pathic pulmonary
 pulmonary *see* Pulmonary hy-
 pertension
 systemic *see* Systemic hyperten-
 sion
 Hypertensive heart disease 150
 Hypotension 43

I

- Idiopathic pericarditis 104
 Idiopathic pulmonary hypertension
 43
 Increased venous return 55
 Infarction *see* Myocardial infarction
 Infundibular stenosis 43 46 118
 Insufficiency defined 63
 See specific entries as Aortic in-
 sufficiency *etc*
 Intensity sound
 distinguished from loudness 12
 and masking 12
 sensitivity to 12
 and transmission 13
 Isometric contraction 51
 Isometric contraction period 39

J

- Jugular pulse recordings 28

L

- Left bundle branch block 45 f
 Left heart failure 102
 Left ventricular enlargement 96
 101 102 129 149
 Loudness changes in 29 31

- distinguished from intensity 12
 Loudness numbers for murmurs
 26
 Lutenbacher's syndrome 100

M

- Maladie de Roger 118
 Masking of heart sounds
 associated with intensity of sound
 12
 defined 12
 and first heart sound 31 37 72
 74
 overcoming 16 21 72
 and second heart sound 47 ff 45
 71 96 102
 and sound quality 12 f
 Midsystolic murmur 19 49 57
 86 87 ff 129 142
 of mitral stenosis 19
 Mitral commissurotomy 51 f 97
 104 142 145 f
 effect on mitral valve 146
 Mitral insufficiency 20 36 44 58
 62 66 f 68 ff 71 ff 77
 80 f 91 98 101 f 135
 145 f
 and auricular fibrillation 35 f
 combined with mitral stenosis 129
 ff 145
 mild 127
 relative 149 ff
 severe 129
 Mitral stenosis 19 31 35 f 37 43
 49 51 53 56 61 f 0 ff
 87 ff 99 ff 129 135 147
 tight 36 129 ff 134 ff 145 f
 with early pulmonary hyper-
 tension 134 ff 142
 Mitral valve
 involvement 147 ff 142 149
 opening snap of 49 ff
 ring 149
 sounds produced at 21 36 38
 59 61
 stenotic 49
 tight 146
 Murmurs
 accidental 87
 "apical 20 97 ff
 Austin Flint in aortic regurgita-
 tion, 98
 cardiopulmonary 86

Murmurs (*cont*)

- collision 62
- continuous 64
- description of 63 ff
- diastolic 10 11 63 f 86 87 ff
- 100 102 135
- of pulmonary insufficiency 107 135 142
- functional 82
- general considerations 61 ff
- graphic recording of 26 f
- holosystolic 83
- innocent 62 63 81
- innocent systolic (accidental physiological functional) 82 ff
- intensity of
 - crescendo 64 87 96
 - decrescendo 64 96
 - grading scale 64
 - point of maximum intensity 64 ff
- loudness numbers for 26 64 146
- masking of 12 49
- middiastolic 19 49 57 64 86
- physiological 82
- pitch and quality of 11 f 64 f 67
- presystolic 38 56 f
- produced by turbulent blood flow 61 ff 65
- systolic 20 26 37 44 48 54 63 f 66 68 ff
- and thrills 67
- tuning of 16 64 f
- to and fro 144
- transmission of 20 ff 65 ff
- Myocardial infarction 37 58 104 149
- acute 149
- Myocarditis 102
- Myocardium 57 ff
- Myxedema 31 37 62 91

O

- Opening snap of mitral valve 134 145
- description of 49 ff
- distinguishing from other heart sounds 52 ff 55 90 99 102 134
- Opening snap of tricuspid valve 53 f
- Ostium primum 140

P

- I wave 33
- Paradoxical splitting 46 48 77
- Partial anomalous pulmonary venous drainage 120
- Patent ductus arteriosus 44 67 84 98 100 106 109 ff 118 145
- Pericardial fluid 31
- Pericardial friction rub 104 ff 126 f 149
- Pericarditis 55
 - constrictive *see* Constrictive pericarditis
 - idiopathic *see* Idiopathic pericarditis
 - rheumatic *see* rheumatic pericarditis
- Phonocardiography
 - advantages of 17
 - selective 17
 - spectral 17
- Pitch
 - determined by 11
 - and human audibility 11 19 f
 - in murmurs 64 f
- Poststenotic dilation 39
- PR intervals 33 35
- Presystolic murmur 38 56 f 73 87 ff 129 134
- of mitral stenosis 134 145
- Presystolic triple rhythm (presystolic gallop rhythm auricular gallop) 55 58 60
- Protodiastolic triple rhythm (protodiastolic gallop rapid filling gallop) 48 53 55 f 58 ff
- Pulmonary arterial pressure 44 129 134
- Pulmonary atresia 123
- Pulmonary early systolic sounds 39 111 118 120 123
- Pulmonary hypertension 39 43 ff 55 62 102 ff 110 f 118 140 135 145 f
- Pulmonary infundibular stenosis 118
- Pulmonary insufficiency 102 f 111
- Pulmonary stenosis 39 44 55 ff 141 ff
 - infundibular *see* Pulmonary infundibular stenosis
 - valvular *see* Pulmonary valvular stenosis

- Pulmonary Stenosis (*cont*)
 with an intact ventricular septum 121 ff
 Pulmonary valve
 sounds produced at, 21 41
 Pulmonary valvular stenosis 43 46
 118 123
 Pulmonic second sound 42 ff 52
 f 54 77 102 f 111 117
 ff 122 f 125 129 134
 142 150
 Pulmonic stenosis 44
See also Pulmonary stenosis
 Pulsus alternans 57 f

Q

- QRS complex 52 55
 QRS wave 13 52 55
 Quality sound 11 ff
 in murmurs 64 f 67

R

- Radial pulse 28
 Reduplicated heart sounds *see* Splitting of heart sounds
 Residual vibrations 29
 Respiration and auscultation 19
 41 48 52 ff
See also under various murmurs
 Retrograde conduction 35
 Rheumatic carditis 98 ff 126 ff
 Rheumatic fever 35 f 44 70 80
 99 f 126 ff 148
 acute 33 ff 57 70 126 ff 134
 144
 Rheumatic heart disease
 acute rheumatic carditis 126 ff
 and aortic valve involvement 142
 ff 151
 auscultatory phenomena in 126 ff
 inactive with marked mitral insufficiency 101 f
 and mitral valve involvement
 127 ff
 selection of patients for surgery
 145 ff
 Rheumatic myocarditis 35
See also Rheumatic fever
 Rheumatic pericarditis 104
 Rhythm
 as aid in auscultation 21
See also Gallop
 Right bundle branch block 38 45 f
 125

- Right heart failure 74 76
 Right sided gallop rhythms 53 91
 Right ventricular hypertrophy and
 dilation 135
 Rub *see* Pericardial friction rub

S

- Second heart sound
 and arterial pressure 43 f
 changes in loudness 40 47 ff
 77 81 85 f 90 96 f 102
 117 121 f 125 129 144
 components *see* Aortic second
 heart sound and Pulmonic
 second heart sound
 description of 41 ff
 distinguishing from opening snap
 of mitral valve 52 f
 and masking 43 f 48 71 96
 102 111 122
 splitting of 41 43 ff 50 71 74
 77 85 f 118 f 120 123
 125 129 134 f
 and triple rhythms 57 ff
 variations due to age 41 f 44 f
 Semilunar valves
 and first heart sound 29 37
 and opening snap of mitral valve
 51
 and second heart sound 41
 Shock 37 43 80
 Shunt operation 111 116
 Sinus bradycardia 33
 Sound
 duration 12
 effect of friction on 13
 and masking 12
 pistol shot 107
 properties of 11 f
 reflection of 13
 timing 12
 transmission of 13 31 67
 Splitting of heart sounds
 absence of 45
 of first heart sound 37 ff
 normal inspiratory splitting of
 second heart sound 47 44
 54 74 77
 paradoxical splitting 46 48 77
 of second heart sound 47 ff 71
 85 f 123
 sound distinguished from opening
 snap of mitral valve 52 f
 Sprague Bowles chest piece 16

Stenosis

See also specific conditions
defined 63

Stenotic mitral valve 49

Stereostethoscope *see* Differential
stethoscope

Stethoscope

amplifying 16 f

application of chest piece to chest
wall 19 f 48

auscultatory areas 20 f

description of 14 f

differential 16

Hartert Stereostethophone 16

locations on chest wall for appli-
cation 20 f

parts

chest pieces 14 f

ear pieces 14

rubber tubing 14

phonocardiographs *see* Phonocar-
diography

position of patient 19

pressure on bell 19 f 29

symballophone (Kerr) 16 48

use of 18 ff 28

Subaortic stenosis 121

Summation gallop 58

Symballophone (Kerr) 16 78

Syphilis cardiovascular 150 f

Syphilitic aortitis 97 99

Syphilitic changes 44 97

Systemic blood pressure changes in
42 ff 74

Systemic hypertension 39 43 45

Systolic clicks 54 f 57

Systolic ejection sounds 38 f 120

Systolic gallop rhythm 55

Systolic murmurs 37

See also systolic clicks 54

of aortic stenosis and aortic val-
vular deformity 76 ff 86
96 103 144 150

changes in heart sounds 77

differentiation 80

pitch and quality 77

point of maximum intensity
and area of transmission
75 ff

position of the patient 77

relation of intensity to severity
of lesion 77 ff

timing and duration 75

apical 73 80 149 148 f

associated with arteriosclerosis
and/or hypertension 80 ff

basal 80 ff

differentiation of 72 74 80 87
84 ff

example of graphic recording 26

innocent (accidental physiologi-
cal functional) 82 ff 118

126

area of transmission 84

changes in heart sounds 85

differentiation 85 f

effect of respiration 85

loudness 85

pitch and quality 85

point of maximum intensity
82 ff

position of patient 85

and masking 37 44 48 72

of mitral insufficiency 20 68 ff
120 126 134 144 150

changes in heart sounds 70 f

differentiation 72 ff

effect of respiration 70

pitch and quality 70

point of maximum intensity
and area of transmission
68 ff

position of the patient 70

relation of loudness to degree of
mitral insufficiency 71 f

timing and duration 68

of tricuspid insufficiency 74 ff
93 135 142 146 f 150

T

Tachycardia 48 35 38 57 62 85

See also Ventricular tachycardia

Terminal states 37

Tetralogy of Fallot 45 123 ff

Third heart sound

abnormally loud 71 91 101 129

difficulty in hearing 19 f 48 134

disturbance from opening snap
of mitral valve 53 f 101

and protodiastolic triple rhythms
58 ff

Thrill 67

Thyrototoxicosis 37 61 f 91 106 f

"To-and-fro" murmurs 144

Tourniquets 59

Tricuspid atresia 145

Tricuspid commissurotomy 146 f

- Tricuspid insufficiency 72 74 ff 93
118 125 135 142 146
Tricuspid stenosis 53 f 92 f 98
120 146 f
marked 54
relative 98 120
Tricuspid valve
opening snap of 53 f
sounds produced at, 21 48 59
Triple rhythms (gallop rhythms)
57 ff 125
Turbulence *see* Blood flow Mur-
murs

V

- Valve ring changes in structure 36
44 63 149
Valves
aortic *see* Aortic valve
atrioventricular *see* Atrioventricu-
lar valves
insufficient 63
mitral *see* Mitral valve
pathologic changes in 36 44 63
pulmonary *see* Pulmonary
valve
semilunar *see* Semilunar valves
stenosis 63 123
structure and first heart sound 31
uspid *see* Tricuspid valve

- Valvular incompetence 63
Valvular insufficiency 63
Valvular pulmonary stenosis 43
Valvular stenosis 63
aortic 39 44 46 66 75 121
147
pulmonary valve 39 43 46
118 123
Venous drainage partial anomalous
pulmonary 116 120
Venous hum 105 f 116
Ventricular contraction 31 ff 36 f
57
Ventricular distensibility 35
Ventricular ejection
and first heart sound 29
Ventricular enlargement left 102
Ventricular failure 57 ff 91 120
Ventricular musculature 29
Ventricular septal defects 86 98
100 111 116 ff 123
Ventricular tachycardia 35 57
Ventricular walls vibration of 48
Viscosity blood 61 f

W

- Wenckebach's phenomenon 126

X

- Xiphosternal crunch 38

